



โรงพยาบาลหนองก๊ก

เลขที่ 255 หมู่ 1 ถนนโชคชัย-เดชอุดม ตำบลทุ่งกระตาด อำเภอหนองก๊ก
จังหวัดบุรีรัมย์ 31210

HN : 000081716

Name : นายวิระ เกียนกฐา

Gender : ชาย

Age : 75 ปี

Operation Date : 28-06-2568 ()

โครงการคัดกรองมะเร็งลำไส้ (Colonoscopy Screening) Screening Report (Colonoscopy)

ENDOSCOPIST

นพ.กฤตยา อุ้วีเชีย

ASSISTANTS

N/A

ATTENDENT

PATIENT IN: -

OPERATION TIME : -

WITHDRAWAL TIME : -

INSERTION TIME : -

PLACE :

ENDOSCOPE USED :

BRIEF HISTORY : FIT positive

INDICATION : CRC screening
Fit Positive

ANESTHESIA : MAC

MEDICATION : N/A

PRE-DIAGNOSTIC : None Pre-Diagnosis

Boston Bowel Prep Score : B (SUCCESS)

BOWEL PREPARATION : None

TECHNIQUE : None

FINDINGS:

Anal canal:	Normal
Rectum:	Normal
Sigmoid Colon:	Diverticulum
Descending Colon:	Diverticulum
Splenic flexure:	Normal
Transverse Colon:	Normal
Hepatic flexure:	Normal
Ascending Colon:	Normal
Appendiceal Orifice:	Normal
Cecum:	Normal
Terminal ileum:	Normal

POST-DIAGNOSTIC

K573 Diverticulitis/Diverticulosis/Diverticulum
PROCEDURE

4523 Colonoscopy

COMPLICATION : No Immediate Complication

ESTIMATED BLOOD LOSS : N/A

BLOOD TRANSFUSION : N/A

PLAN : N/A



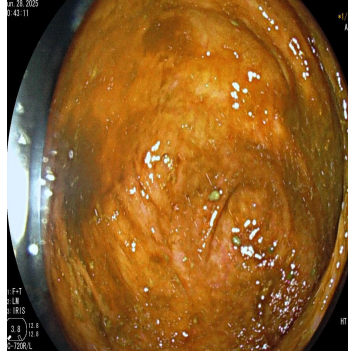

[1]Cecum



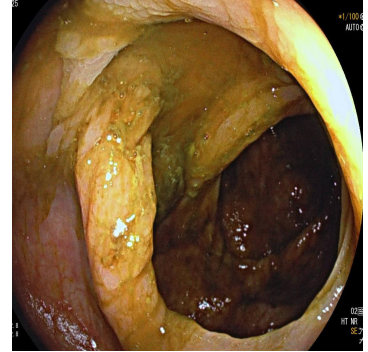

[2]Ascending Colon



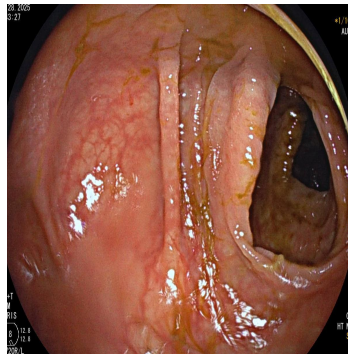

[3]Transverse Colon



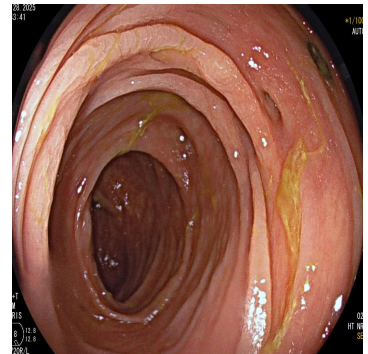

[4]Descending Colon



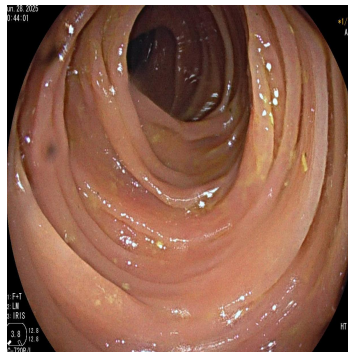

[5]Descending Colon



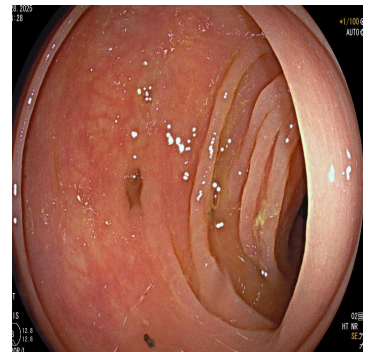

[6]Sigmoid Colon



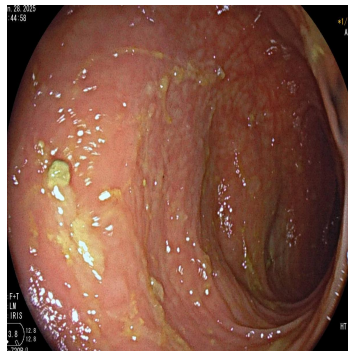

[7]



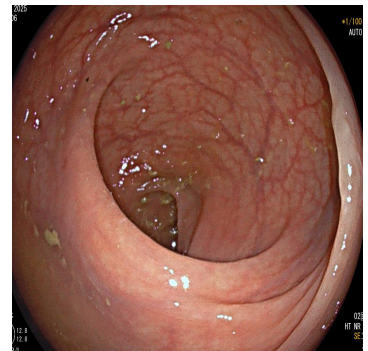

[8]Rectum

Signature

๗

นพ.กฤตยา อุ้วีเชีย

Reported by EndoCAPTURE