



โรงพยาบาลปราสาท

625-626 หมู่ 1 ตำบล/แขวง กิ่งแอน อำเภอ/เขต ปราสาท จังหวัด สุรินทร์
32140

HN : 0000053020

Name : นางบุญสม พวงสด

Gender : หญิง

Age : 60 ปี

Operation Date : 18-05-2568 (08:48:23)

โครงการคัดกรองมะเร็งลำไส้ (Colonoscopy Screening)
Screening Report (Colonoscopy)

ENDOSCOPIST

นพ.ปิยะนัฐ ศุภลักษณ์

ASSISTANTS

N/A

ATTENDENT

PATIENT IN: 08:45:04

OPERATION TIME : 08:48:23 - 09:03:29 (15
Minutes)

WITHDRAWAL TIME : 08:58:04 - 09:03:29 (5
Minutes)

INSERTION TIME : 08:48:23 - 08:58:04 (9 Minutes
)

PLACE :

ENDOSCOPE USED : medica SN 00000 [medica]

BRIEF HISTORY : fit test +

INDICATION : CRC screening

ANESTHESIA : IV sedation
TIVA

MEDICATION : N/A

PRE-DIAGNOSTIC :

BOWEL PREPARATION : Excellent swiff 90

TECHNIQUE : None

FINDINGS:

Anal canal: small internal
hemorrhoid

Rectum: Normal

Sigmoid Colon: Normal

Descending Colon: Normal

Splenic flexure: Normal

Transverse Colon: Normal

Hepatic flexure: Normal

Ascending Colon: Normal

Appendiceal Orifice: Normal

Cecum: Normal

Terminal ileum: Normal

POST-DIAGNOSTIC

I842 Internal hemorrhoids without
complication

PROCEDURE

4523 Colonoscopy

COMPLICATION : None Complication

ESTIMATED BLOOD LOSS : N/A

BLOOD TRANSFUSION : N/A

PLAN : N/A



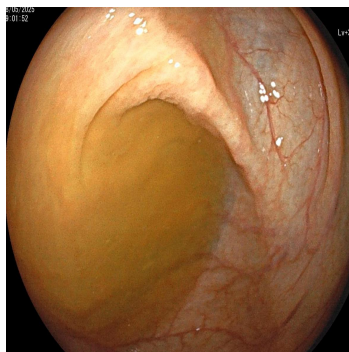

[1]Cecum



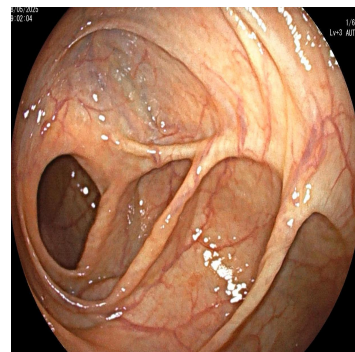

[2]Ascending Colon



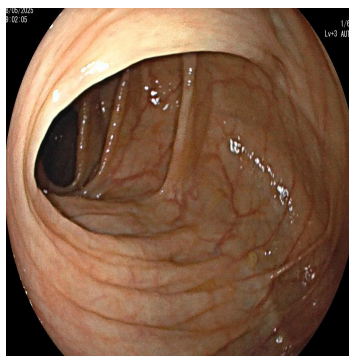

[3]Transverse Colon



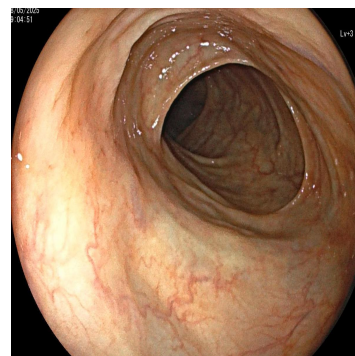

[4]Transverse Colon



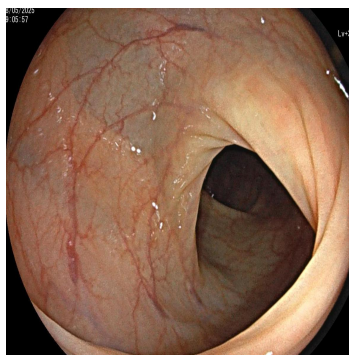

[5]Splenic flexure



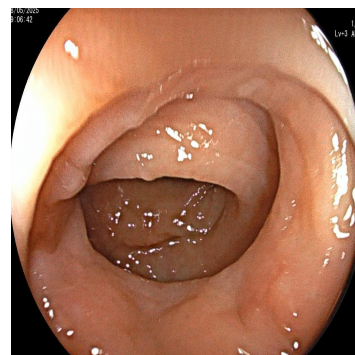

[6]Sigmoid Colon



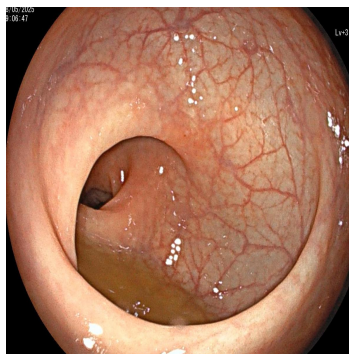

[7]Rectum



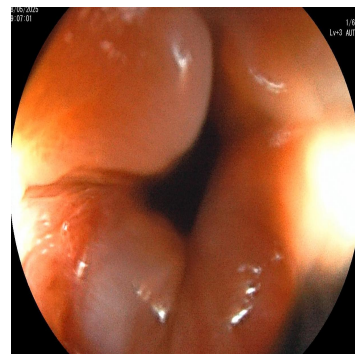

[8]Anal canal

Signature

นพ.ปิยะนัฐ ศุภลักษณ์

Reported by EndoCAPTURE