



โรงพยาบาลปราสาท

625-626 หมู่ 1 ตำบล/แขวง กังเอน อำเภอ/เขต ปราสาท จังหวัด สุรินทร์
32140

HN : 000066723

Name : นางสมบัติ โพธิ์ชัยรัตน์

Gender : หญิง

Age : 66 ปี

Operation Date : 18-05-2568 ()

โครงการคัดกรองมะเร็งลำไส้ (Colonoscopy Screening)
Screening Report (Colonoscopy)

ENDOSCOPIST

พ.อานันท์ สวงนตระกูล

ASSISTANTS

N/A

ATTENDENT

PATIENT IN: -

OPERATION TIME: -

WITHDRAWAL TIME: -

INSERTION TIME: -

PLACE:

ENDOSCOPE USED:

BRIEF HISTORY: FIT+

INDICATION: CRC screening

ANESTHESIA: IV sedation

MEDICATION: N/A

PRE-DIAGNOSTIC:

BOWEL PREPARATION: Fair SWIFF

TECHNIQUE: None

FINDINGS:

Anal canal:

Normal

Rectum:

Normal

Sigmoid Colon:

Normal

Descending Colon:

Normal

Splenic flexure:

Normal

Transverse Colon:

2x sessile polyps size
0.3, 0.5 cm at 55 cm from
AV

Hepatic flexure:

2x sessile polyps size 0.2,
0.5 cm at 70 cm from AV

Ascending Colon:

2x sessile polyps size 0.2,
0.3 cm at 110 cm from AV

Appendiceal Orifice: Normal

Cecum:

Normal

Terminal ileum:

N/A

POST-DIAGNOSTIC

K635 Colonic polyp

PROCEDURE

4836 EMR

SPECIMEN: 3 3 Bottle

COMPLICATION: No Immediate Complication

ESTIMATED BLOOD LOSS: N/A

BLOOD TRANSFUSION: N/A

PLAN: N/A



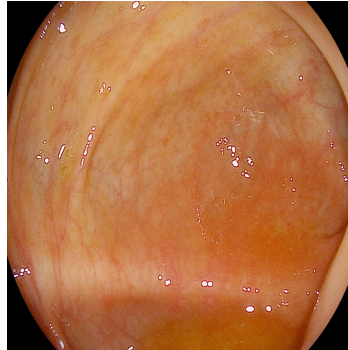

[1]Cecum



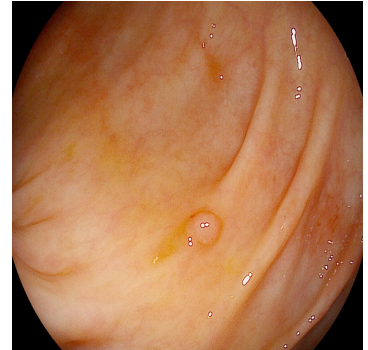

[2]Ascending Colon



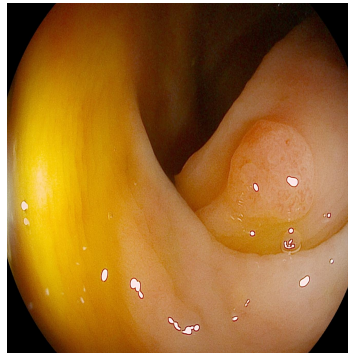

[3]Hepatic flexure



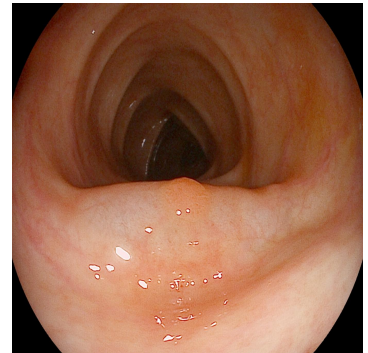

[4]Transverse Colon



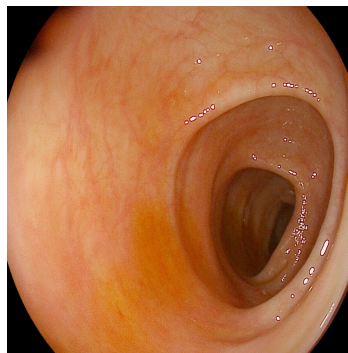

[5]Descending Colon



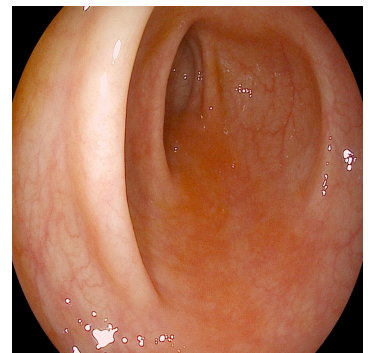

[6]Sigmoid Colon



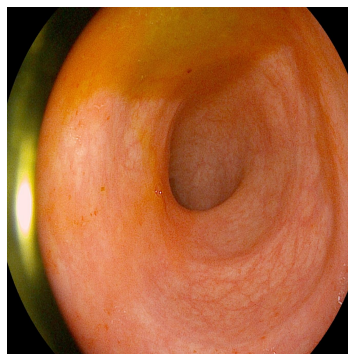

[7]Rectum



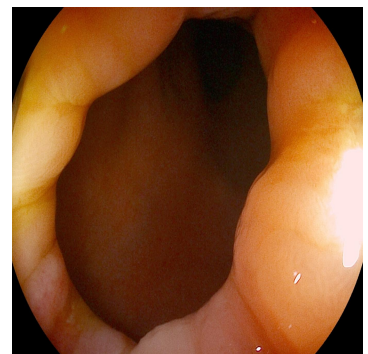

[8]Anal canal

Signature

พ.อานันท์ สวงนตระกูล

Reported by EndoCAPTURE