



โรงพยาบาลปราสาท

625-626 หมู่ 1 ตำบล/แขวง กังเอน อำเภอ/เขต ปราสาท จังหวัด สุรินทร์
32140

HN : 000068415

Name : นายประสงค์ นุภาศรัมย์

Gender : ชาย

Age : 64 ปี

Operation Date : 17-05-2568 (08:51:33)

โครงการคัดกรองมะเร็งลำไส้ (Colonoscopy Screening)

Screening Report (Colonoscopy)

ENDOSCOPIST

นพ.ปิยะนัฐ ศุภลักษณ์

ASSISTANTS

N/A

ATTENDENT

นพ.ปิยะนัฐ ศุภลักษณ์

PATIENT IN: 08:51:33

OPERATION TIME : 08:51:33 - 09:03:04 (11 Minutes)

WITHDRAWAL TIME : 08:56:25 - 09:03:04 (6 Minutes)

INSERTION TIME : 08:51:33 - 08:56:25 (4 Minutes)

PLACE :

ENDOSCOPE USED : medica SN 00000 [medica]

BRIEF HISTORY : FIT test +

INDICATION : CRC screening
Fit Positive

ANESTHESIA : IV sedation

MEDICATION : N/A

PRE-DIAGNOSTIC : CRC screening

BOWEL PREPARATION : Good

TECHNIQUE : None

FINDINGS:

Anal canal:	Normal
Rectum:	Normal
Sigmoid Colon:	Normal
Descending Colon:	small sessile polyp JNET 1 at 45 cm from AV
Splenic flexure:	Normal
Transverse Colon:	Normal
Hepatic flexure:	Normal
Ascending Colon:	few out pouching lesion size 3 mm
Appendiceal Orifice:	Normal
Cecum:	Normal
Terminal ileum:	Normal

POST-DIAGNOSTIC

K635 Colonic polyp

K573 Diverticulitis/Diverticulosis/Diverticulum

PROCEDURE

4542 Polypectomy

SPECIMEN : polyp 1 Bottle

COMPLICATION : None Complication

ESTIMATED BLOOD LOSS : N/A

BLOOD TRANSFUSION : N/A

PLAN : N/A



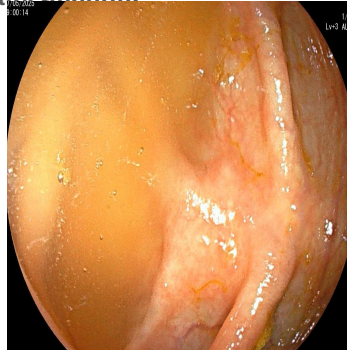

[1]Cecum



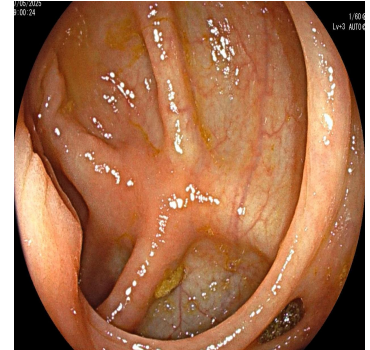

[2]Ascending Colon



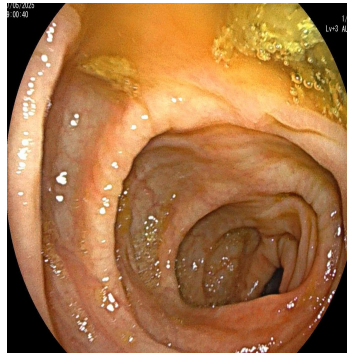

[3]Ascending Colon



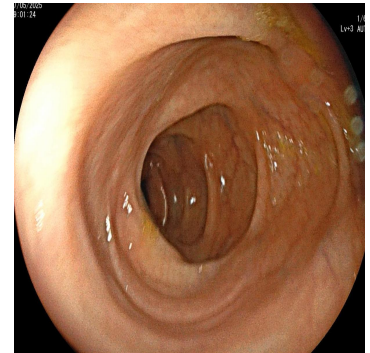

[4]Transverse Colon



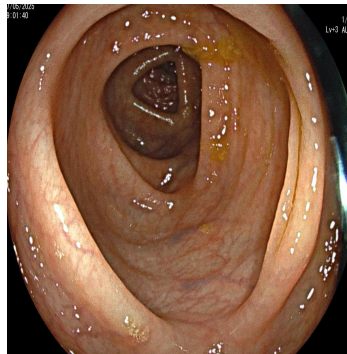

[5]Transverse Colon



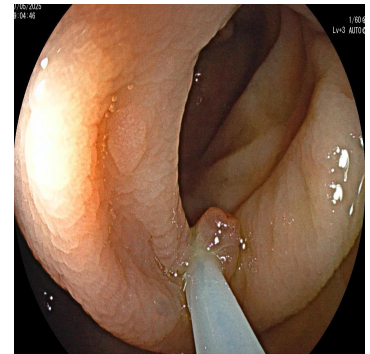

[6]45 cm from AV



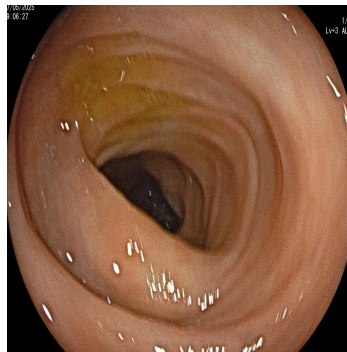

[7]Sigmoid Colon



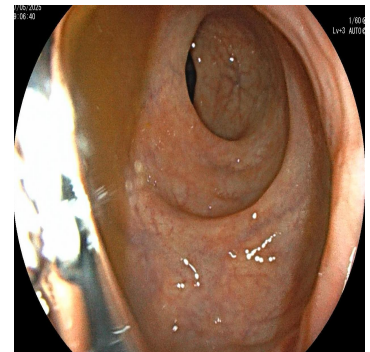

[8]Rectum

Signature _____ นพ.ปิยะนัฐ ศุภลักษณ์

Reported by EndoCAPTURE