



โรงพยาบาลปราสาท

625-626 หมู่ 1 ตำบล/แขวง กังแอน อำเภอ/เขต ปราสาท จังหวัด สุรินทร์
32140

HN : 000071356

Name : นางประภาพรรณ คงบุญ

Gender : หญิง

Age : 63 ปี

Operation Date : 17-05-2568 (09:35:21)

โครงการคัดกรองมะเร็งลำไส้ (Colonoscopy Screening)
Screening Report (Colonoscopy)

ENDOSCOPIST

นพ.ปิยะนัฐ สุภลักขณ์

ASSISTANTS

N/A

ATTENDENT

PATIENT IN: 09:35:21

OPERATION TIME : 09:35:21 - 09:58:30 (23
Minutes)

WITHDRAWAL TIME : 09:54:31 - 09:58:30 (3
Minutes)

INSERTION TIME : 09:35:21 - 09:54:31 (19
Minutes)

PLACE :

ENDOSCOPE USED : medica SN 00000 [medica]

BRIEF HISTORY : FIT +

INDICATION : CRC screening

ANESTHESIA : TIVA

MEDICATION : N/A

PRE-DIAGNOSTIC :

BOWEL PREPARATION : Good

TECHNIQUE : None

FINDINGS:

Anal canal: internal hemorrhoid

Rectum: Normal

Sigmoid Colon: Normal

Descending Colon: Normal

Splenic flexure: Normal

Transverse Colon: Normal

Hepatic flexure: Normal

Ascending Colon: Normal

Appendiceal Orifice: Normal

Cecum: Normal

Terminal ileum: Normal

POST-DIAGNOSTIC

I842 Internal hemorrhoids without
complication

PROCEDURE

4523 Colonoscopy

COMPLICATION : None Complication

ESTIMATED BLOOD LOSS : N/A

BLOOD TRANSFUSION : N/A

PLAN : N/A



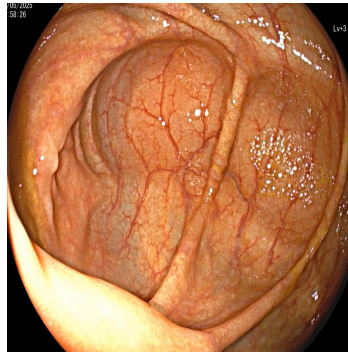

[1]Cecum



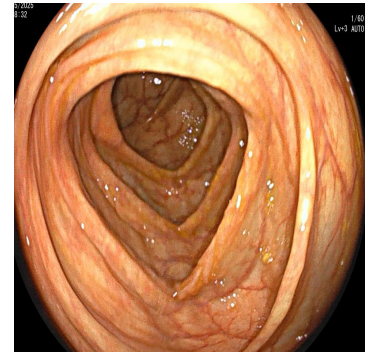

[2]Ascending Colon



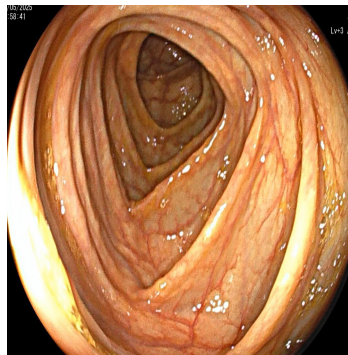

[3]Transverse Colon



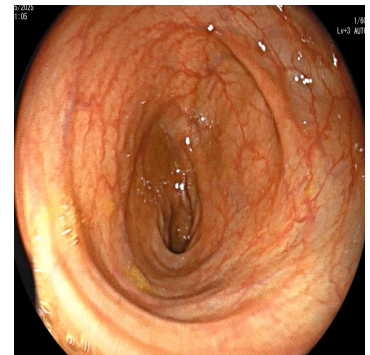

[4]Descending Colon



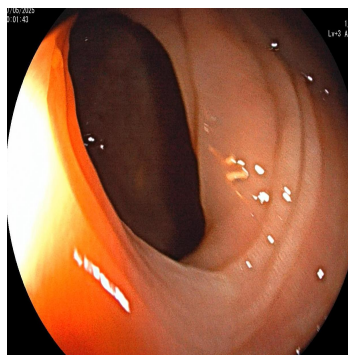

[5]Sigmoid Colon



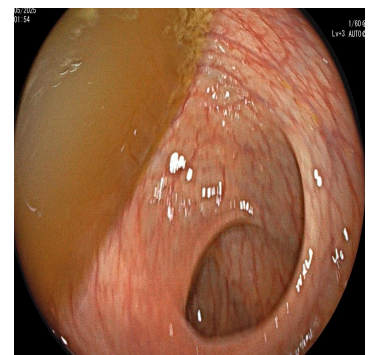

[6]Rectum



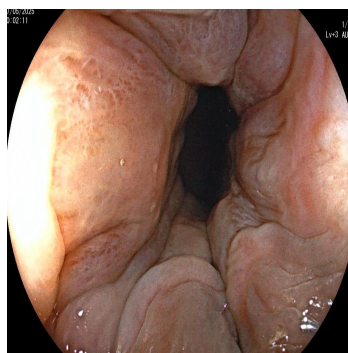

[7]Anal canal

Signature _____ นพ.ปิยะนัฐ สุภลักขณ์

Reported by EndoCAPTURE