



โรงพยาบาลปราสาท

625-626 หมู่ 1 ตำบล/แขวง กิ่งแอน อำเภอ/เขต ปราสาท จังหวัด สุรินทร์
32140

HN : 000097012

Name : นางเหง เพ็งสว่าง

Gender : หญิง

Age : 74 ปี

Operation Date : 18-05-2568 (10:24:52)

โครงการคัดกรองมะเร็งลำไส้ (Colonoscopy Screening)

Screening Report (Colonoscopy)

ENDOSCOPIST

นพ.ปิยะนัฐ ศุภลักษณ์

ASSISTANTS

N/A

ATTENDENT

นพ.ปิยะนัฐ ศุภลักษณ์

PATIENT IN: 10:20:52

OPERATION TIME : 10:24:52 - 10:42:08 (17
Minutes)

WITHDRAWAL TIME : 10:34:13 - 10:42:08 (7
Minutes)

INSERTION TIME : 10:24:52 - 10:34:13 (9 Minutes
)

PLACE :

ENDOSCOPE USED : medica SN 00000 [medica]

BRIEF HISTORY : fit test +

INDICATION : CRC screening

ANESTHESIA : TIVA

MEDICATION : N/A

PRE-DIAGNOSTIC :

BOWEL PREPARATION : Excellent swiff 90

TECHNIQUE : None

FINDINGS:

Anal canal:

Normal

Rectum:

Normal

Sigmoid Colon:

small sessile polyp size 3
mm, JNET1

Descending Colon:

Normal

Splenic flexure:

Normal

Transverse Colon:

Normal

Hepatic flexure:

Normal

Ascending Colon:

Normal

Appendiceal Orifice:

Normal

Cecum:

Normal

Terminal ileum:

Normal

POST-DIAGNOSTIC

K635 Colonic polyp

PROCEDURE

4523 Colonoscopy

COMPLICATION : None Complication

ESTIMATED BLOOD LOSS : N/A

BLOOD TRANSFUSION : N/A

PLAN : N/A



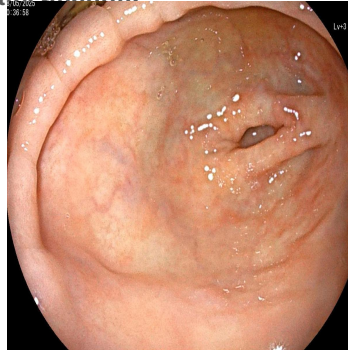

[1]Cecum



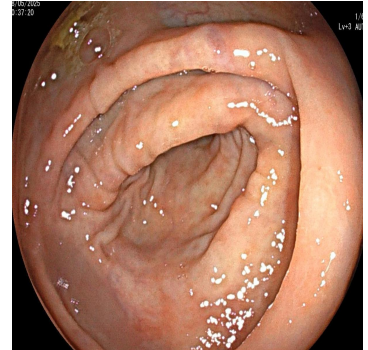

[2]Ascending Colon



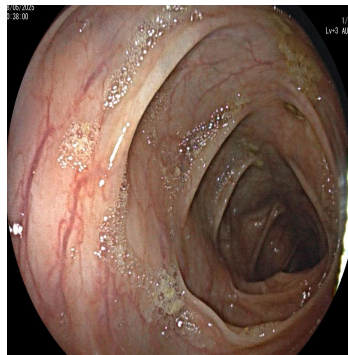

[3]Transverse Colon



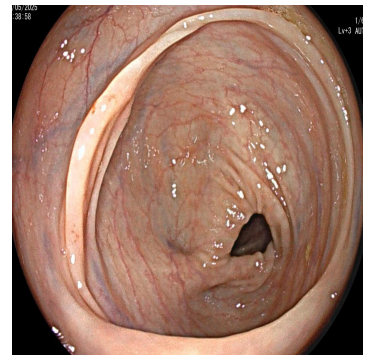

[4]Transverse Colon



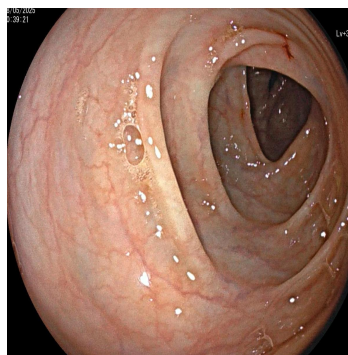

[5]Descending Colon



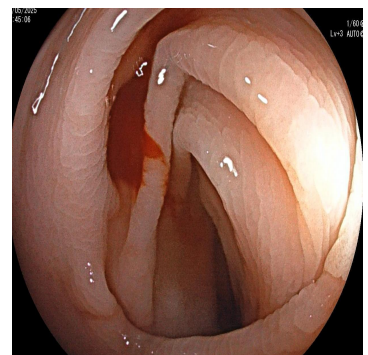

[6]Sigmoid Colon
25 cm from AV post polypectomy



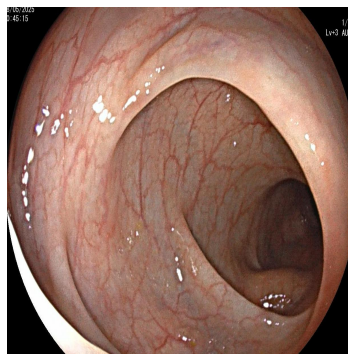

[7]Rectum



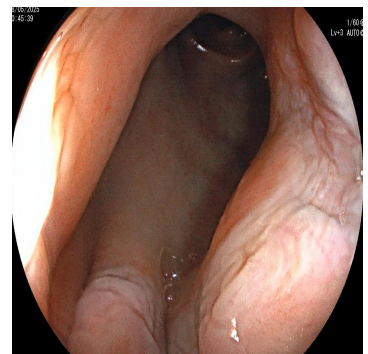

[8]Anal canal

Signature

นพ.ปิยะนัฐ ศุภลักษณ์

Reported by EndoCAPTURE