



โรงพยาบาลปราสาท

625-626 หมู่ 1 ตำบล/แขวง กังเอน อำเภอ/เขต ปราสาท จังหวัด สุรินทร์
32140

HN : 000107815

Name : นางก้น เห็นครบ

Gender : หญิง

Age : 63 ปี

Operation Date : 17-05-2568 (13:13:25)

โครงการคัดกรองมะเร็งลำไส้ (Colonoscopy Screening)

Screening Report (Colonoscopy)

ENDOSCOPIST

นพ.ปิยะนัฐ ศุภลักษณ์

ASSISTANTS

N/A

ATTENDENT

PATIENT IN: 13:10:10

OPERATION TIME : 13:13:25 - 13:37:58 (24
Minutes)

WITHDRAWAL TIME : 13:20:46 - 13:37:58 (17
Minutes)

INSERTION TIME : 13:13:25 - 13:20:46 (7 Minutes
)

PLACE :

ENDOSCOPE USED : medica SN 00000 [medica]

BRIEF HISTORY : fit +

INDICATION : CRC screening

ANESTHESIA : TIVA

MEDICATION : N/A

PRE-DIAGNOSTIC :

BOWEL PREPARATION : Good swift

TECHNIQUE : None

FINDINGS:

Anal canal:

Normal

Rectum:

2 small sessile polyp at 15
cm JNET 1

Sigmoid Colon:

Normal

Descending Colon:

small sessile polyp at 35
cm JNET 1

Splenic flexure:

Normal

Transverse Colon:

Normal

Hepatic flexure:

Normal

Ascending Colon:

Normal

Appendiceal Orifice:

Normal

Cecum:

Normal

Terminal ileum:

Normal

POST-DIAGNOSTIC

K635 Colonic polyp

PROCEDURE

4523 Colonoscopy

4542 Polypectomy

4836 EMR

Hemoclip 3 pcs.

COMPLICATION : None Complication

ESTIMATED BLOOD LOSS : N/A

BLOOD TRANSFUSION : N/A

PLAN : N/A



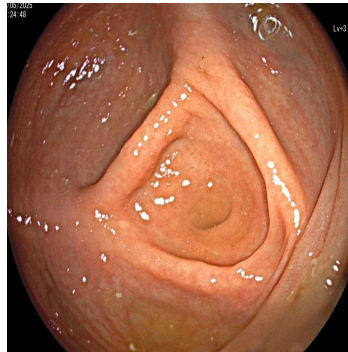

[1]Cecum



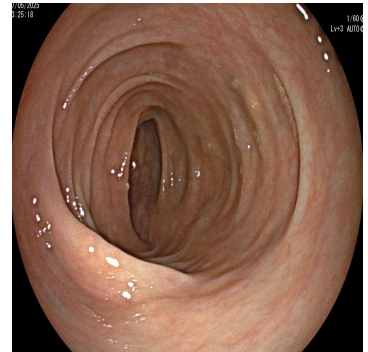

[2]Ascending Colon



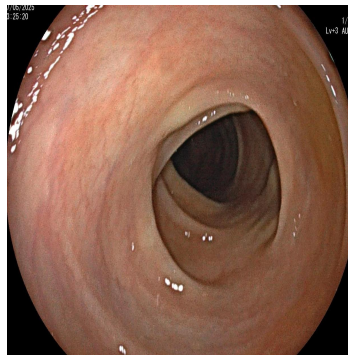

[3]Transverse Colon



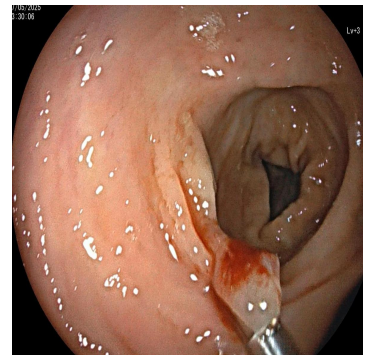

[4]Descending Colon



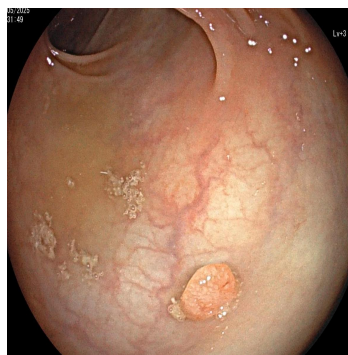

[5]Rectum



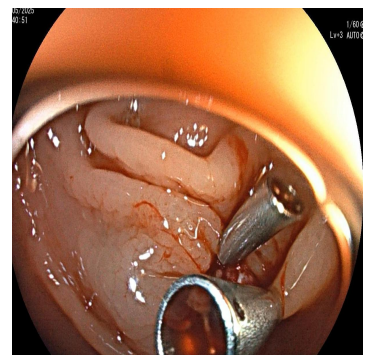

[6]Rectum
post polypectomy c hemoclip



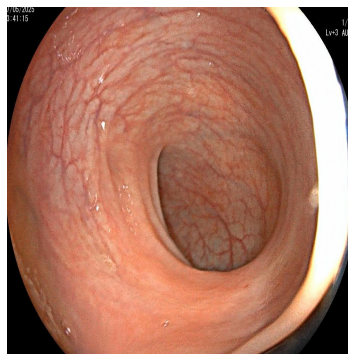

[7]Rectum



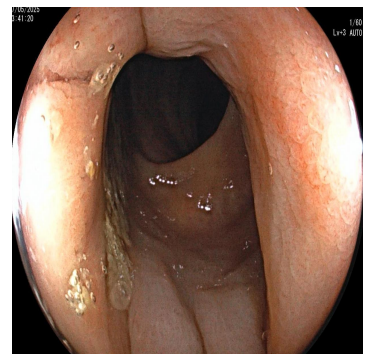

[8]Anal canal

Signature

นพ.ปิยะนัฐ ศุภลักษณ์

Reported by EndoCAPTURE