



โรงพยาบาลปราสาท

625-626 หมู่ 1 ตำบล/แขวง กังเอน อำเภอ/เขต ปราสาท จังหวัด สุรินทร์
32140

HN : 000113247

Name : นายบุญเลิศ ขวดพรมราช

Gender : ชาย

Age : 54 ปี

Operation Date : 18-05-2568 (09:24:50)

โครงการคัดกรองมะเร็งลำไส้ (Colonoscopy Screening)

Screening Report (Colonoscopy)

ENDOSCOPIST

นพ.นภาพงษ์ ประดับสุข

ASSISTANTS

N/A

ATTENDENT

PATIENT IN: 09:20:45

OPERATION TIME : 09:24:50 - 10:21:19 (56
Minutes)

WITHDRAWAL TIME : 09:31:59 - 10:21:19 (49
Minutes)

INSERTION TIME : 09:24:50 - 09:31:59 (7 Minutes
)

PLACE :

ENDOSCOPE USED : medica SN 00000 [medica]

BRIEF HISTORY : FIT test +ve

INDICATION : Fit Positive

ANESTHESIA : N/A

MEDICATION : N/A

PRE-DIAGNOSTIC :

BOWEL PREPARATION : None

TECHNIQUE : None

FINDINGS:

Anal canal:

Normal

Rectum:

polyp 1 cm x 2 piece

Sigmoid Colon:

polyp 1 cm from AV

Descending Colon:

Normal

Splenic flexure:

Normal

Transverse Colon:

polyp 1 cm. from AV x2
piece

Hepatic flexure:

Normal

Ascending Colon:

polyp 0.3 cm. from AV

Appendiceal Orifice:

Normal

Cecum:

Normal

Terminal ileum:

Normal

POST-DIAGNOSTIC

K635 Colonic polyp

PROCEDURE

4523 Colonoscopy

4542 Polypectomy

Hemoclip 7 pcs.

COMPLICATION : None Complication

ESTIMATED BLOOD LOSS : N/A

BLOOD TRANSFUSION : N/A

PLAN : N/A



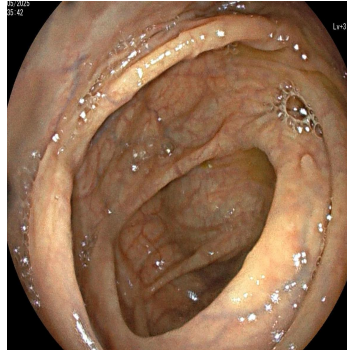

[1]



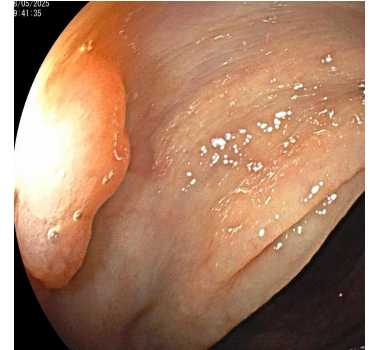

[2]



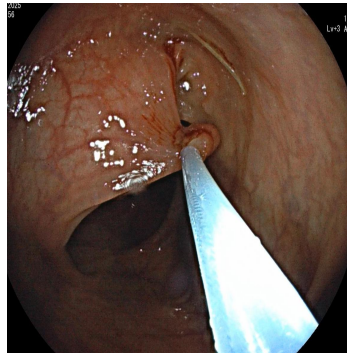

[3]



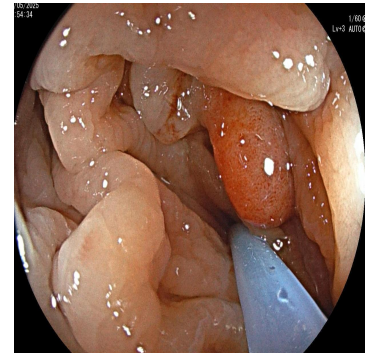

[4]



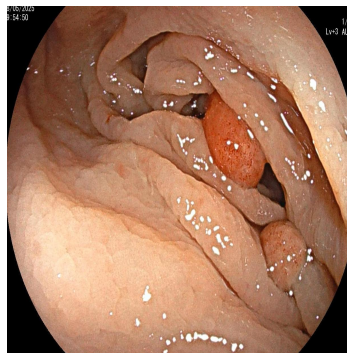

[5]



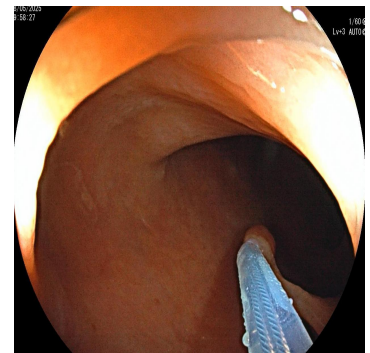

[6]



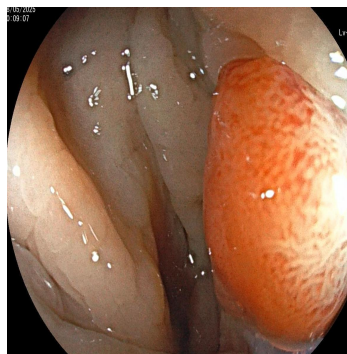

[7]



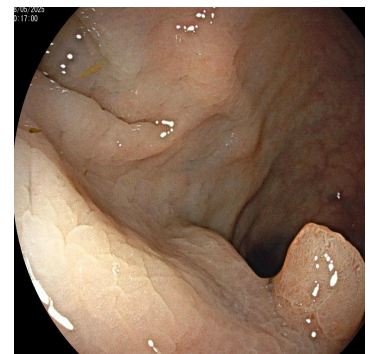

[8]

Signature

นพ.นภาพงษ์ ประดับสุข

Reported by EndoCAPTURE