



โรงพยาบาลปราสาท

625-626 หมู่ 1 ตำบล/แขวง กังเอน อำเภอ/เขต ปราสาท จังหวัด สุรินทร์
32140

HN : 000201454

Name : นายวิชาญ ชันทับไทย

Gender : ชาย

Age : 54 ปี

Operation Date : 17-05-2568 ()

โครงการคัดกรองมะเร็งลำไส้ (Colonoscopy Screening)
Screening Report (Colonoscopy)

ENDOSCOPIST

พ.อานันท์ สวงนตระกูล

ASSISTANTS

N/A

ATTENDENT

PATIENT IN: -

OPERATION TIME: -

WITHDRAWAL TIME: -

INSERTION TIME: -

PLACE:

ENDOSCOPE USED:

BRIEF HISTORY: FIT+

INDICATION: CRC screening

ANESTHESIA: IV sedation

MEDICATION: N/A

PRE-DIAGNOSTIC:

BOWEL PREPARATION: Poor SWIFF

TECHNIQUE: CO2 Sufflation

FINDINGS:

Anal canal:

Normal

Rectum:

Normal

Sigmoid Colon:

Normal

Descending Colon:

Normal

Splenic flexure:

Normal

Transverse Colon:

Normal

Hepatic flexure:

1x pedunculated polyp
size 0.5 cm at 70 cm from
AV

Ascending Colon:

Normal

Appendiceal Orifice:

Normal

Cecum:

Normal

Terminal ileum:

N/A

POST-DIAGNOSTIC

K635 Colonic polyp

PROCEDURE

4542 Polypectomy

SPECIMEN: polyp at 70 cm from AV 1 Bottle

COMPLICATION: None Complication

ESTIMATED BLOOD LOSS: N/A

BLOOD TRANSFUSION: N/A

PLAN: N/A



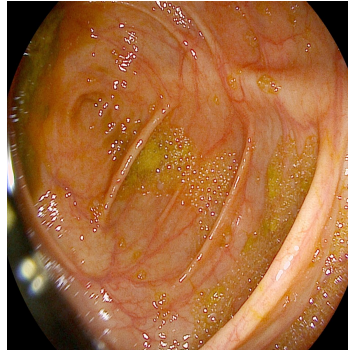

[1]Cecum



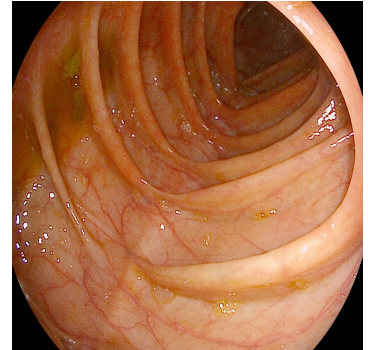

[2]Ascending Colon



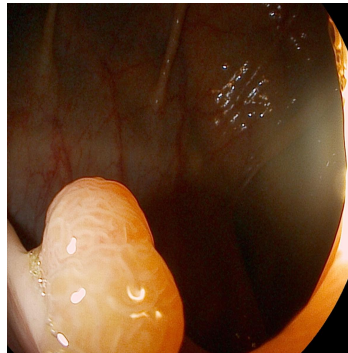

[3]Hepatic flexure



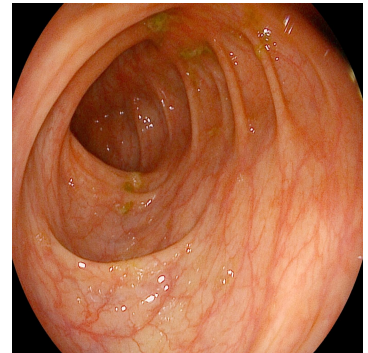

[4]Transverse Colon



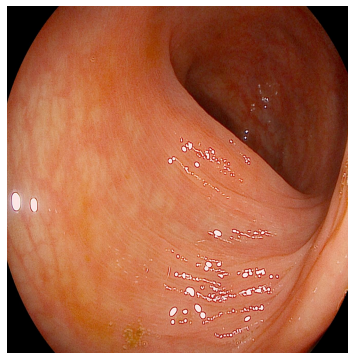

[5]Descending Colon



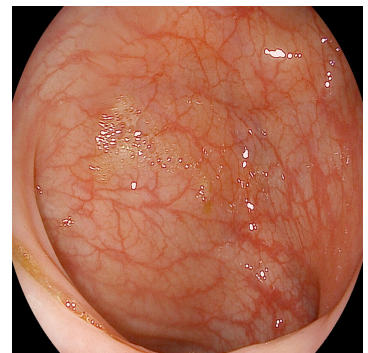

[6]Sigmoid Colon



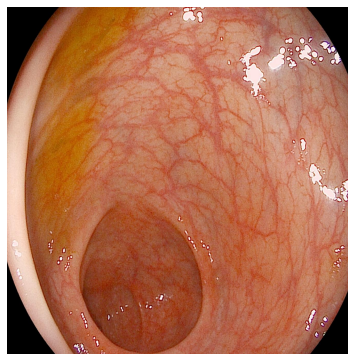

[7]Rectum



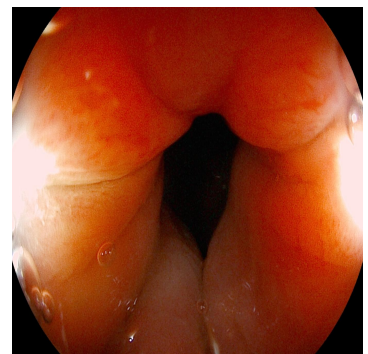

[8]Anal canal

Signature _____ พ.อานันท์ สวงนตระกูล

Reported by EndoCAPTURE