



โรงพยาบาลศิริราช

42 ตำบล ระแงง อำเภอ ศีขรภูมิ สุรินทร์
32110 044 561 341

HN :10922_000002799

Name : นายบัน ไสนวน
Age : 01-01-2025 (0 ปี)

Operation Date : 31-01-2568 13:40:36
Treatment Coverage :

AN :

Gender: Male

Location :

Equipment : medica

หน่วยส่องกล้องทางเดินอาหาร

(Digestive Endoscopy Department)

Digestive Endoscopy Report (Colonoscopy)

ENDOSCOPIST

ASSISTANTS

ATTENDENT

พญ.พิชชา เหลืองเจริญทิพย์ N/A

PATIENT IN: 13:37:25

OPERATION TIME : 13:40:36 - 13:59:18 (18 Minutes)

WITHDRAWAL TIME : 13:55:19 - 13:59:18 (3 Minutes)

INSERTION TIME : 13:40:36 - 13:55:19 (14 Minutes)

PLACE :

ENDOSCOPE USED : medica SN 00000 [medica]

BRIEF HISTORY : CRC screening

INDICATION : CRC screening

ANESTHESIA : IV sedation

MEDICATION : N/A

PRE-DIAGNOSTIC :

BOWEL PREPARATION : Fair

TECHNIQUE : None

FINDINGS:

Anal canal:

Normal

Rectum:

Normal

Sigmoid Colon:

Normal

Descending Colon:

Normal

Splenic flexure:

Normal

Transverse Colon:

Normal

Hepatic flexure:

Normal

Ascending Colon:

Normal

Appendiceal Orifice:

Normal

Cecum:

Normal

Terminal ileum:

-

POST-DIAGNOSTIC

Normal Colonoscopy

PROCEDURE

COMPLICATION : None Complication

ESTIMATED BLOOD LOSS : N/A

BLOOD TRANSFUSION : N/A

PLAN : N/A



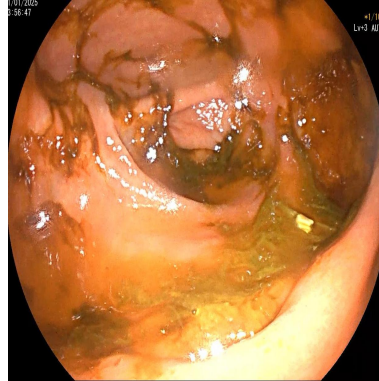

[1]Cecum



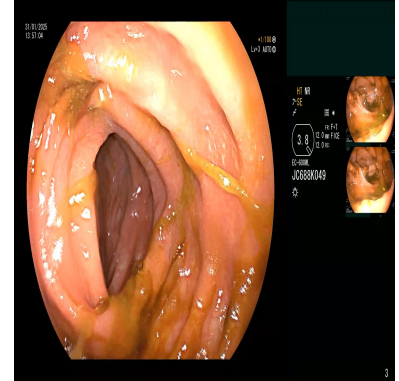

[2]Ascending Colon



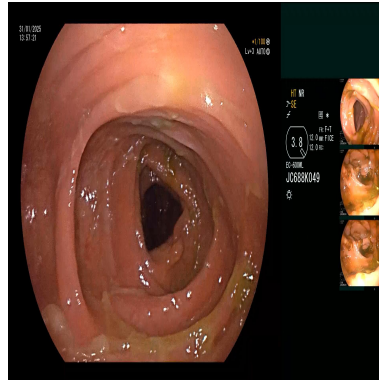

[3]Transverse Colon



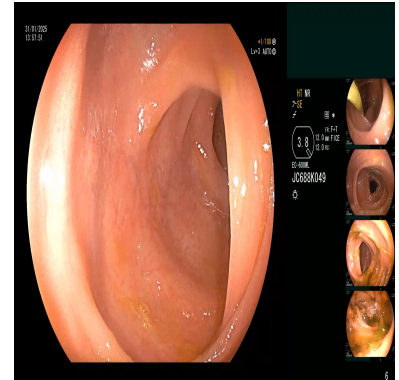

[4]Transverse Colon



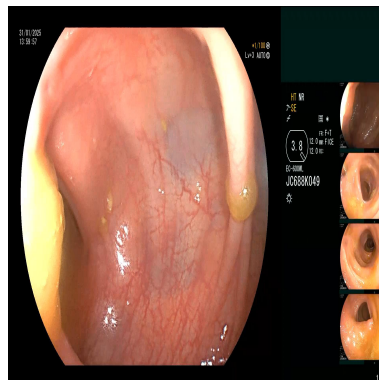

[5]Splenic flexure



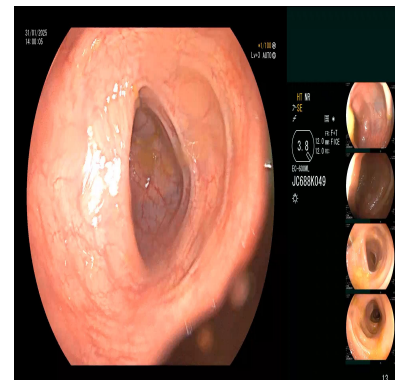

[6]Descending Colon



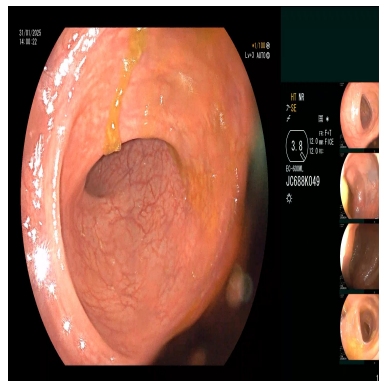

[7]Sigmoid Colon



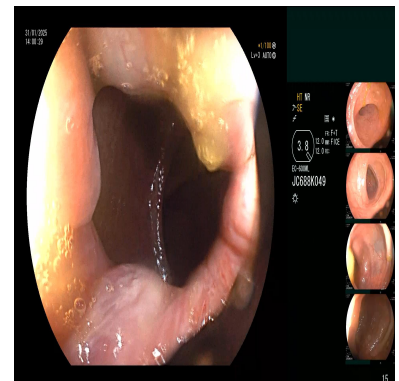

[8]Anal canal

Signature _____ พญ.พิชชา เหลืองเจริญทิพย์

Reported by EndoINDEX