



โรงพยาบาลศิริราช

42 ตำบล ระแงง อำเภอ ศีขรภูมิ สุรินทร์
32110 044 561 341

HN :10922_000006276

Name : นางเพ็ญศรี ระย้าทอง

Age : 01-01-1966 (59 ปี)

Operation Date : 01-02-2568 14:09:05

Treatment Coverage :

AN :

Gender: Female

Location :

Equipment : medica

หน่วยส่องกล้องทางเดินอาหาร

(Digestive Endoscopy Department)

Digestive Endoscopy Report (Colonoscopy)

ENDOSCOPIST

พญ.ปิยะธิดา วงศ์นรา

ASSISTANTS

N/A

ATTENDENT

PATIENT IN: 14:06:17

OPERATION TIME : 14:09:05 - 14:22:45 (13 Minutes)

WITHDRAWAL TIME : 14:20:35 - 14:22:45 (2 Minutes)

INSERTION TIME : 14:09:05 - 14:20:35 (11 Minutes)

PLACE :

ENDOSCOPE USED : medica SN 00000 [medica]

BRIEF HISTORY : Internal hemorrhoid gr.1

INDICATION : Fit Positive

ANESTHESIA : N/A

MEDICATION : N/A

PRE-DIAGNOSTIC : Internal hemorrhoid gr.1

BOWEL PREPARATION : Fair

TECHNIQUE : None

FINDINGS:

Anal canal:	Internal hemorrhoid gr.1
Rectum:	Normal
Sigmoid Colon:	Normal
Descending Colon:	Normal
Splenic flexure:	Normal
Transverse Colon:	Normal
Hepatic flexure:	Normal
Ascending Colon:	Normal
Appendiceal Orifice:	Normal
Cecum:	Normal
Terminal ileum:	Normal

POST-DIAGNOSTIC

I842 Internal hemorrhoids without complication

PROCEDURE

4523 Colonoscopy

COMPLICATION : None Complication

ESTIMATED BLOOD LOSS : N/A

BLOOD TRANSFUSION : N/A

PLAN : N/A



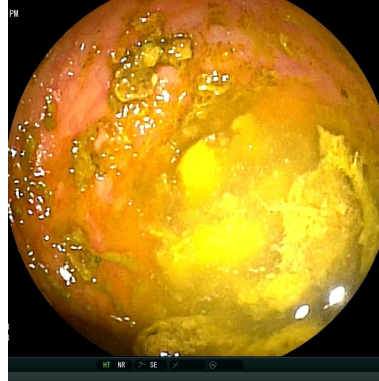

[1]



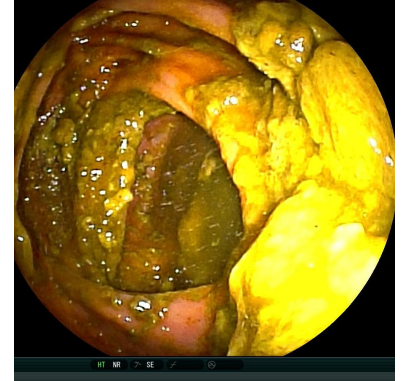

[2]



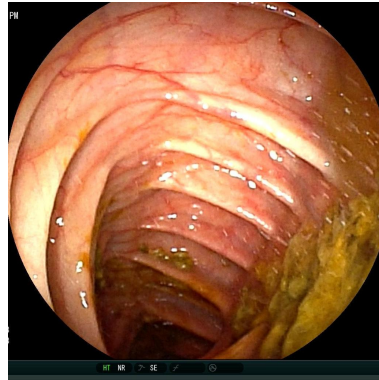

[3]



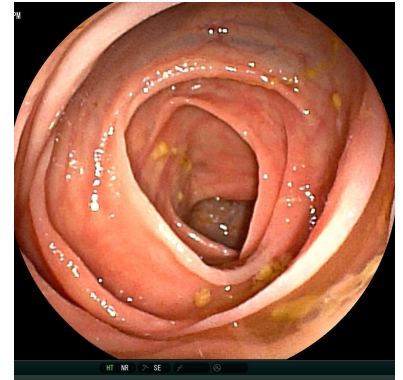

[4]



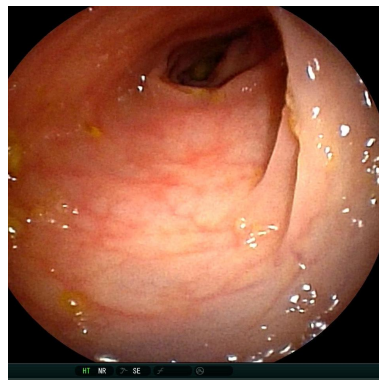

[5]



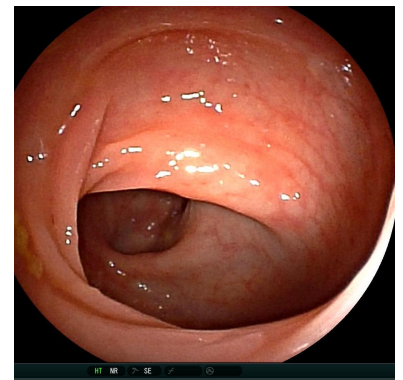

[6]



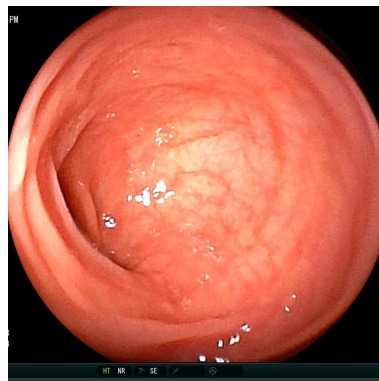

[7]



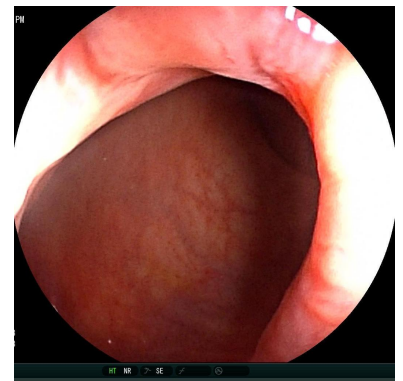

[8]

Signature _____ พญ.ปิยะธิดา วงศ์นรา

Reported by EndoINDEX