



โรงพยาบาลศิริราช

42 ตำบล ระแงง อำเภอ ศีขรภูมิ สุรินทร์
32110 044 561 341

HN :10922_000013339

Name : นางปานติฐา ษยา ฤทธิชัยกุล

Age : 01-01-1975 (50 ปี)

Operation Date : 01-02-2568 14:35:28

Treatment Coverage :

AN :

Gender: Female

Location :

Equipment : medica

หน่วยส่องกล้องทางเดินอาหาร

(Digestive Endoscopy Department)

Digestive Endoscopy Report (Colonoscopy)

ENDOSCOPIST

พญ.ปิยะธิดา วงศ์นรา

ASSISTANTS

N/A

ATTENDENT

PATIENT IN: 14:32:22

OPERATION TIME : 14:35:28 - 14:46:47 (11 Minutes)

WITHDRAWAL TIME : - 14:46:47 (886 Minutes)

INSERTION TIME : 14:35:28 - 00000000 (875 Minutes)

PLACE : Station02

ENDOSCOPE USED : medica SN 00000 [medica]

BRIEF HISTORY : FIT test+

INDICATION : Fit Positive

ANESTHESIA : TIVA

MEDICATION : N/A

PRE-DIAGNOSTIC : FIT test+

BOWEL PREPARATION : Fair

TECHNIQUE : None

FINDINGS:

Anal canal:	Normal
Rectum:	Small sessile polyp
Sigmoid Colon:	Normal
Descending Colon:	Normal
Splenic flexure:	Normal
Transverse Colon:	Normal
Hepatic flexure:	Normal
Ascending Colon:	Normal
Appendiceal Orifice:	Normal
Cecum:	Normal
Terminal ileum:	Normal

POST-DIAGNOSTIC

K621 Rectal polyp

PROCEDURE

4542 Polypectomy

COMPLICATION : None Complication

ESTIMATED BLOOD LOSS : N/A

BLOOD TRANSFUSION : N/A

PLAN : N/A



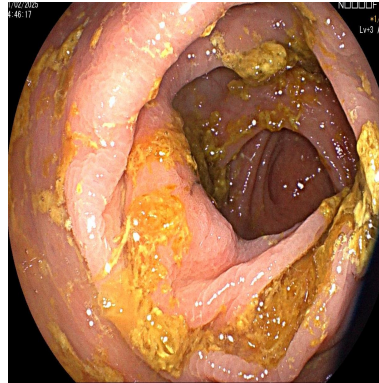

[1]



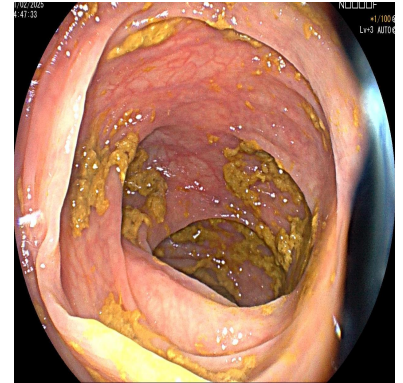

[2]



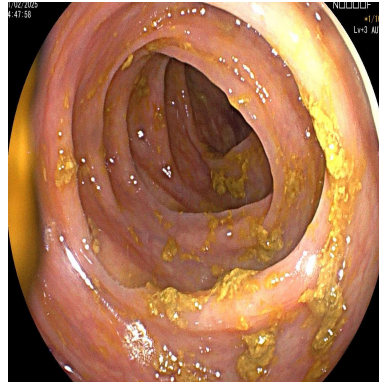

[3]



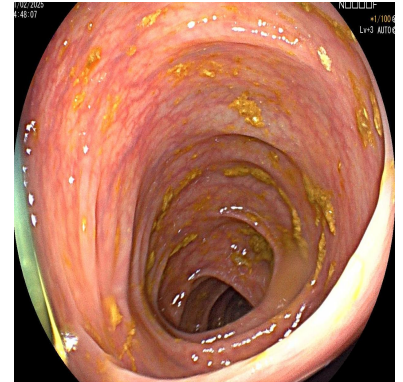

[4]



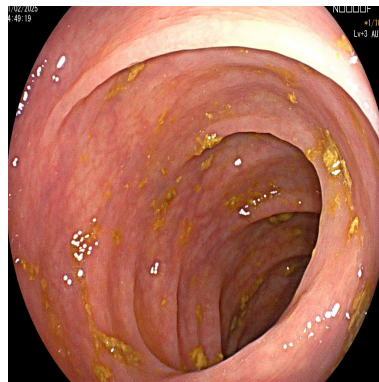

[5]



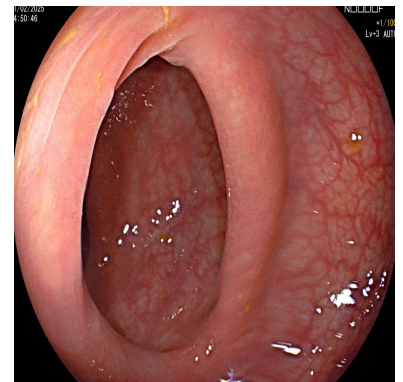

[6]



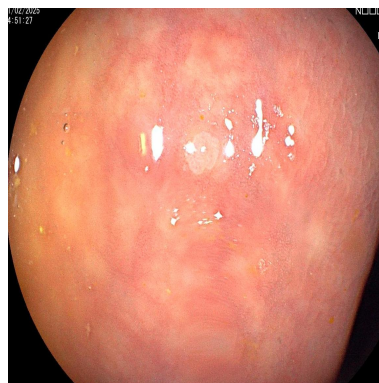

[7]



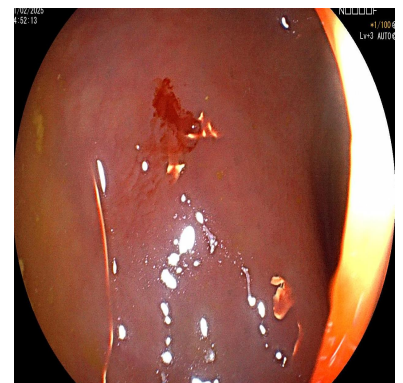

[8]

Signature

พญ.ปิยะธิดา วงศ์นรา

Reported by EndoINDEX