



โรงพยาบาลศิริราช

42 ตำบล ระแงง อำเภอ ศีขรภูมิ สุรินทร์
32110 044 561 341

HN :10922_000020807

Name : นางสุพร มะรัตดี
Age : 01-01-1970 (55 ปี)

Operation Date : 01-02-2568 09:05:31
Treatment Coverage :

AN :

Gender: Female

Location :

Equipment : medica

หน่วยส่องกล้องทางเดินอาหาร

(Digestive Endoscopy Department)

Digestive Endoscopy Report (Colonoscopy)

ENDOSCOPIST

endocapture

ASSISTANTS

N/A

ATTENDENT

PATIENT IN: 09:05:02

OPERATION TIME : 09:05:31 - 09:16:01 (10 Minutes)

WITHDRAWAL TIME : - 09:16:01 (556 Minutes)

INSERTION TIME : 09:05:31 - 00000000 (545 Minutes)

PLACE :

ENDOSCOPE USED : medica SN 00000 [medica]

BRIEF HISTORY : fit test positive

INDICATION : CRC screening

ANESTHESIA : TIVA

MEDICATION : N/A

PRE-DIAGNOSTIC : fit test positive

BOWEL PREPARATION : Excellent

TECHNIQUE : None

FINDINGS:

Anal canal: Normal

Rectum: Normal

Sigmoid Colon: Normal

POST-DIAGNOSTIC

Normal Colonoscopy

PROCEDURE

COMPLICATION : None Complication

ESTIMATED BLOOD LOSS : N/A

BLOOD TRANSFUSION : N/A

PLAN : N/A



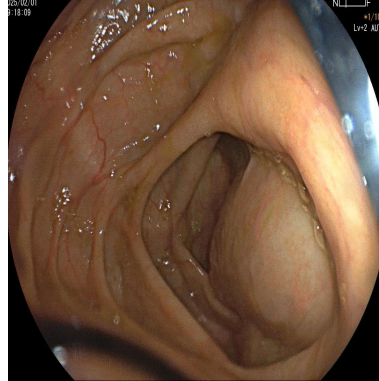

[1]



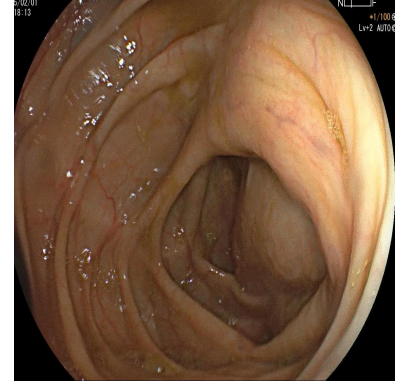

[2]



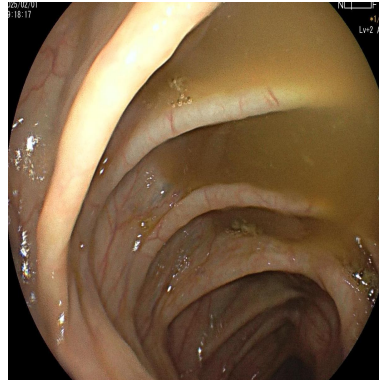

[3]



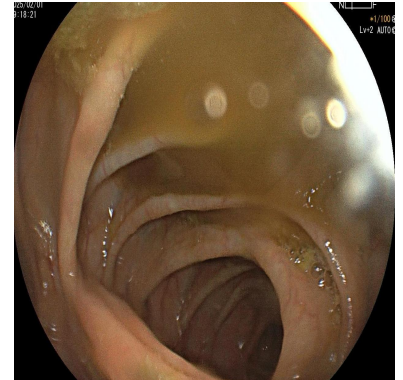

[4]



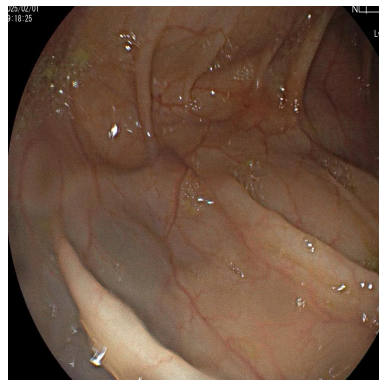

[5]



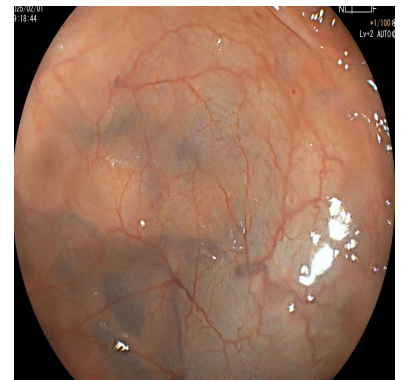

[6]



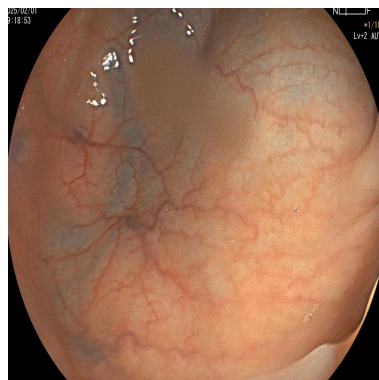

[7]



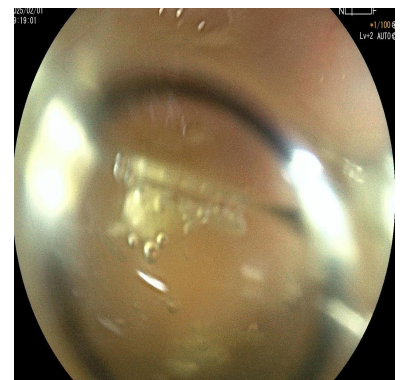

[8]

Signature_____endocapture

Reported by EndoINDEX



โรงพยาบาลศิริภูมิ

42 ตำบล ระแงง อำเภอ ศิขรภูมิ สุรินทร์
32110 044 561 341

หน่วยส่องกล้องทางเดินอาหาร
(Digestive Endoscopy Department)

Digestive Endoscopy Report (Colonoscopy)

HN :10922_000020807

Name : นางสุพร มะรัตติ
Age : 01-01-1970 (55 ปี)

Operation Date : 01-02-2568 09:05:31

Treatment Coverage :

AN :

Gender: Female

Location :

Equipment : medica



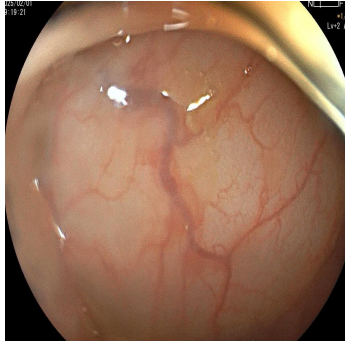

[9]



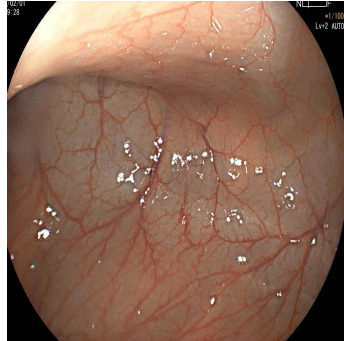

[10]



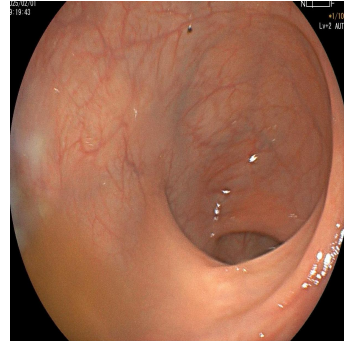

[11]

Signature_____endocapture

Reported by EndoINDEX