



โรงพยาบาลศิริภูมิ

42 ตำบล ระแงง อำเภอ ศิรภูมิ สุรินทร์  
32110 044 561 341

HN :10922\_000020807

Name : นางสุพร มะรัตติ  
Age : 01-01-1970 ( 55 ปี )

Operation Date : 01-02-2568 09:05:31  
Treatment Coverage :

AN :

Gender: Female

Location :

Equipment : medica

หน่วยส่องกล้องทางเดินอาหาร

(Digestive Endoscopy Department)

Digestive Endoscopy Report (Colonoscopy)

**ENDOSCOPIST**

endocapture

**ASSISTANTS**

N/A

**ATTENDENT**

**PATIENT IN:** 09:05:02

**OPERATION TIME :** 09:05:31 - 09:16:01 ( 10 Minutes )

**WITHDRAWAL TIME :** - 09:16:01 (556 Minutes)

**INSERTION TIME :** 09:05:31 - 00000000 ( 545 Minutes )

**PLACE :**

**ENDOSCOPE USED :** medica SN 00000 [medica]

**BRIEF HISTORY :** fit test positive

**INDICATION :** CRC screening

**ANESTHESIA :** TIVA

**MEDICATION :** N/A

**PRE-DIAGNOSTIC :** fit test positive

**BOWEL PREPARATION :** Excellent

**TECHNIQUE :** None

**FINDINGS:**

**Anal canal:** Normal

**Rectum:** Normal

**Sigmoid Colon:** Normal

**POST-DIAGNOSTIC**

**Normal Colonoscopy**

**PROCEDURE**

**COMPLICATION :** None Complication

**ESTIMATED BLOOD LOSS :** N/A

**BLOOD TRANSFUSION :** N/A

**PLAN :** N/A

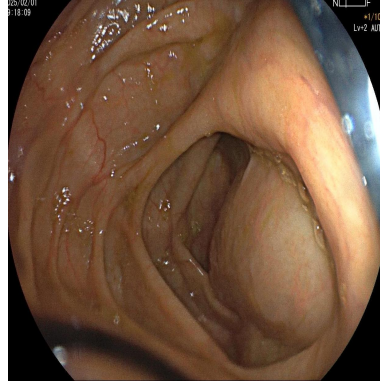

[1]

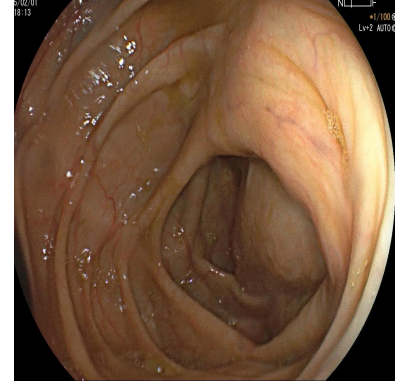

[2]

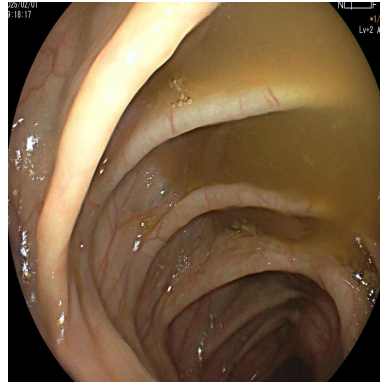

[3]

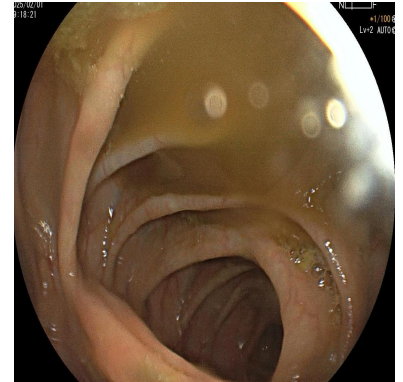

[4]

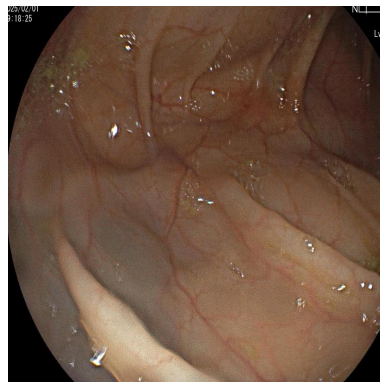

[5]

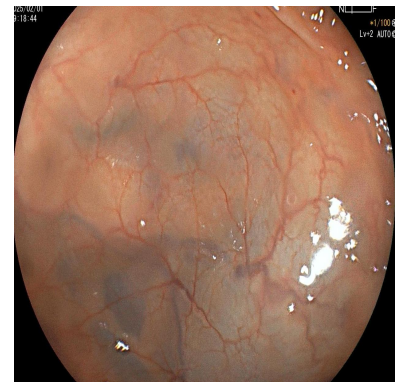

[6]

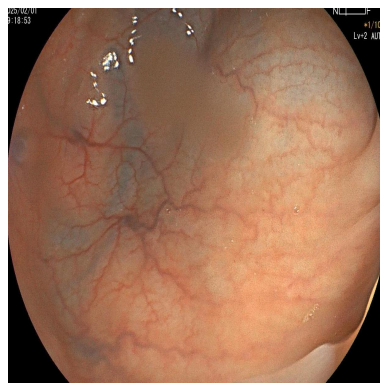

[7]

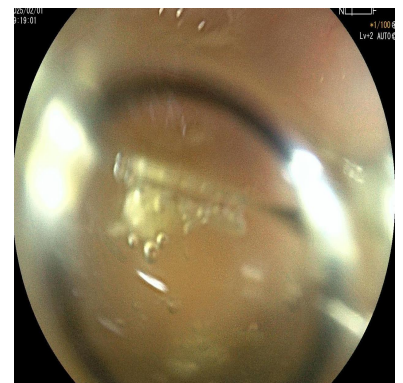

[8]

Signature

endocapture

Reported by EndoINDEX



โรงพยาบาลศิริราช

42 ตำบล ระแงง อำเภอ ศิขรภูมิ สุรินทร์  
32110 044 561 341

HN :10922\_000020807

Name : นางสุพร มะรัตติ  
Age : 01-01-1970 ( 55 ปี )

Operation Date : 01-02-2568 09:05:31

Treatment Coverage :

AN :

Gender: Female

Location :

Equipment : medica

หน่วยส่องกล้องทางเดินอาหาร  
(Digestive Endoscopy Department)

Digestive Endoscopy Report (Colonoscopy)

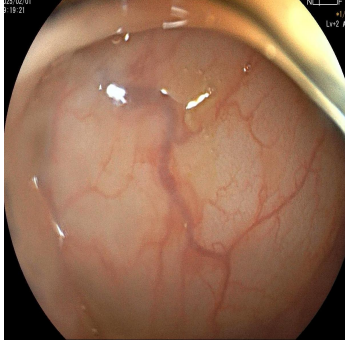

[9]

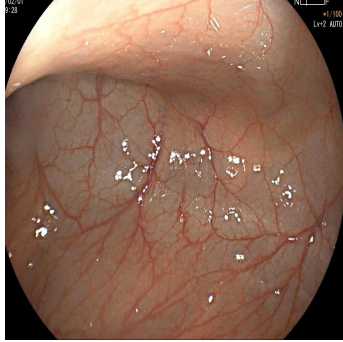

[10]

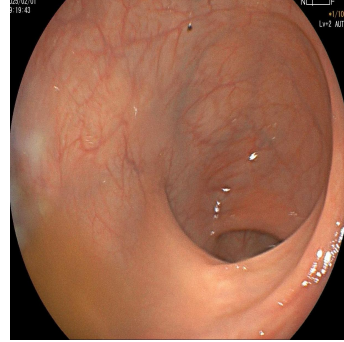

[11]

Signature

endocapture

Reported by EndoINDEX