



โรงพยาบาลศิริราช

42 ตำบล ระแงง อำเภอ ศิขรภูมิ สุรินทร์
32110 044 561 341

HN :10922_000023918

Name : นางอำไพ เห่งพันธ์

Age : 01-01-1957 (68 ปี)

Operation Date : 01-02-2568 11:52:05

Treatment Coverage :

AN :

Gender: Female

Location :

Equipment : medica

หน่วยส่องกล้องทางเดินอาหาร

(Digestive Endoscopy Department)

Digestive Endoscopy Report (Colonoscopy)

ENDOSCOPIST

นพ.สิขานนท์ ยืนยาว

ASSISTANTS

N/A

ATTENDENT

PATIENT IN: 11:48:36

OPERATION TIME : 11:52:05 - 12:20:14 (28 Minutes)

WITHDRAWAL TIME : - 12:20:14 (740 Minutes)

INSERTION TIME : 11:52:05 - 00000000 (712 Minutes)

PLACE :

ENDOSCOPE USED : medica SN 00000 [medica]

BRIEF HISTORY : FIT +ve

INDICATION :

ANESTHESIA : N/A

MEDICATION : N/A

PRE-DIAGNOSTIC :

BOWEL PREPARATION : Excellent

TECHNIQUE : None

FINDINGS:

Anal canal: Normal

Rectum: Normal

Sigmoid Colon: Perforation at
rectosigmoid junction 15
cm from AV

Descending Colon: N/A

Splenic flexure: N/A

Transverse Colon: N/A

Hepatic flexure: N/A

Ascending Colon: N/A

Appendiceal Orifice: N/A

Cecum: N/A

Terminal ileum: N/A

POST-DIAGNOSTIC

PROCEDURE

Hemoclip 4 pcs. 4523 Colonoscopy

COMPLICATION : Perforation
s/p Hemoclip at perforation site x 4 pcs. with
paracentesis for release pressure

ESTIMATED BLOOD LOSS : 1 ml.

BLOOD TRANSFUSION : N/A

PLAN : N/A



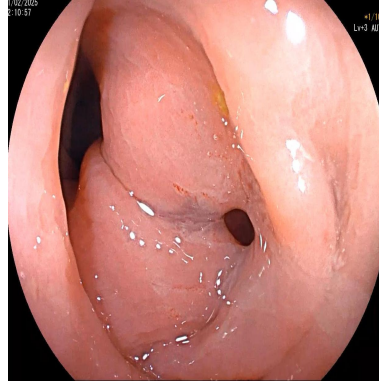

[1]Sigmoid Colon
perforated site

Signature _____ นพ.สิขานนท์ ยืนยาว

Reported by EndoINDEX