



โรงพยาบาลศิริราช

42 ตำบล ระแงง อำเภอ ศีขรภูมิ สุรินทร์
32110 044 561 341

HN :10922_000031523

Name : นายสุคนธ์ ศรีสม
Age : 01-01-1966 (59 ปี)

Operation Date : 01-02-2568 09:23:12
Treatment Coverage :

AN :

Gender: Male

Location :

Equipment : medica

หน่วยส่องกล้องทางเดินอาหาร

(Digestive Endoscopy Department)

Digestive Endoscopy Report (Colonoscopy)

ENDOSCOPIST

endocapture

ASSISTANTS

N/A

ATTENDENT

PATIENT IN: 09:20:48

OPERATION TIME : 09:23:12 - 09:31:28 (8 Minutes)

WITHDRAWAL TIME : - 09:31:28 (571 Minutes)

INSERTION TIME : 09:23:12 - 00000000 (563 Minutes)

PLACE :

ENDOSCOPE USED : medica SN 00000 [medica]

BRIEF HISTORY : fit test pos

INDICATION : CRC screening

ANESTHESIA : IV sedation

TIVA

MEDICATION : N/A

PRE-DIAGNOSTIC :

BOWEL PREPARATION : Good

TECHNIQUE : None

FINDINGS:

Anal canal:

Normal

Rectum:

Pedunculated polyp at 15 cm from AV >> polypectomy

Sigmoid Colon:

Normal

Descending Colon:

Normal

Splenic flexure:

Normal

Transverse Colon:

Normal

Hepatic flexure:

Normal

Ascending Colon:

Normal

Appendiceal Orifice:

Normal

Cecum:

Normal

Terminal ileum:

Normal

POST-DIAGNOSTIC

K635 Colonic polyp

PROCEDURE

4542 Polypectomy

Hemoclip 1 pcs.

COMPLICATION : None Complication

ESTIMATED BLOOD LOSS : N/A

BLOOD TRANSFUSION : N/A

PLAN : N/A



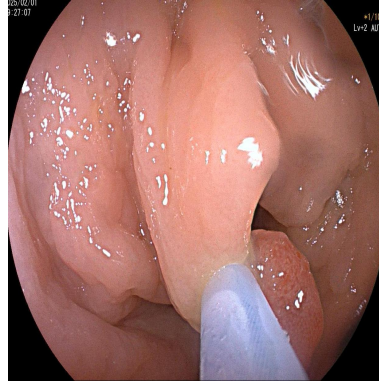

[1]



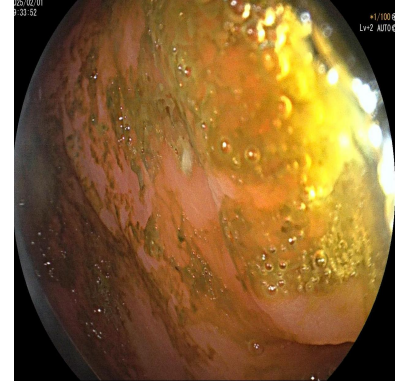

[2]



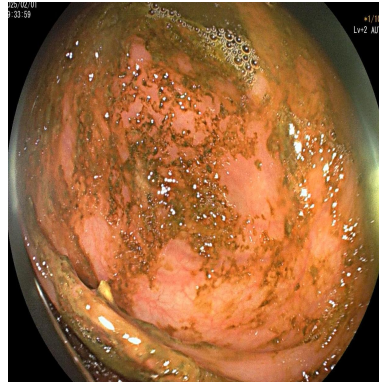

[3]



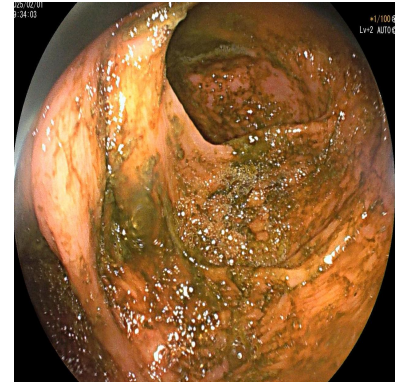

[4]



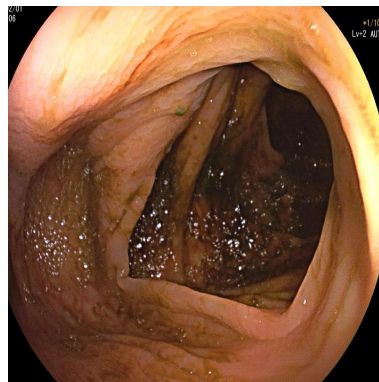

[5]



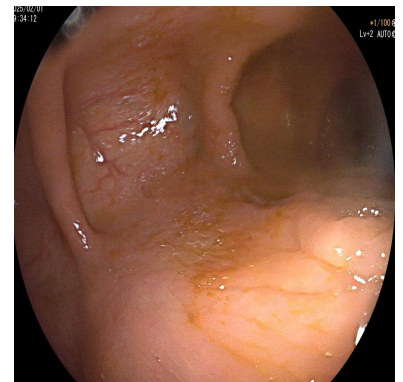

[6]



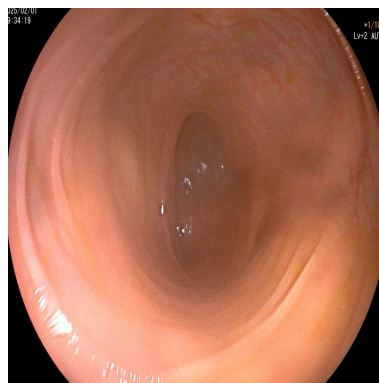

[7]



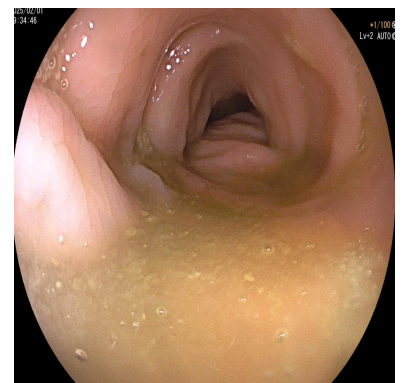

[8]

Signature_____endocapture

Reported by EndoINDEX



โรงพยาบาลศิริภูมิ

42 ตำบล ระแงง อำเภอ ศิขรภูมิ สุรินทร์
32110 044 561 341

หน่วยส่องกล้องทางเดินอาหาร
(Digestive Endoscopy Department)

Digestive Endoscopy Report (Colonoscopy)

HN :10922_000031523

Name : นายสุคนธ์ ศรีสม
Age : 01-01-1966 (59 ปี)

Operation Date : 01-02-2568 09:23:12

Treatment Coverage :

AN :

Gender: Male

Location :

Equipment : medica



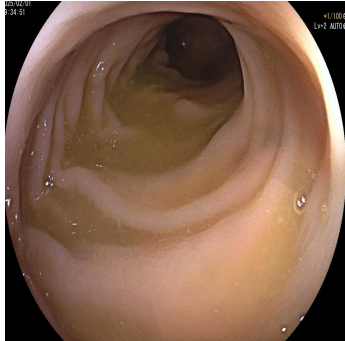

[9]



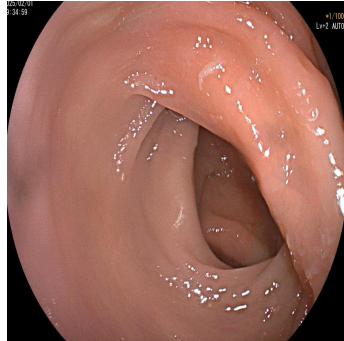

[10]



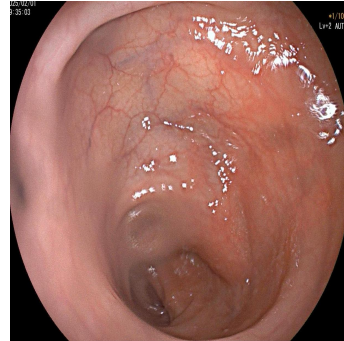

[11]



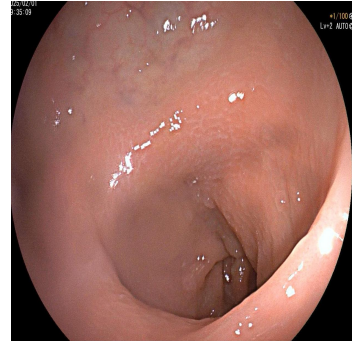

[12]



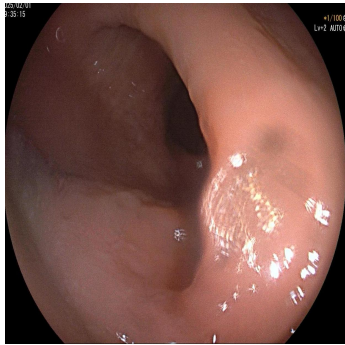

[13]

Signature_____endocapture

Reported by EndoINDEX