



โรงพยาบาลศิริราช

42 ตำบล ระแงง อำเภอ ศีรภูมิ สุรินทร์  
32110 044 561 341

HN :10922\_000033299

Name : นายอ่อนศรี หายุกกล้า

Age : 01-01-1973 ( 52 ปี )

Operation Date : 01-02-2568 10:07:13

Treatment Coverage :

AN :

Gender: Male

Location :

Equipment : medica

หน่วยส่องกล้องทางเดินอาหาร

(Digestive Endoscopy Department)

Digestive Endoscopy Report (Colonoscopy)

#### ENDOSCOPIST

พญ.ปิยะธิดา วงศ์นรา

#### ASSISTANTS

N/A

#### ATTENDENT

PATIENT IN: 10:05:56

OPERATION TIME : 10:07:13 - 10:15:06 ( 7 Minutes )

WITHDRAWAL TIME : 10:12:31 - 10:15:06 ( 2 Minutes )

INSERTION TIME : 10:07:13 - 10:12:31 ( 5 Minutes )

PLACE : Station02

ENDOSCOPE USED : medica SN 00000 [medica]

BRIEF HISTORY : FIT test+

INDICATION : Fit Positive

ANESTHESIA : N/A

MEDICATION : N/A

PRE-DIAGNOSTIC : FIT test+

BOWEL PREPARATION : Fair

TECHNIQUE : None

#### FINDINGS:

|                      |                          |
|----------------------|--------------------------|
| Anal canal:          | Internal hemorrhoid gr.1 |
| Rectum:              | Normal                   |
| Sigmoid Colon:       | Normal                   |
| Descending Colon:    | Normal                   |
| Splenic flexure:     | Normal                   |
| Transverse Colon:    | Normal                   |
| Hepatic flexure:     | Normal                   |
| Ascending Colon:     | Normal                   |
| Appendiceal Orifice: | Normal                   |
| Cecum:               | Normal                   |
| Terminal ileum:      | Normal                   |

#### POST-DIAGNOSTIC

I842 Internal hemorrhoids without complication

#### PROCEDURE

COMPLICATION : None Complication

ESTIMATED BLOOD LOSS : N/A

BLOOD TRANSFUSION : N/A

PLAN : N/A



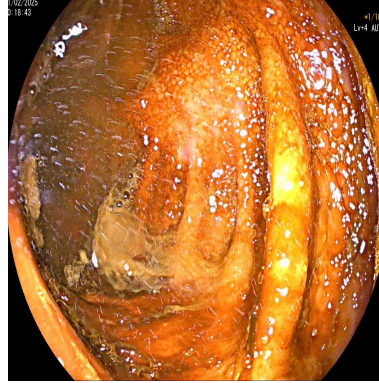

[1]



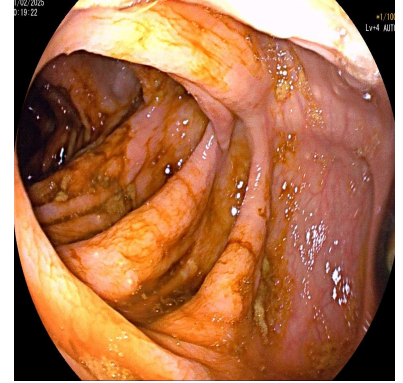

[2]



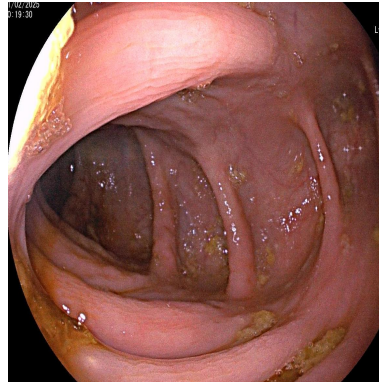

[3]



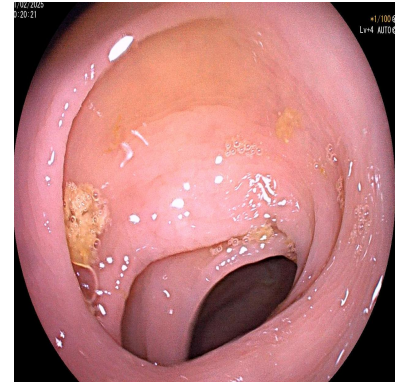

[4]



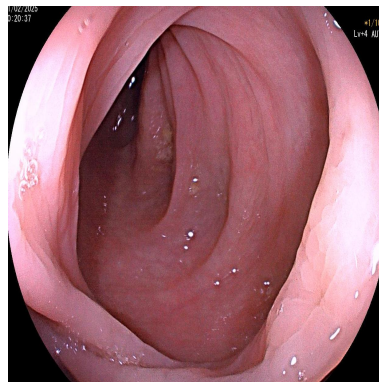

[5]



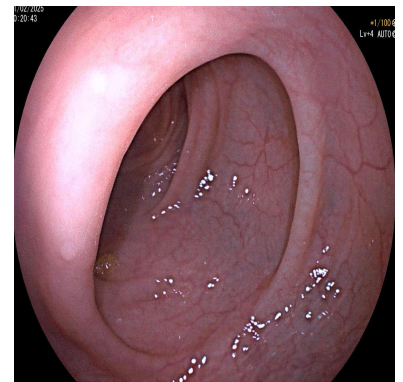

[6]



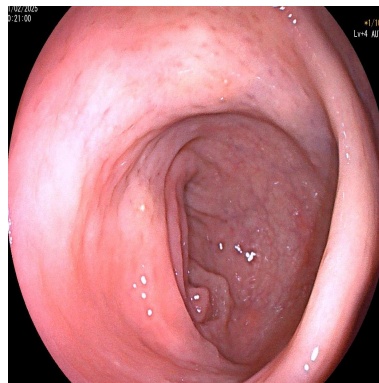

[7]



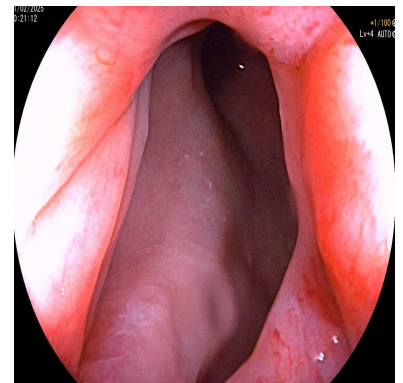

[8]

Signature \_\_\_\_\_ พญ.ปิยะธิดา วงศ์นรา

Reported by EndoINDEX