



โรงพยาบาลศิริราช

42 ตำบล ระแงง อำเภอ ศิรภูมิ สุรินทร์
32110 044 561 341

HN :10922_000058210

Name : นางอุไร จามแพง
Age : 01-01-2025 (0 ปี)

Operation Date : 31-01-2568 14:30:50
Treatment Coverage :

AN :

Gender: Female

Location :

Equipment : medica

หน่วยส่องกล้องทางเดินอาหาร

(Digestive Endoscopy Department)

Digestive Endoscopy Report (Colonoscopy)

ENDOSCOPIST

พว.พัชร ฮ่อรินทร์

ASSISTANTS

N/A

ATTENDENT

PATIENT IN: 14:30:48

OPERATION TIME : 14:30:50 - 14:36:15 (5 Minutes)

WITHDRAWAL TIME : - 14:36:15 (876 Minutes)

INSERTION TIME : 14:30:50 - 00000000 (870 Minutes)

PLACE :

ENDOSCOPE USED : medica SN 00000 [medica]

BRIEF HISTORY : fit +

INDICATION : CRC screening

ANESTHESIA : N/A

MEDICATION : N/A

PRE-DIAGNOSTIC : fit +

BOWEL PREPARATION : Good

TECHNIQUE : None

FINDINGS:

Anal canal:

Normal

Rectum:

Normal

Sigmoid Colon:

Normal

Descending Colon:

Normal

Splenic flexure:

Normal

Transverse Colon:

Normal

Hepatic flexure:

Normal

Ascending Colon:

Normal

Appendiceal Orifice:

Normal

Cecum:

Normal

Terminal ileum:

N/A

POST-DIAGNOSTIC

Normal Colonoscopy

PROCEDURE

4523 Colonoscopy

COMPLICATION : None Complication

ESTIMATED BLOOD LOSS : N/A

BLOOD TRANSFUSION : N/A

PLAN : N/A



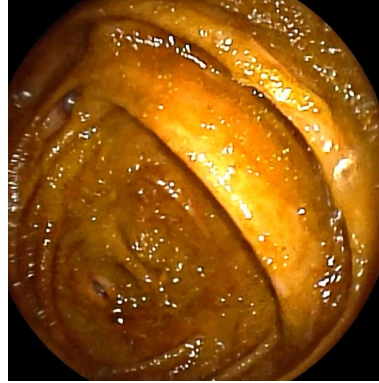

[1]Cecum



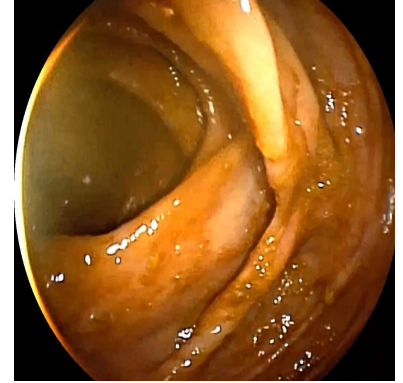

[2]Ascending Colon



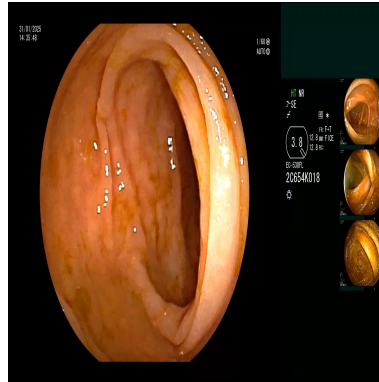

[3]Hepatic flexure



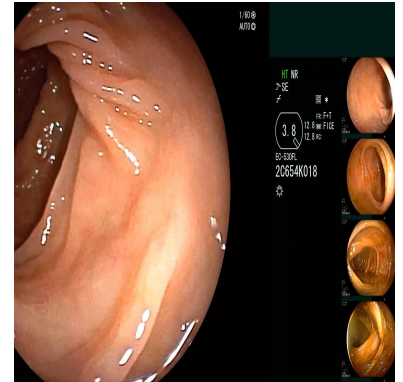

[4]Transverse Colon



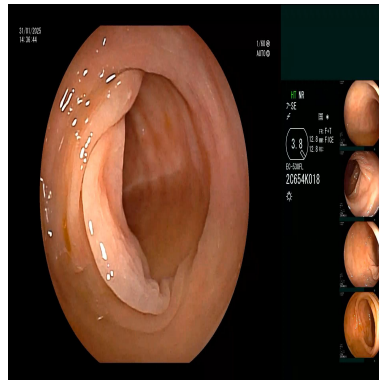

[5]Descending Colon



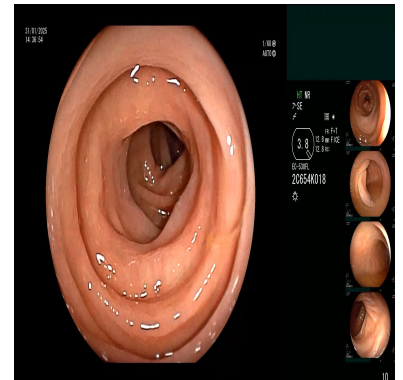

[6]Sigmoid Colon



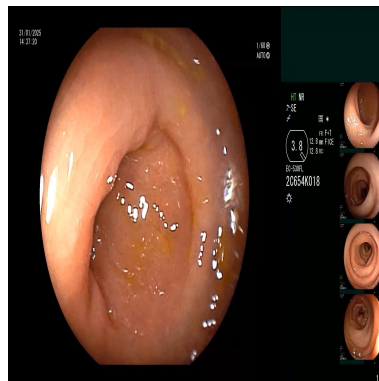

[7]Sigmoid Colon



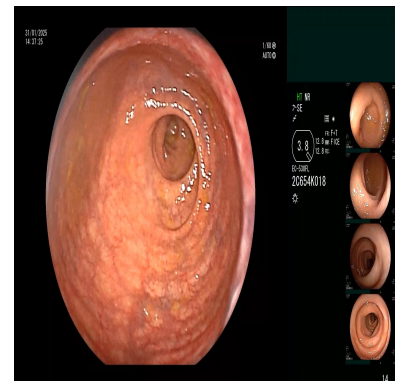

[8]Rectum

Signature

พว.พัชร ฮ่อรินทร์

Reported by EndoINDEX