



โรงพยาบาลศิริราช

42 ตำบล ระแงง อำเภอ ศีขรภูมิ สุรินทร์  
32110 044 561 341

HN :10922\_000069026

Name : น.ส.ทีม ไหมทอง  
Age : 01-01-2025 ( 0 ปี )

Operation Date : 31-01-2568 14:30:15  
Treatment Coverage :

AN :

Gender: Female

Location :

Equipment : medica

หน่วยส่องกล้องทางเดินอาหาร

(Digestive Endoscopy Department)

Digestive Endoscopy Report (Colonoscopy)

#### ENDOSCOPIST

นพ.กวนาก ราชบัณฑิต

#### ASSISTANTS

N/A

#### ATTENDENT

PATIENT IN: 14:29:32

OPERATION TIME : 14:30:15 - 14:43:40 ( 13 Minutes )

WITHDRAWAL TIME : 14:38:22 - 14:43:40 ( 5 Minutes )

INSERTION TIME : 14:30:15 - 14:38:22 ( 8 Minutes )

PLACE :

ENDOSCOPE USED : medica SN 00000 [medica]

BRIEF HISTORY :

INDICATION :

ANESTHESIA : N/A

MEDICATION : N/A

BOWEL PREPARATION : None

TECHNIQUE : None

FINDINGS:

Anal canal:

Normal

Rectum:

Normal

Sigmoid Colon:

pedunculate 0.3 cm at 30 cm from AV

Descending Colon:

Normal

Splenic flexure:

Normal

Transverse Colon:

Normal

Hepatic flexure:

Normal

Ascending Colon:

Normal

Appendiceal Orifice:

Normal

Cecum:

Normal

Terminal ileum:

Normal

POST-DIAGNOSTIC

K635 Colonic polyp

PROCEDURE

4523 Colonoscopy

4542 Polypectomy

Hemoclip 1 pcs.

COMPLICATION : No Immediate Complication

ESTIMATED BLOOD LOSS : N/A

BLOOD TRANSFUSION : N/A

PLAN : N/A



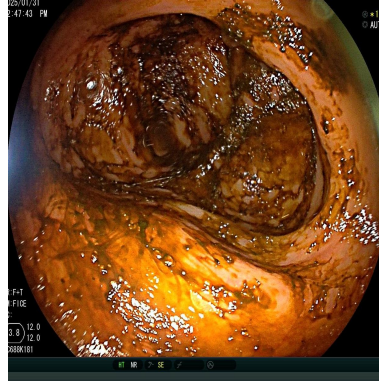

[1]



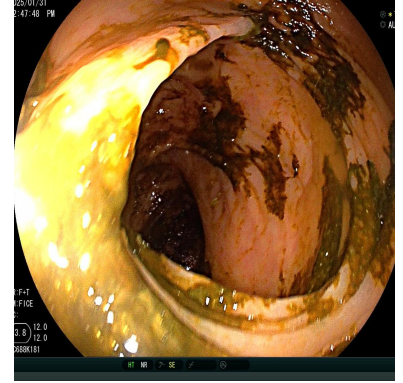

[2]



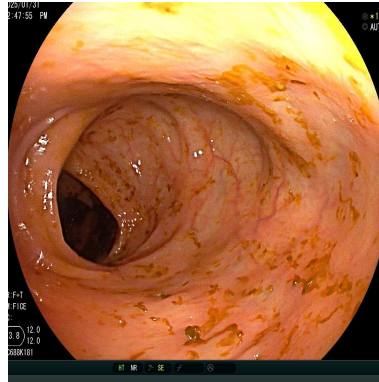

[3]



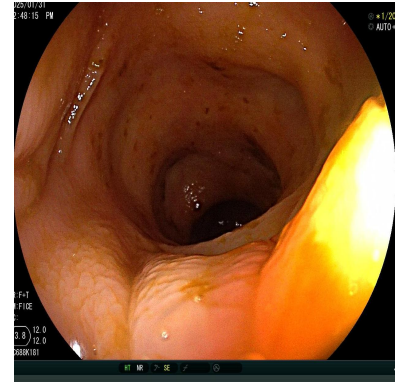

[4]



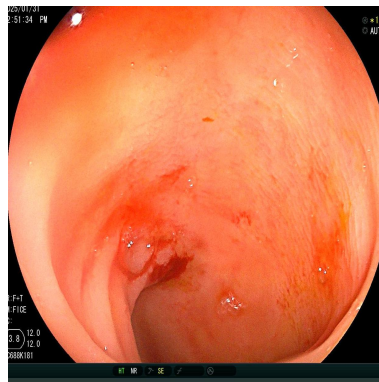

[5]



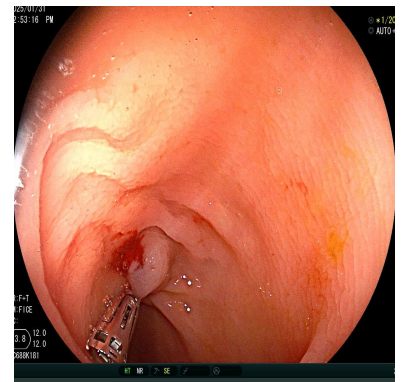

[6]



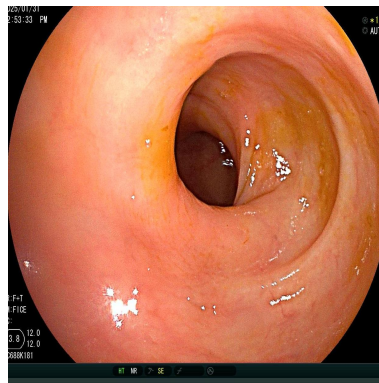

[7]



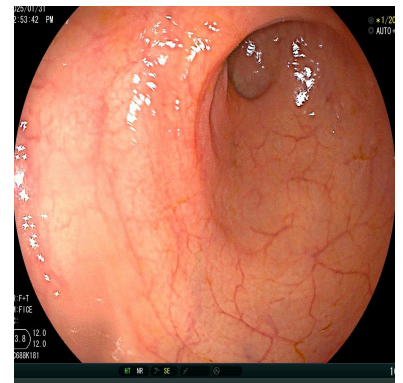

[8]

Signature

นพ.กวนาก ราชบัณฑิต

Reported by EndoINDEX