



โรงพยาบาลศิริราช

42 ตำบล ระแงง อำเภอ ศีขรภูมิ สุรินทร์
32110 044 561 341

HN :10922_000074778

Name : นายสมศักดิ์ คำดี
Age : 01-01-1965 (60 ปี)

Operation Date : 01-02-2568 10:04:37
Treatment Coverage :

AN :

Gender: Male

Location :

Equipment : medica

หน่วยส่องกล้องทางเดินอาหาร

(Digestive Endoscopy Department)

Digestive Endoscopy Report (Colonoscopy)

ENDOSCOPIST

นพ.นภาพงษ์ ประดับสุข

ASSISTANTS

N/A

ATTENDENT

PATIENT IN: 10:04:36

OPERATION TIME : 10:04:37 - 10:11:27 (6 Minutes)

WITHDRAWAL TIME : 10:07:52 - 10:11:27 (3 Minutes)

INSERTION TIME : 10:04:37 - 10:07:52 (3 Minutes)

PLACE :

ENDOSCOPE USED : medica SN 00000 [medica]

BRIEF HISTORY : FIT test+ve

INDICATION : Fit Positive

ANESTHESIA : N/A

MEDICATION : N/A

PRE-DIAGNOSTIC :

BOWEL PREPARATION : Good

TECHNIQUE : None

FINDINGS:

Anal canal:	Normal
Rectum:	Normal
Sigmoid Colon:	Normal
Descending Colon:	Normal
Splenic flexure:	Normal
Transverse Colon:	Normal
Hepatic flexure:	Normal
Ascending Colon:	Normal
Appendiceal Orifice:	Normal
Cecum:	Normal
Terminal ileum:	Normal

POST-DIAGNOSTIC

Normal Colonoscopy

PROCEDURE

COMPLICATION : None Complication

ESTIMATED BLOOD LOSS : N/A

BLOOD TRANSFUSION : N/A

PLAN : N/A



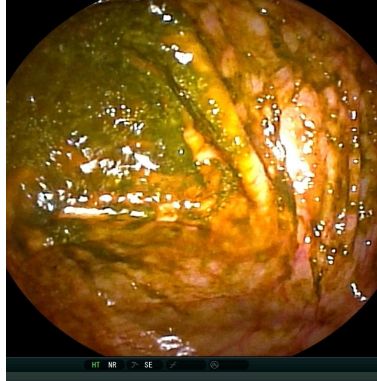

[1]



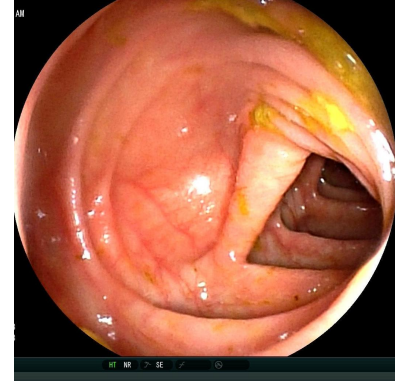

[2]



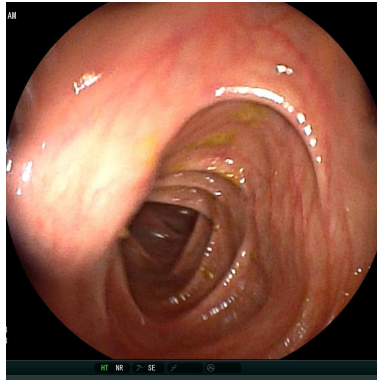

[3]



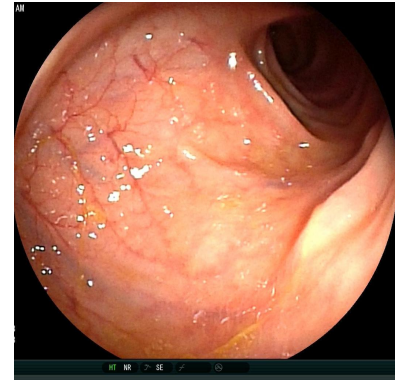

[4]



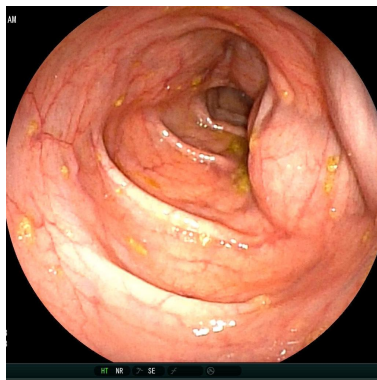

[5]



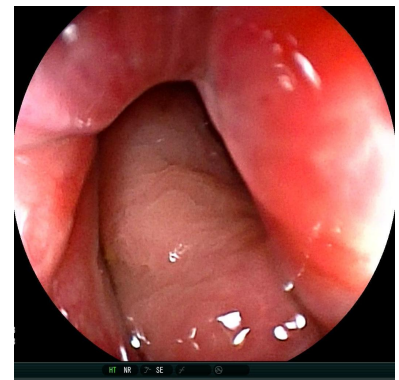

[6]

Signature

นพ.นภาพงษ์ ประดับสุข

Reported by EndoINDEX