



โรงพยาบาลศิริราช

42 ตำบล ระแงง อำเภอ ศีขรภูมิ สุรินทร์
32110 044 561 341

HN :10922_000093636

Name : นายสมพร ดีสม
Age : 01-01-1960 (65 ปี)

Operation Date : 01-02-2568 14:32:25
Treatment Coverage :

AN :

Gender: Male

Location :

Equipment : medica

หน่วยส่องกล้องทางเดินอาหาร

(Digestive Endoscopy Department)

Digestive Endoscopy Report (Colonoscopy)

ENDOSCOPIST

ASSISTANTS

ATTENDENT

พญ.พิชชา เหลืองเจริญทิพย์ N/A

นพ.ธีรพันธ์ ทองกรณ

PATIENT IN: 14:31:35

OPERATION TIME : 14:32:25 - 14:39:04 (6 Minutes)

WITHDRAWAL TIME : 14:37:20 - 14:39:04 (1 Minutes)

INSERTION TIME : 14:32:25 - 14:37:20 (4 Minutes)

PLACE :

ENDOSCOPE USED : medica SN 00000 [medica]

BRIEF HISTORY : fit test positive

INDICATION : CRC screening

ANESTHESIA : TIVA

MEDICATION : N/A

PRE-DIAGNOSTIC :

BOWEL PREPARATION : Fair

TECHNIQUE : None

FINDINGS:

Anal canal:	Normal
Rectum:	Normal
Sigmoid Colon:	Normal
Descending Colon:	Normal
Splenic flexure:	Normal
Transverse Colon:	Normal
Hepatic flexure:	Normal
Ascending Colon:	Normal
Appendiceal Orifice:	Normal
Cecum:	Normal
Terminal ileum:	Normal

POST-DIAGNOSTIC

Normal Colonoscopy

PROCEDURE

4523 Colonoscopy

COMPLICATION : None Complication

ESTIMATED BLOOD LOSS : N/A

BLOOD TRANSFUSION : N/A

PLAN : N/A



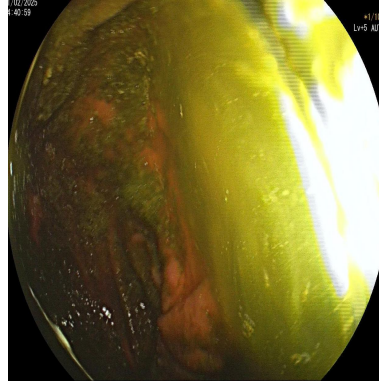

[1]



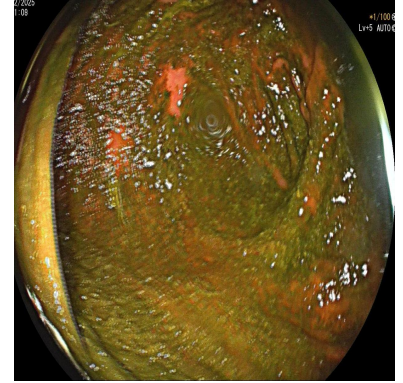

[2]



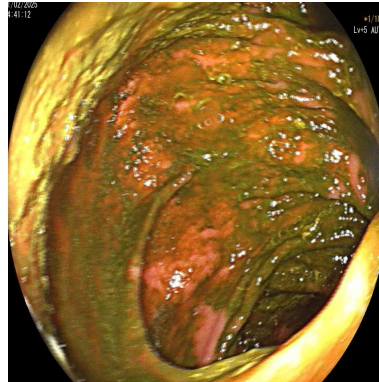

[3]



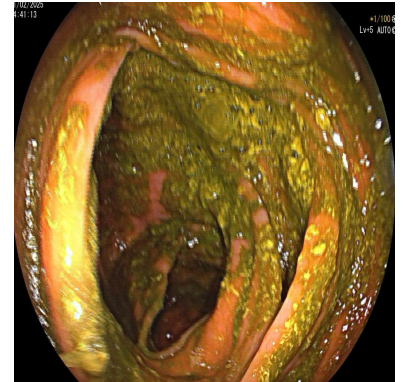

[4]



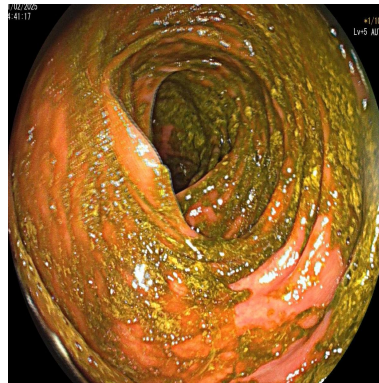

[5]



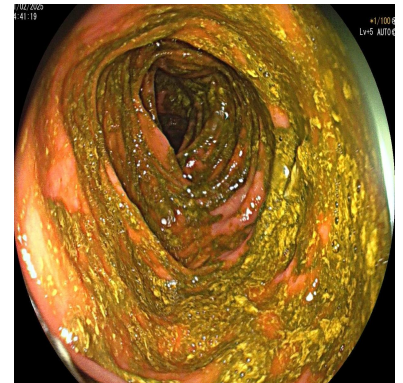

[6]



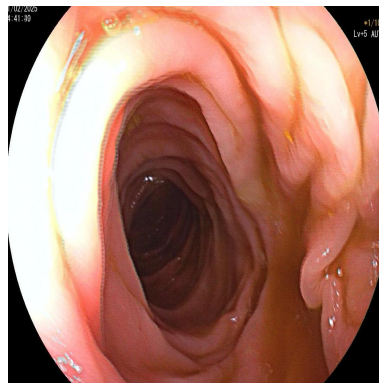

[7]



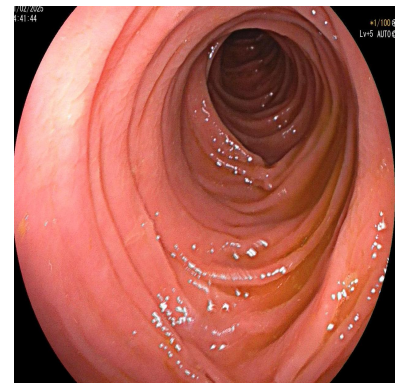

[8]

Signature

พิชชา

พญ.พิชชา เหลืองเจริญทิพย์

Reported by EndoINDEX



โรงพยาบาลศิริภูมิ

42 ตำบล ระแงง อำเภอ ศิรภูมิ สุรินทร์
32110 044 561 341

หน่วยส่องกล้องทางเดินอาหาร
(Digestive Endoscopy Department)

Digestive Endoscopy Report (Colonoscopy)

HN :10922_000093636

Name : นายสมพร ดีสม
Age : 01-01-1960 (65 ปี)

Operation Date : 01-02-2568 14:32:25
Treatment Coverage :

AN :

Gender: Male

Location :

Equipment : medica



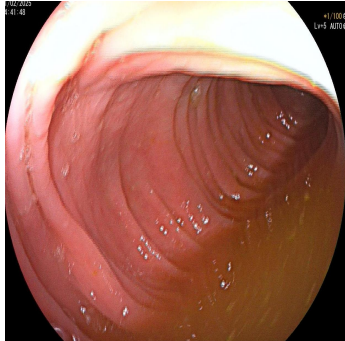

[9]



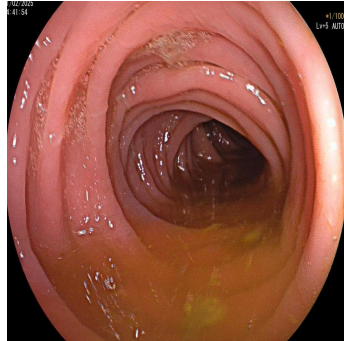

[10]



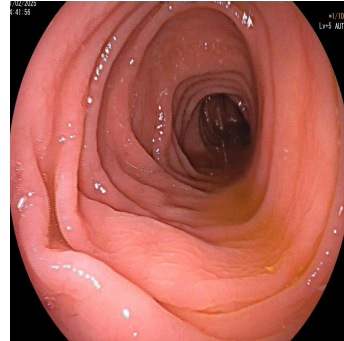

[11]



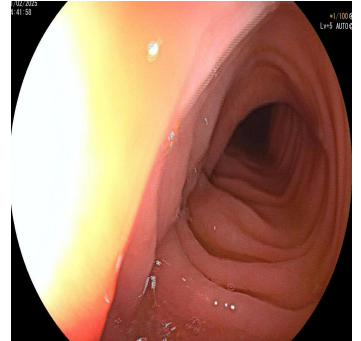

[12]



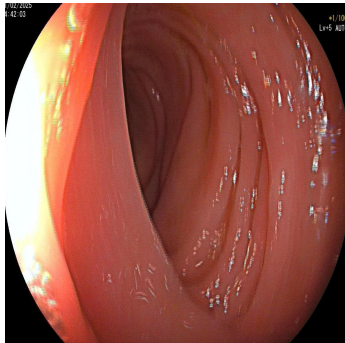

[13]



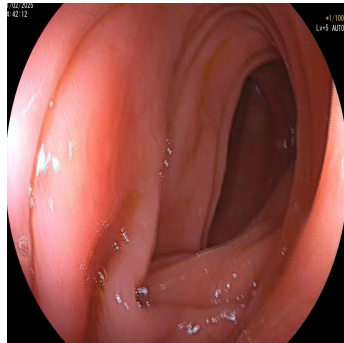

[14]



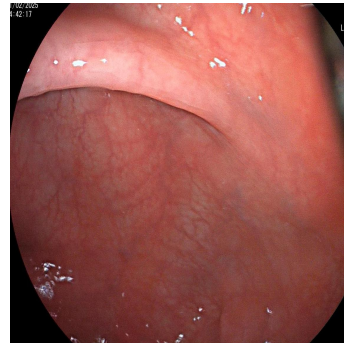

[15]



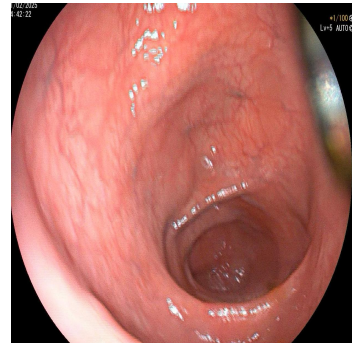

[16]



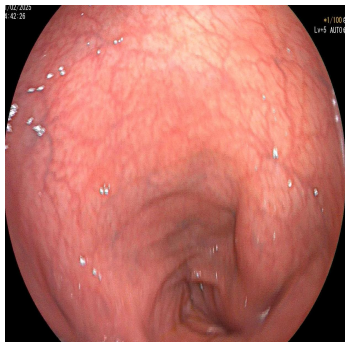

[17]



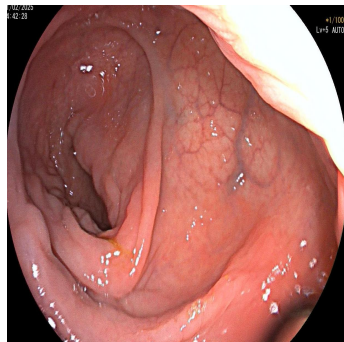

[18]

Signature

พญ.พิชชา เหลืองเจริญทิพย์

Reported by EndoINDEX