



โรงพยาบาลศิริราช

42 ตำบล ระแงง อำเภอ ศีขรภูมิ สุรินทร์
32110 044 561 341

HN :10922_000098574

Name : นางเอี่ยม โกศล
Age : 01-01-1963 (62 ปี)

Operation Date : 01-02-2568 14:02:49

Treatment Coverage :

AN :

Gender: Female

Location :

Equipment : medica

หน่วยส่องกล้องทางเดินอาหาร

(Digestive Endoscopy Department)

Digestive Endoscopy Report (Colonoscopy)

ENDOSCOPIST

นพ.รณรณก สำเภาเงิน

ASSISTANTS

N/A

ATTENDENT

PATIENT IN: 14:01:42

OPERATION TIME : 14:02:49 - 14:26:14 (23 Minutes)

WITHDRAWAL TIME : 14:08:46 - 14:26:14 (17 Minutes)

INSERTION TIME : 14:02:49 - 14:08:46 (5 Minutes)

PLACE :

ENDOSCOPE USED : medica SN 00000 [medica]

BRIEF HISTORY : FIT test positive

INDICATION : Fit Positive

ANESTHESIA : TIVA

MEDICATION : N/A

PRE-DIAGNOSTIC :

BOWEL PREPARATION : Good

TECHNIQUE : None

FINDINGS:

Anal canal: Normal

Rectum: Normal

Sigmoid Colon: Normal

Descending Colon: Normal

Splenic flexure: Normal

Transverse Colon: Normal

Hepatic flexure: Normal

Ascending Colon: Colonic polyp 65 cm from AV, size 7 mm

Appendiceal Orifice: Normal

Cecum: Normal

Terminal ileum: Normal

POST-DIAGNOSTIC

K635 Colonic polyp

PROCEDURE

4523 Colonoscopy

4542 Polypectomy

Hemoclip 1 pcs.

1 Bottle

COMPLICATION : No Immediate Complication

ESTIMATED BLOOD LOSS : N/A

BLOOD TRANSFUSION : N/A

PLAN : N/A



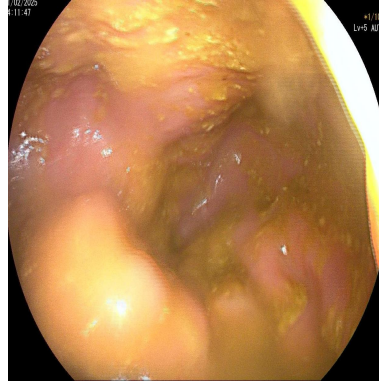

[1]Cecum



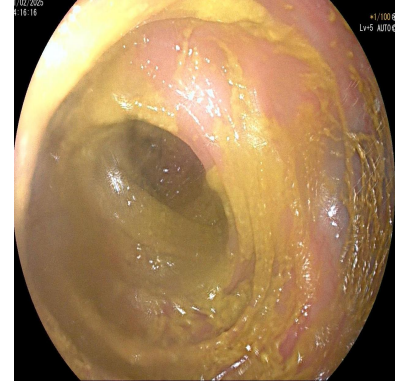

[2]Ascending Colon



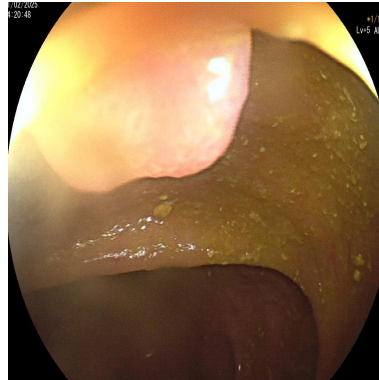

[3]Ascending Colon
polyp 65 cm from AV



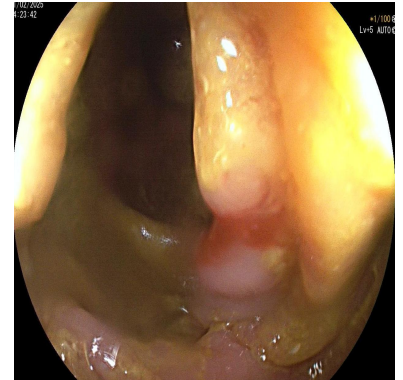

[4]Ascending Colon
S/P polypectomy



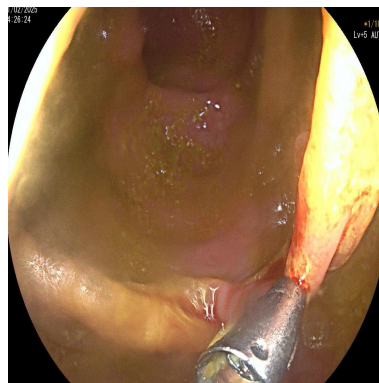

[5]Ascending Colon
S/P hemoclip



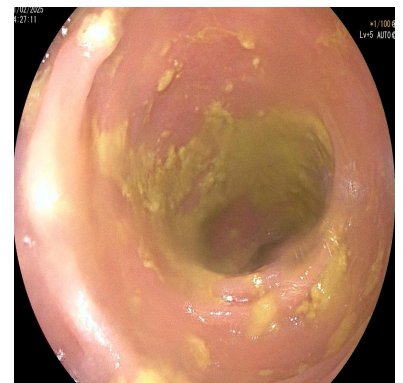

[6]Transverse Colon



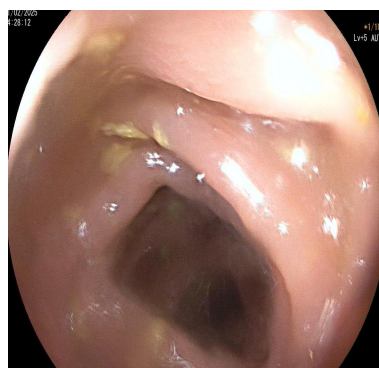

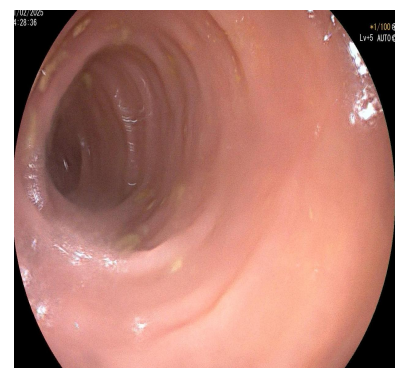

Signature _____ นพ.รณรณก สำเภาเงิน

Reported by EndoINDEX



โรงพยาบาลศิริภูมิ

42 ตำบล ระแงง อำเภอ ศีขรภูมิ สุรินทร์
32110 044 561 341

หน่วยส่องกล้องทางเดินอาหาร
(Digestive Endoscopy Department)

Digestive Endoscopy Report (Colonoscopy)

HN :10922_000098574

Name : นางเอี่ยม โกศล

Age : 01-01-1963 (62 ปี)

Operation Date : 01-02-2568 14:02:49

Treatment Coverage :

AN :

Gender: Female

Location :

Equipment : medica



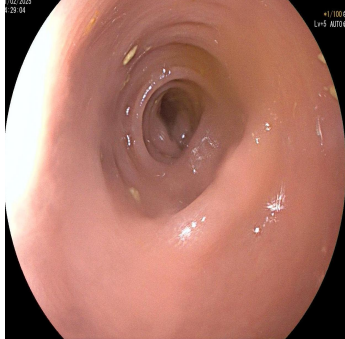

[9] Sigmoid Colon



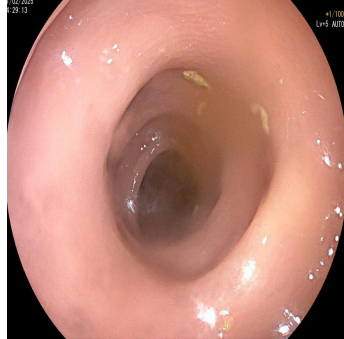

[10] Rectum



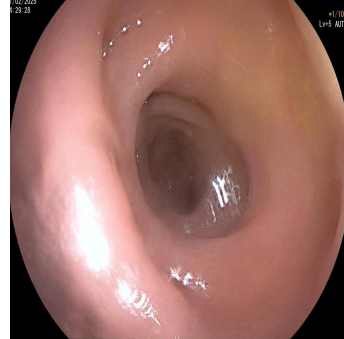

[11] Rectum

Signature_____ uw.สมรณก ลำเกาเงิน

Reported by EndoINDEX