



โรงพยาบาลศิริราช

42 ตำบล ระแงง อำเภอ ศีขรภูมิ สุรินทร์
32110 044 561 341

HN :10922_000110011

Name : นางนารี ควรดี
Age : 01-01-1970 (55 ปี)

Operation Date : 01-02-2568 10:33:09
Treatment Coverage :

AN :

Gender: Female

Location :

Equipment : medica

หน่วยส่องกล้องทางเดินอาหาร

(Digestive Endoscopy Department)

Digestive Endoscopy Report (Colonoscopy)

ENDOSCOPIST

นพ.ปิยะพันธุ์ ศุภลักษณ์

ASSISTANTS

N/A

ATTENDENT

PATIENT IN: 10:28:10

OPERATION TIME : 10:33:09 - 11:09:16 (36 Minutes)

WITHDRAWAL TIME : 11:01:36 - 11:09:16 (7 Minutes)

INSERTION TIME : 10:33:09 - 11:01:36 (28 Minutes)

PLACE :

ENDOSCOPE USED : medica SN 00000 [medica]

BRIEF HISTORY : fit test +

INDICATION : CRC screening

ANESTHESIA : TIVA

MEDICATION : N/A

PRE-DIAGNOSTIC :

BOWEL PREPARATION : Good

TECHNIQUE : None

FINDINGS:

Anal canal: small internal hemorrhoid

Rectum: Normal

Sigmoid Colon: Normal

Descending Colon: Normal

Splenic flexure: Normal

Transverse Colon: Normal

Hepatic flexure: Normal

Ascending Colon: Normal

Appendiceal Orifice: Normal

Cecum: Normal

Terminal ileum: Normal

POST-DIAGNOSTIC

I842 Internal hemorrhoids without complication

PROCEDURE

4523 Colonoscopy

COMPLICATION : None Complication

ESTIMATED BLOOD LOSS : N/A

BLOOD TRANSFUSION : N/A

PLAN : N/A



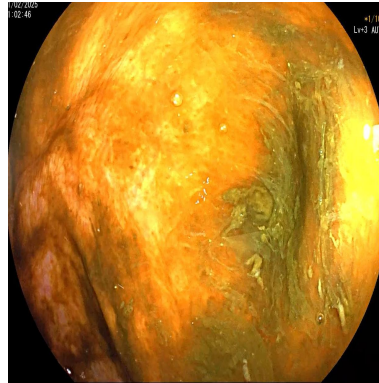

[1]Cecum



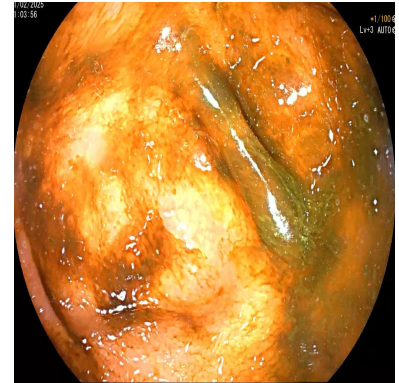

[2]Cecum



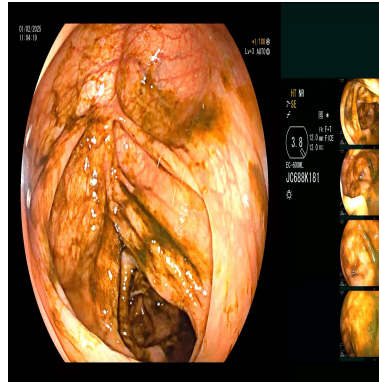

[3]Ascending Colon



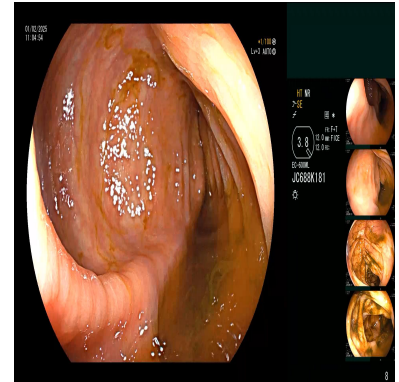

[4]



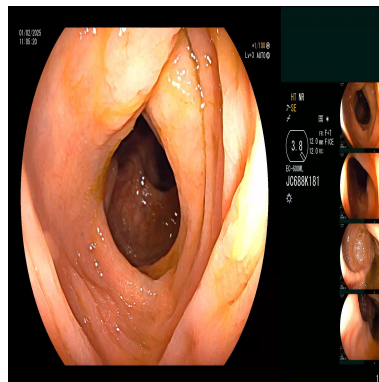

[5]Transverse Colon



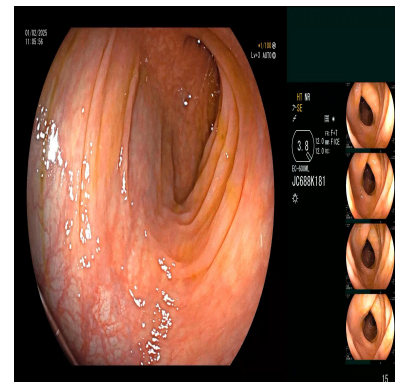

[6]Splenic flexure



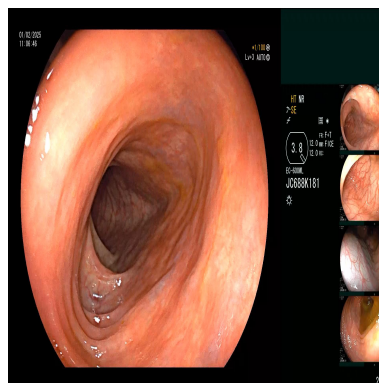

[7]



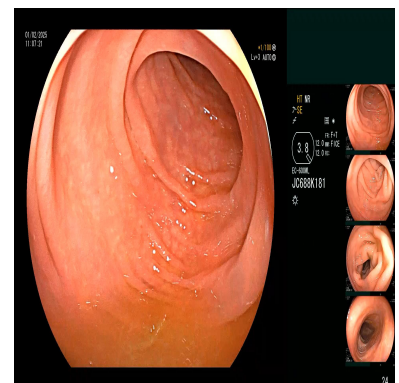

[8]Descending Colon

Signature _____ นพ.ปิยะพันธุ์ ศุภลักษณ์

Reported by EndoINDEX



โรงพยาบาลศิริราช

42 ตำบล ระแงง อำเภอ ศีขรภูมิ สุรินทร์
32110 044 561 341

HN :10922_000110011

Name : นางนารี ควรดี
Age : 01-01-1970 (55 ปี)

Operation Date : 01-02-2568 10:33:09

Treatment Coverage :

AN :

Gender: Female

Location :

Equipment : medica

หน่วยส่องกล้องทางเดินอาหาร

(Digestive Endoscopy Department)

Digestive Endoscopy Report (Colonoscopy)



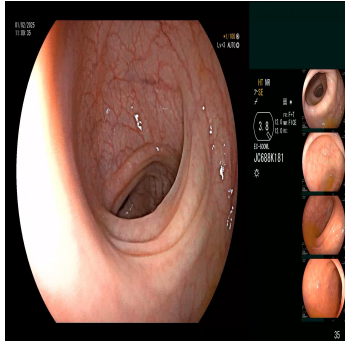

[9] Sigmoid Colon



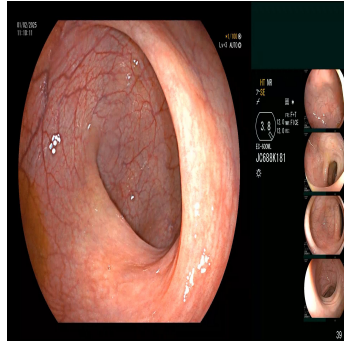

[10] Rectum



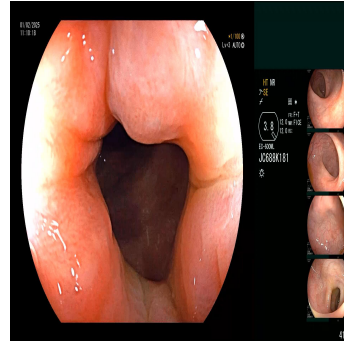

[11] Anal canal

Signature _____ นพ.ปิยะณัฐ คุภลักษณ์

Reported by EndoINDEX