



โรงพยาบาลศิริราช

42 ตำบล ระแงง อำเภอ ศีรภูมิ สุรินทร์
32110 044 561 341

HN :10922_000113899

Name : นางทองย้อย บัวบานสะพรั่ง

Age : 01-01-1963 (62 ปี)

Operation Date : 01-02-2568 10:45:05

Treatment Coverage :

AN :

Gender: Female

Location :

Equipment : medica

หน่วยส่องกล้องทางเดินอาหาร

(Digestive Endoscopy Department)

Digestive Endoscopy Report (Colonoscopy)

ENDOSCOPIST

นพ.สิขานนท์ ยืนยาว

ASSISTANTS

N/A

ATTENDENT

PATIENT IN: 10:43:32

OPERATION TIME : 10:45:05 - 11:28:19 (43 Minutes)

WITHDRAWAL TIME : - 11:28:19 (688 Minutes)

INSERTION TIME : 10:45:05 - 00000000 (645 Minutes)

PLACE :

ENDOSCOPE USED : medica SN 00000 [medica]

BRIEF HISTORY : FIT +ve

INDICATION :

ANESTHESIA : N/A

MEDICATION : N/A

PRE-DIAGNOSTIC :

BOWEL PREPARATION : None

TECHNIQUE : None

FINDINGS:

Anal canal:	Normal
Rectum:	Normal
Sigmoid Colon:	Normal
Descending Colon:	Normal
Splenic flexure:	Normal
Transverse Colon:	Normal
Hepatic flexure:	Normal
Ascending Colon:	Normal
Appendiceal Orifice:	Normal
Cecum:	Normal
Terminal ileum:	Normal

POST-DIAGNOSTIC

PROCEDURE

4523 Colonoscopy

COMPLICATION : None Complication

ESTIMATED BLOOD LOSS : N/A

BLOOD TRANSFUSION : N/A

PLAN : N/A



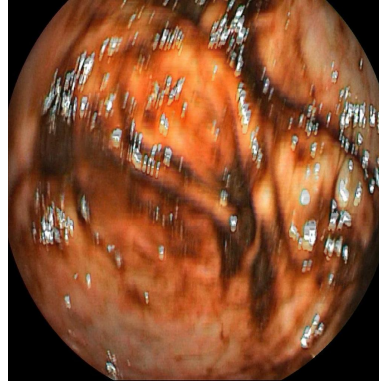

[1]Cecum



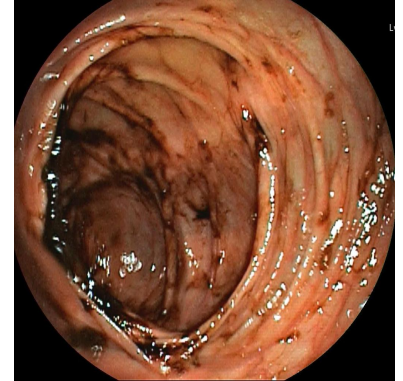

[2]Ascending Colon



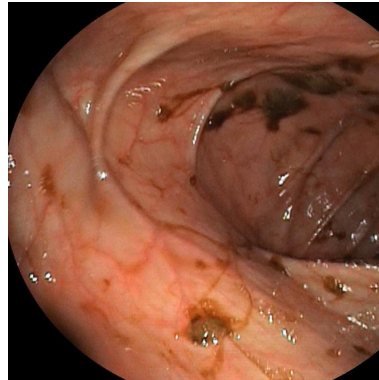

[3]Hepatic flexure



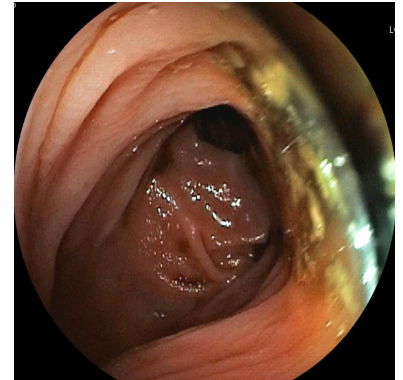

[4]Transverse Colon



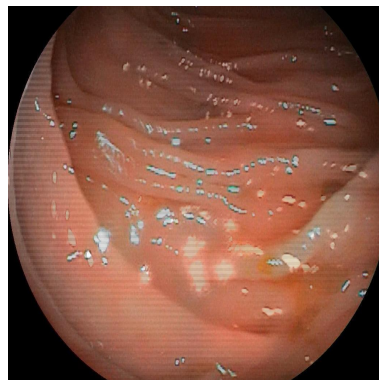

[5]Splenic flexure



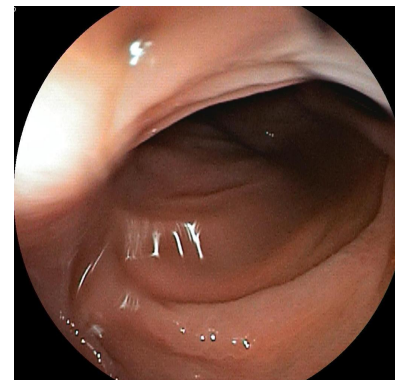

[6]Descending Colon



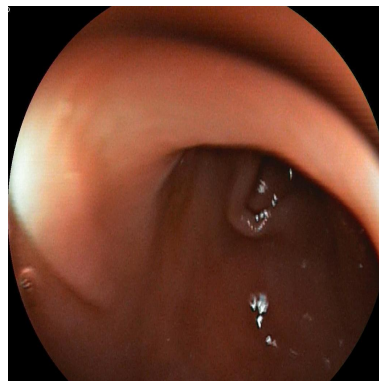

[7]Sigmoid Colon



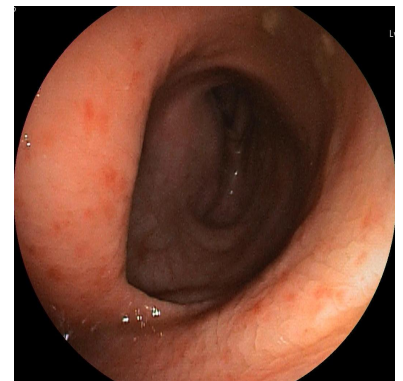

[8]Rectum

Signature _____ นพ.สิขานนท์ ยืนยาว

Reported by EndoINDEX