โรงพยาบาลศีขรภูมิ
42 ตำบล ระแงง อำเภอ ศีขรภูมิ สุรินทร์
32110 044 561 341

HN :10922_000115370
Name : นางทองหลุ่น เสาวัน
Age : 01-01-1970 (55 ปี)
Operation Date : 01-02-2568 09:37:41
Treatment Coverage :

AN :
Gender: Female
Location :
Equipment : medica

หน่วยส่องกล้องทางเดินอาหาร
(Digestive Endoscopy Department)
Digestive Endoscopy Report (Colonoscopy)

ENDOSCOPIST
endocapture

ASSISTANTS
N/A

ATTENDENT

PATIENT IN: 09:37:41
OPERATION TIME : 09:37:41 - 09:47:44 (10 Minutes)
WITHDRAWAL TIME : - 09:47:44 (587 Minutes)
INSERTION TIME : 09:37:41 - 00000000 (577 Minutes)
PLACE :
ENDOSCOPE USED : medica SN 00000 [medica]
BRIEF HISTORY : fit test pos
INDICATION : CRC screening
ANESTHESIA : TIVA
MEDICATION : N/A
PRE-DIAGNOSTIC :
BOWEL PREPARATION : Good
TECHNIQUE : None
FINDINGS:

Anal canal:	Normal
Rectum:	proctitis
Sigmoid Colon:	Normal
Descending Colon:	Normal
Splenic flexure:	Normal
Transverse Colon:	Normal
Hepatic flexure:	Normal
Ascending Colon:	Normal
Appendiceal Orifice:	Normal
Cecum:	Normal
Terminal ileum:	Normal

POST-DIAGNOSTIC
Proctitis
PROCEDURE
COMPLICATION : None Complication
ESTIMATED BLOOD LOSS : N/A
BLOOD TRANSFUSION : N/A
PLAN : N/A

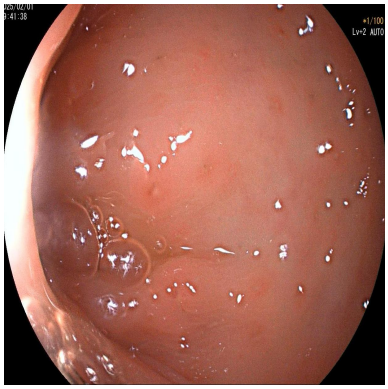
[1]

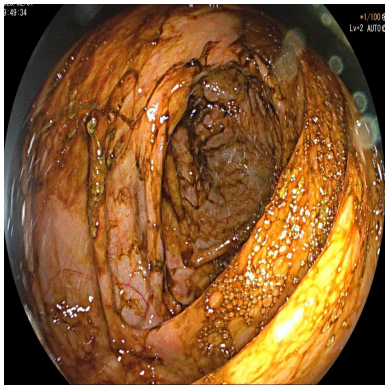
[2]

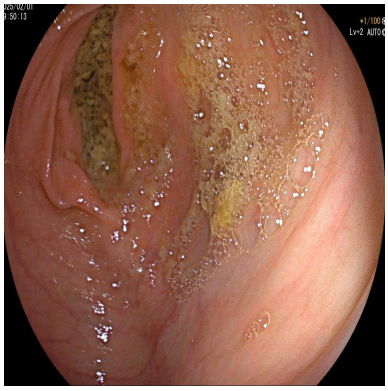
[3]

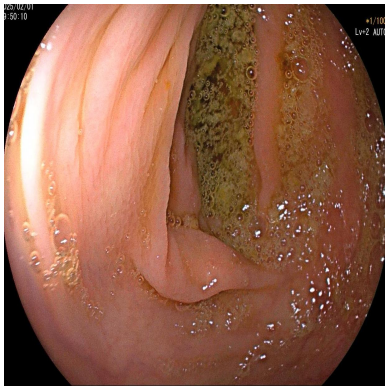
[4]

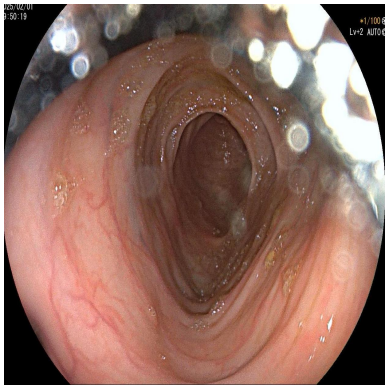
[5]

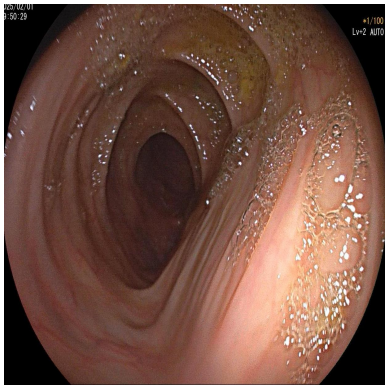
[6]

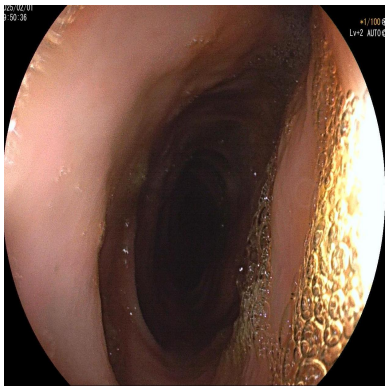
[7]

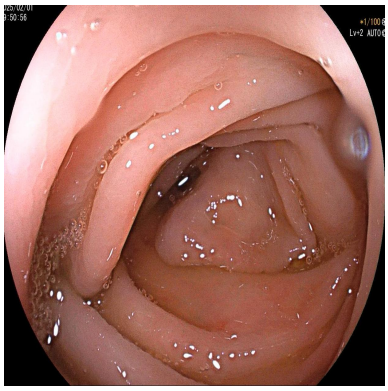
[8]

Signature_____ endocapture

Reported by EndoINDEX

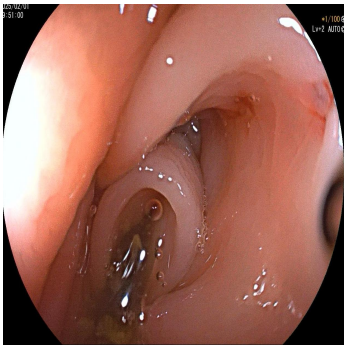

[9]

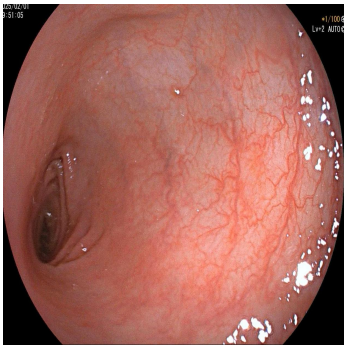

[10]

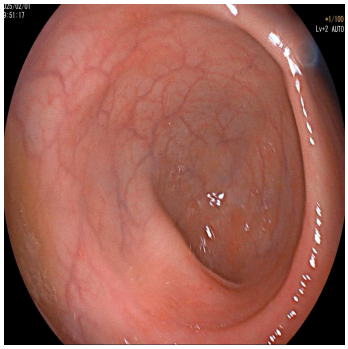

[11]

[12]