



โรงพยาบาลศิริราช

42 ตำบล ระแงง อำเภอ ศิรภูมิ สุรินทร์
32110 044 561 341

HN :10922_000117890

Name : นางสว่างศรี หุ่นทอง

Age : 01-01-2025 (0 ปี)

Operation Date : 31-01-2568 15:05:30

Treatment Coverage :

AN :

Gender: Female

Location :

Equipment : medica

หน่วยส่องกล้องทางเดินอาหาร

(Digestive Endoscopy Department)

Digestive Endoscopy Report (Colonoscopy)

ENDOSCOPIST

ASSISTANTS

ATTENDENT

พญ.พิชชา เหลืองเจริญทิพย์ N/A

PATIENT IN: 15:04:24

OPERATION TIME : 15:05:30 - 15:41:37 (36 Minutes)

WITHDRAWAL TIME : - 15:41:37 (941 Minutes)

INSERTION TIME : 15:05:30 - 00000000 (905 Minutes)

PLACE :

ENDOSCOPE USED : medica SN 00000 [medica]

BRIEF HISTORY : CRC screening

INDICATION : CRC screening

ANESTHESIA : IV sedation

MEDICATION : N/A

PRE-DIAGNOSTIC : None

BOWEL PREPARATION : Good

TECHNIQUE : None

FINDINGS:

Anal canal: Normal

Rectum: Normal

Sigmoid Colon: Polyp at 15 cm from AV
s/p polypectomy with clippingx1

Descending Colon: Normal

Splenic flexure: Normal

Transverse Colon: Normal

Hepatic flexure: Normal

Ascending Colon: Normal

Appendiceal Orifice: Normal

Cecum: Normal

Terminal ileum: Normal

POST-DIAGNOSTIC

K635 Colonic polyp

PROCEDURE

4523 Colonoscopy

4542 Polypectomy

Hemoclip 1 pcs.

SPECIMEN : polyp Bottle

COMPLICATION : None Complication

ESTIMATED BLOOD LOSS : N/A

BLOOD TRANSFUSION : N/A

PLAN : N/A



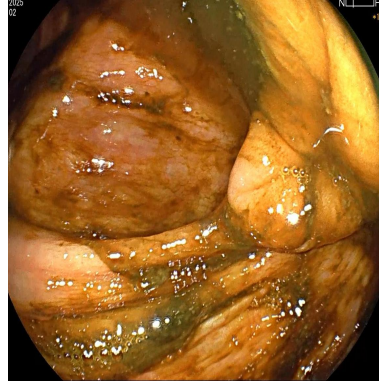

[1]Cecum



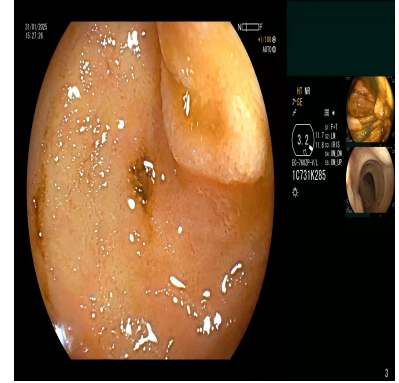

[2]Terminal ileum



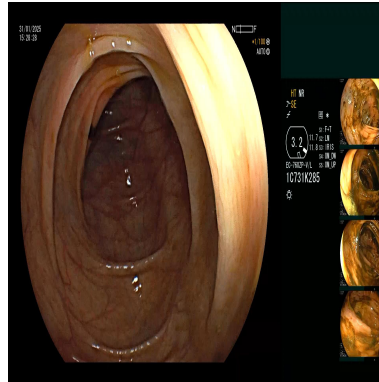

[3]Ascending Colon



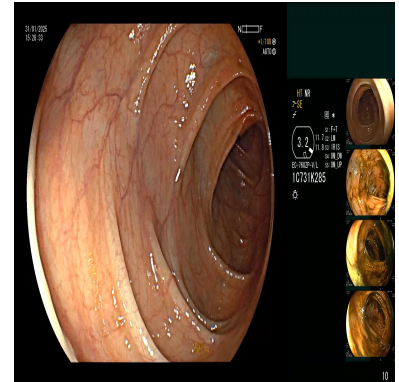

[4]Descending Colon



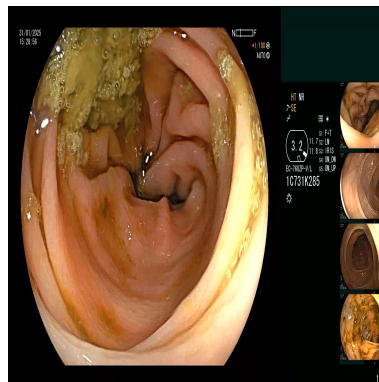

[5]Sigmoid Colon



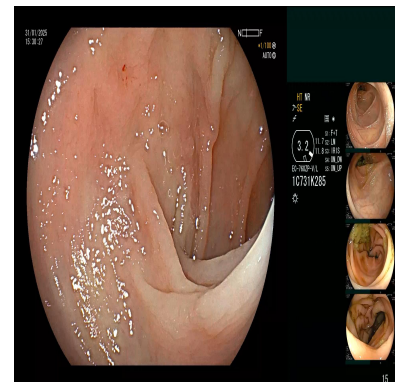

[6]Sigmoid Colon



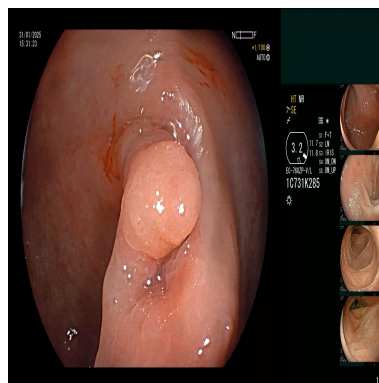

[7]Sigmoid Colon



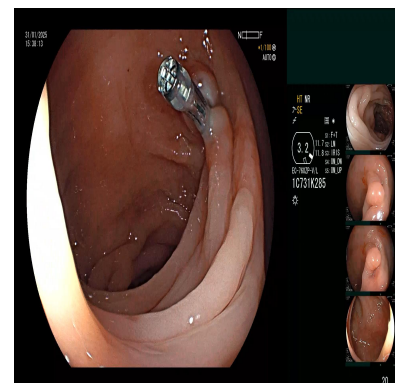

[8]Sigmoid Colon

Signature _____ พญ.พิชชา เหลืองเจริญทิพย์

Reported by EndoINDEX