



โรงพยาบาลศิริราช

42 ตำบล ระแงง อำเภอ ศิขรภูมิ สุรินทร์  
32110 044 561 341

HN :10922\_000123914

Name : นายประเสริฐ หล่อทอง

Age : 01-01-2025 ( 0 ปี )

Operation Date : 31-01-2568 14:53:56

Treatment Coverage :

AN :

Gender: Male

Location :

Equipment : medica

หน่วยส่องกล้องทางเดินอาหาร

(Digestive Endoscopy Department)

Digestive Endoscopy Report (Colonoscopy)

#### ENDOSCOPIST

พว.พัชร ฮ่อรินทร์

#### ASSISTANTS

N/A

#### ATTENDENT

PATIENT IN: 14:50:49

OPERATION TIME : 14:53:56 - 14:58:53 ( 4 Minutes )

WITHDRAWAL TIME : - 14:58:53 (898 Minutes)

INSERTION TIME : 14:53:56 - 00000000 ( 893 Minutes )

PLACE :

ENDOSCOPE USED : medica SN 00000 [medica]

BRIEF HISTORY :

INDICATION : CRC screening

Fit Positive

ANESTHESIA : N/A

MEDICATION : N/A

BOWEL PREPARATION : None

TECHNIQUE : None

FINDINGS:

Anal canal:

Normal

Rectum:

Normal

Sigmoid Colon:

Normal

Descending Colon:

Normal

Splenic flexure:

Normal

Transverse Colon:

Normal

Hepatic flexure:

Normal

Ascending Colon:

Normal

Appendiceal Orifice:

Normal

Cecum:

Normal

Terminal ileum:

N/A

POST-DIAGNOSTIC

Normal Colonoscopy

PROCEDURE

4523 Colonoscopy

COMPLICATION : None Complication

ESTIMATED BLOOD LOSS : N/A

BLOOD TRANSFUSION : N/A

PLAN : N/A



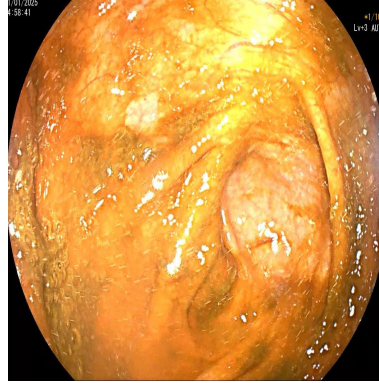

[1]



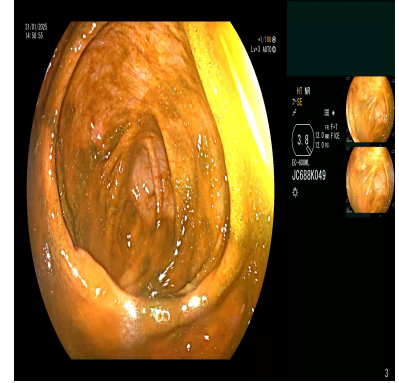

[2]



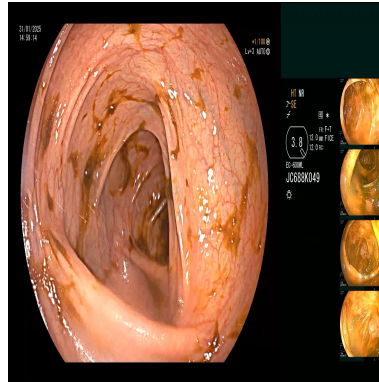

[3]



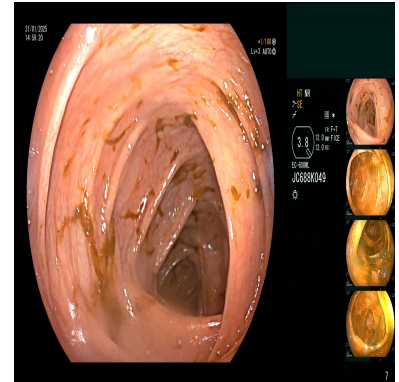

[4]



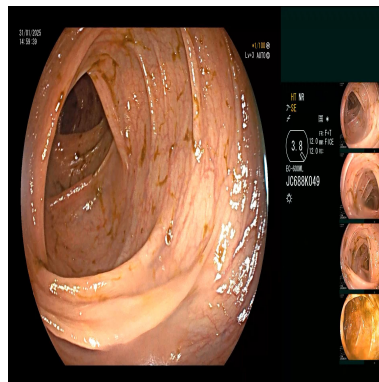

[5]



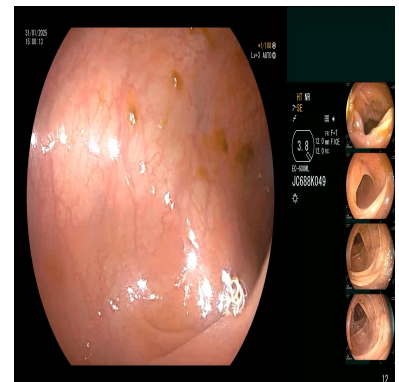

[6]



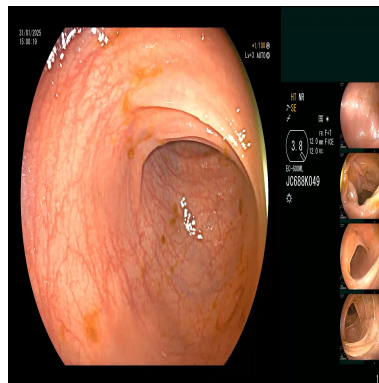

[7]



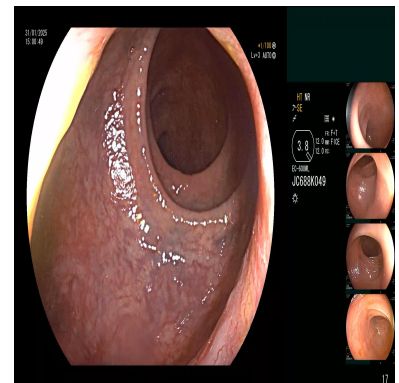

[8]

Signature

พว.พัชร ฮ่อรินทร์

Reported by EndoINDEX