



โรงพยาบาลศิริราช

42 ตำบล ระแงง อำเภอ ศีขรภูมิ สุรินทร์
32110 044 561 341

HN :10922_000129281

Name : นายคำภีร์ สีสม

Age : 01-01-1982 (43 ปี)

Operation Date : 01-02-2568 09:41:09

Treatment Coverage :

AN :

Gender: Male

Location :

Equipment : medica

หน่วยส่องกล้องทางเดินอาหาร

(Digestive Endoscopy Department)

Digestive Endoscopy Report (Colonoscopy)

ENDOSCOPIST

นพ.ปิยะพันธุ์ ศุภลักษณ์

ASSISTANTS

N/A

ATTENDENT

PATIENT IN: 09:40:51

OPERATION TIME : 09:41:09 - 09:56:46 (15 Minutes)

WITHDRAWAL TIME : 09:47:44 - 09:56:46 (9 Minutes)

INSERTION TIME : 09:41:09 - 09:47:44 (6 Minutes)

PLACE :

ENDOSCOPE USED : medica SN 00000 [medica]

BRIEF HISTORY : FIT tset +

INDICATION : CRC screening

ANESTHESIA : TIVA

MEDICATION : N/A

PRE-DIAGNOSTIC : None

BOWEL PREPARATION : Fair

TECHNIQUE : None

FINDINGS:

Anal canal: Normal

Rectum: Normal

Sigmoid Colon: Normal

Descending Colon: Normal

Splenic flexure: Normal

Transverse Colon: Normal

Hepatic flexure: Normal

Ascending Colon: Normal

Appendiceal Orifice: Normal

Cecum: small sessile polyp size 3 mm JNET 1

Terminal ileum: Normal

POST-DIAGNOSTIC

K635 Colonic polyp

PROCEDURE

4523 Colonoscopy

4542 Polypectomy

SPECIMEN : polyp 1 Bottle

COMPLICATION : None Complication

ESTIMATED BLOOD LOSS : N/A

BLOOD TRANSFUSION : N/A

PLAN : N/A



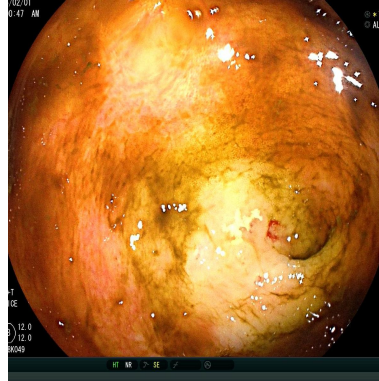

[1]Cecum



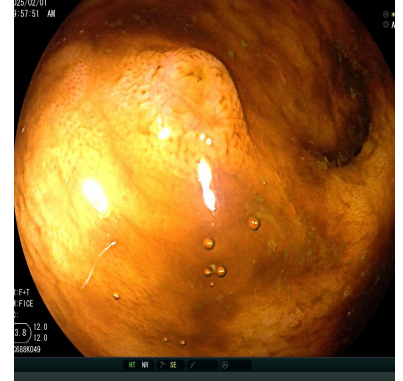

[2]Cecum



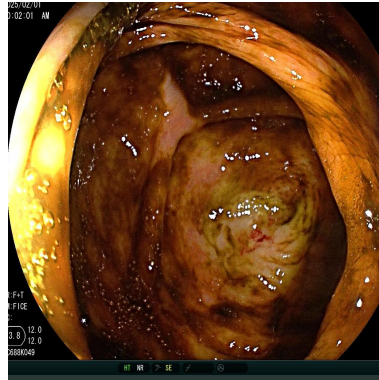

[3]Ascending Colon



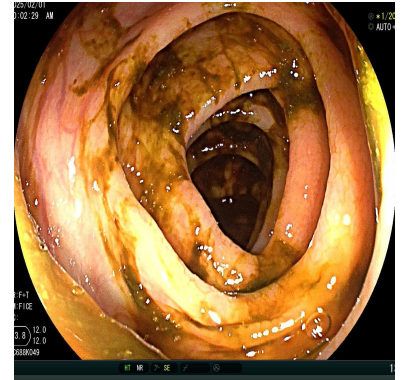

[4]Hepatic flexure



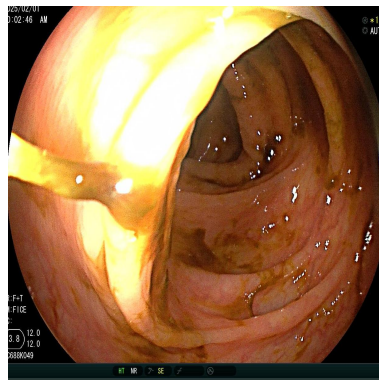

[5]Transverse Colon



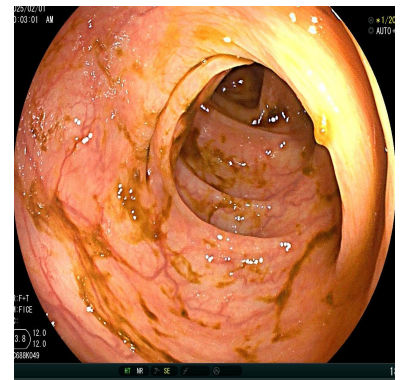

[6]Transverse Colon



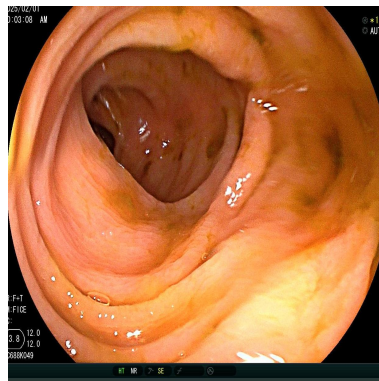

[7]Transverse Colon



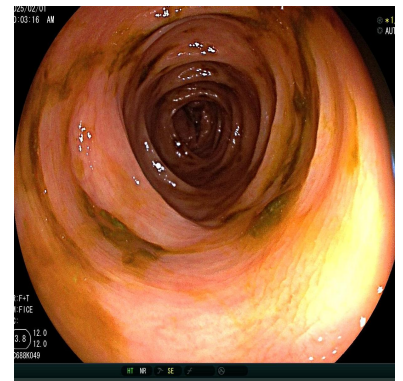

[8]

Signature

นพ.ปิยะพันธุ์ ศุภลักษณ์

Reported by EndoINDEX



โรงพยาบาลศิริภูมิ

42 ตำบล ระแงง อำเภอ ศิรภูมิ สุรินทร์
32110 044 561 341

HN :10922_000129281

Name : นายคำภีร์ สีสม
Age : 01-01-1982 (43 ปี)

Operation Date : 01-02-2568 09:41:09
Treatment Coverage :

AN :

Gender: Male

Location :

Equipment : medica

หน่วยส่องกล้องทางเดินอาหาร

(Digestive Endoscopy Department)

Digestive Endoscopy Report (Colonoscopy)



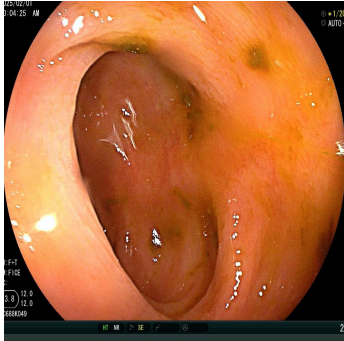

[9] Splenic flexure



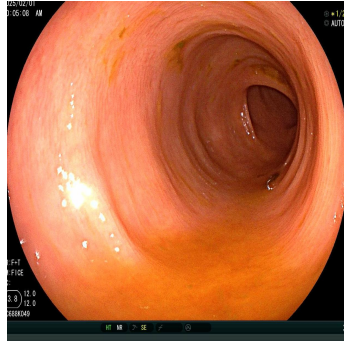

[10] Descending Colon



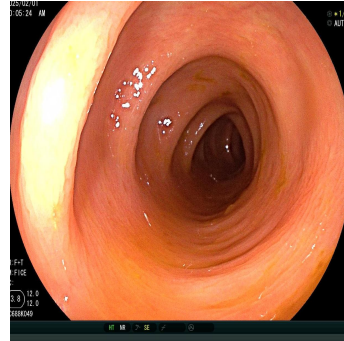

[11] Descending Colon



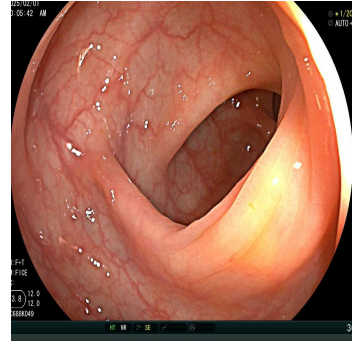

[12] Sigmoid Colon



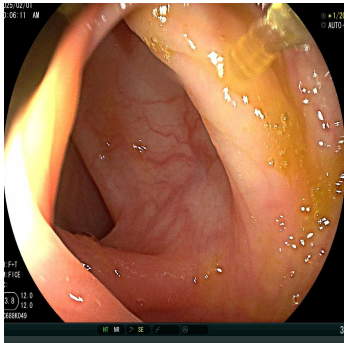

[13] Sigmoid Colon



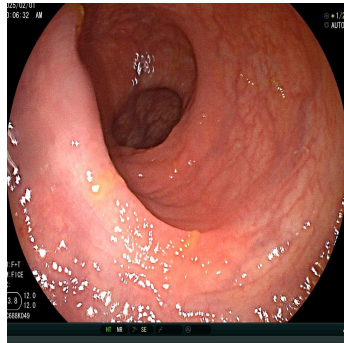

[14] Rectum



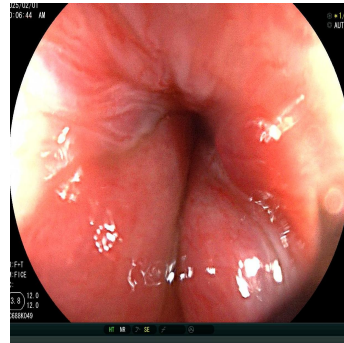

[15] Anal canal

Signature

พ.บิษณุ ฤกษ์ลักษณ์

Reported by EndoINDEX