



โรงพยาบาลศิริราช

42 ตำบล ระแงง อำเภอ ศีขรภูมิ สุรินทร์  
32110 044 561 341

HN :10922\_000135112

Name : นางสุภัท จิตรเจริญ

Age : 01-01-1974 ( 51 ปี )

Operation Date : 01-02-2568 14:13:23

Treatment Coverage :

AN :

Gender: Female

Location :

Equipment : medica

หน่วยส่องกล้องทางเดินอาหาร

(Digestive Endoscopy Department)

Digestive Endoscopy Report (Colonoscopy)

#### ENDOSCOPIST

นพ.ปิยะพันธุ์ ศุภลักษณ์

#### ASSISTANTS

N/A

#### ATTENDENT

PATIENT IN: 14:11:07

OPERATION TIME : 14:13:23 - 14:28:02 ( 14 Minutes )

WITHDRAWAL TIME : 14:25:54 - 14:28:02 ( 2 Minutes )

INSERTION TIME : 14:13:23 - 14:25:54 ( 12 Minutes )

PLACE : Station02

ENDOSCOPE USED : medica SN 00000 [medica]

BRIEF HISTORY : fit test +

INDICATION : CRC screening

ANESTHESIA : TIVA

MEDICATION : N/A

PRE-DIAGNOSTIC :

BOWEL PREPARATION : Excellent

TECHNIQUE : None

#### FINDINGS:

|                      |        |
|----------------------|--------|
| Anal canal:          | Normal |
| Rectum:              | Normal |
| Sigmoid Colon:       | Normal |
| Descending Colon:    | Normal |
| Splenic flexure:     | Normal |
| Transverse Colon:    | Normal |
| Hepatic flexure:     | Normal |
| Ascending Colon:     | Normal |
| Appendiceal Orifice: | Normal |
| Cecum:               | Normal |
| Terminal ileum:      | Normal |

#### POST-DIAGNOSTIC

Normal Colonoscopy

#### PROCEDURE

4523 Colonoscopy

COMPLICATION : None Complication

ESTIMATED BLOOD LOSS : N/A

BLOOD TRANSFUSION : N/A

PLAN : N/A



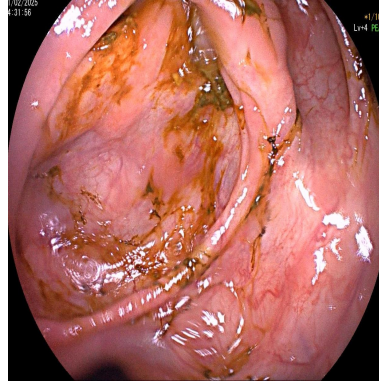

[1]Cecum



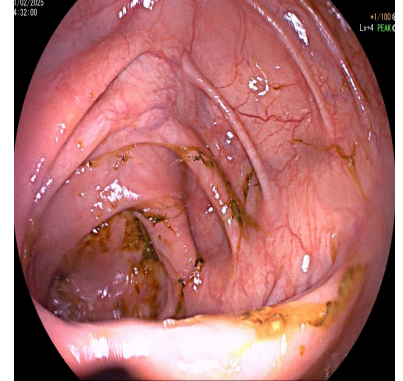

[2]Ascending Colon



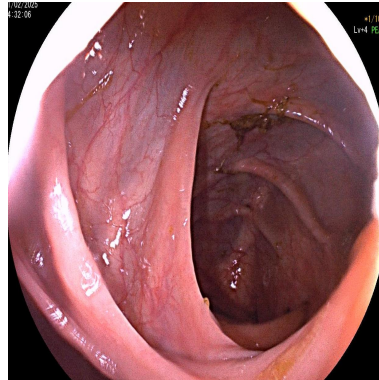

[3]Hepatic flexure



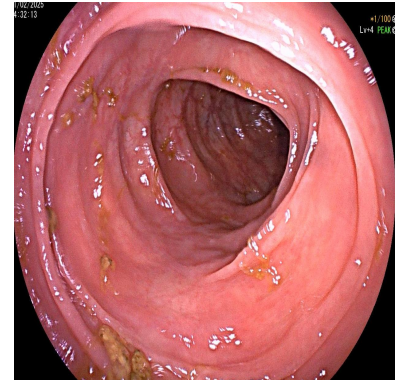

[4]Transverse Colon



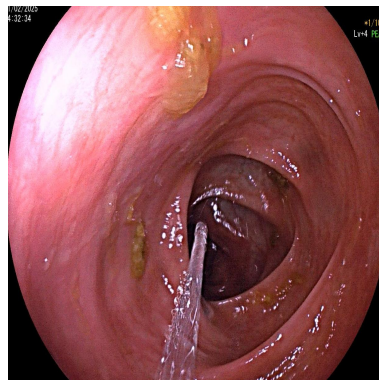

[5]Splenic flexure



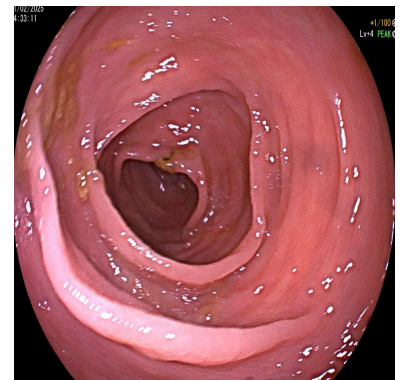

[6]Descending Colon



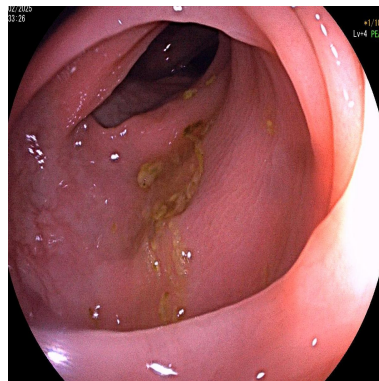

[7]Sigmoid Colon



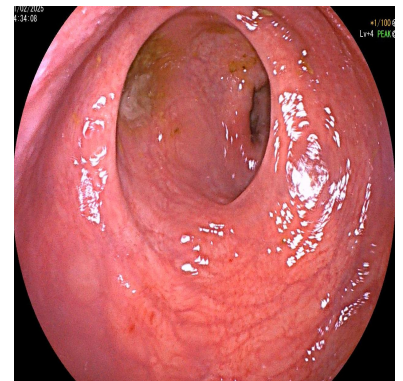

[8]Rectum

Signature

นพ.ปิยะพันธุ์ ศุภลักษณ์

Reported by EndoINDEX



โรงพยาบาลศิริราช

42 ตำบล ระแงง อำเภอ ศีขรภูมิ สุรินทร์  
32110 044 561 341

HN :10922\_000135112

Name : นางสุกั จิตรเจริญ

Age : 01-01-1974 ( 51 ปี )

Operation Date : 01-02-2568 14:13:23

Treatment Coverage :

AN :

Gender: Female

Location :

Equipment : medica

หน่วยส่องกล้องทางเดินอาหาร

(Digestive Endoscopy Department)

Digestive Endoscopy Report (Colonoscopy)



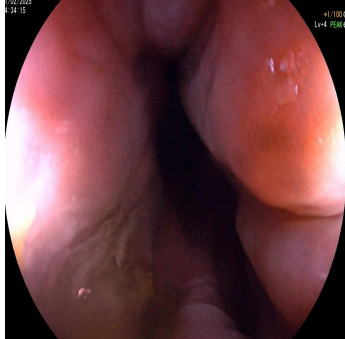

[9] Anal canal

Signature

พ.บิษณุ ศุภลักษณ์

Reported by EndoINDEX