



โรงพยาบาลศิริราช

42 ตำบล ระแงง อำเภอ ศีรภูมิ สุรินทร์
32110 044 561 341

HN :10922_000152691

Name : นายบุญทัน คำเยี่ยม

Age : 01-01-1973 (52 ปี)

Operation Date : 01-02-2568 10:50:15

Treatment Coverage :

AN :

Gender: Male

Location :

Equipment : medica

หน่วยส่องกล้องทางเดินอาหาร

(Digestive Endoscopy Department)

Digestive Endoscopy Report (Colonoscopy)

ENDOSCOPIST

นพ.พิรพงษ์ อินทร์เลา

ASSISTANTS

N/A

ATTENDENT

PATIENT IN: 10:48:35

OPERATION TIME : 10:50:15 - 11:16:08 (25 Minutes)

WITHDRAWAL TIME : 10:58:34 - 11:16:08 (17 Minutes)

INSERTION TIME : 10:50:15 - 10:58:34 (8 Minutes)

PLACE : Station02

ENDOSCOPE USED : medica SN 00000 [medica]

BRIEF HISTORY : fit +

INDICATION : CRC screening

ANESTHESIA : N/A

MEDICATION : N/A

PRE-DIAGNOSTIC : fit +

BOWEL PREPARATION : Poor

TECHNIQUE : None

FINDINGS:

Anal canal:

Normal

Rectum:

Normal

Sigmoid Colon:

pedunculated polyp 1.5 cm stalk 5 mm polypectomy hemoclip *2
sessile polyp 5 mm polypectomy * hemoclip *1

Descending Colon:

Splenic flexure:

Normal

Transverse Colon:

Normal

Hepatic flexure:

Normal

Ascending Colon:

Normal

Appendiceal Orifice:

Normal

Cecum:

Normal

Terminal ileum:

N/A

POST-DIAGNOSTIC

PROCEDURE

4542 Polypectomy

Hemoclip 3 pcs.

COMPLICATION : None Complication

ESTIMATED BLOOD LOSS : N/A

BLOOD TRANSFUSION : N/A

PLAN : N/A



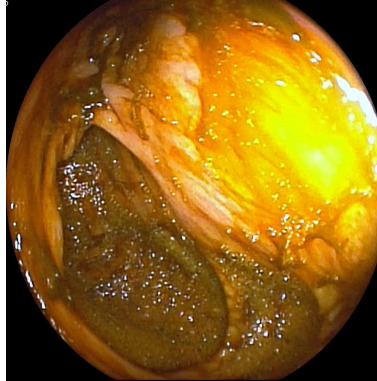

[1]Cecum



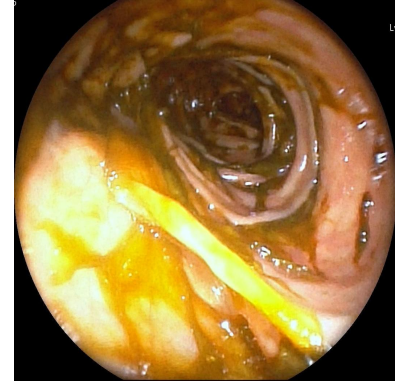

[2]Ascending Colon



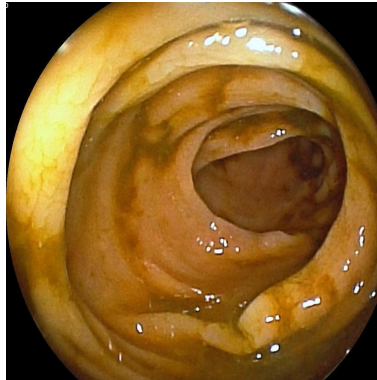

[3]Transverse Colon



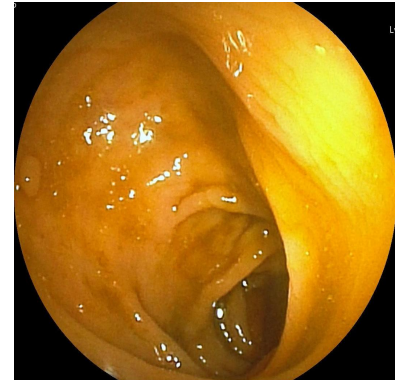

[4]Sigmoid Colon
35 cm from AV



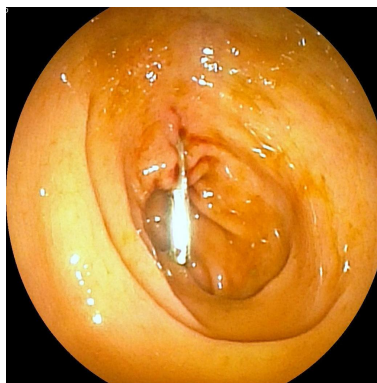

[5]Sigmoid Colon
35 cm from AV post polypectomy



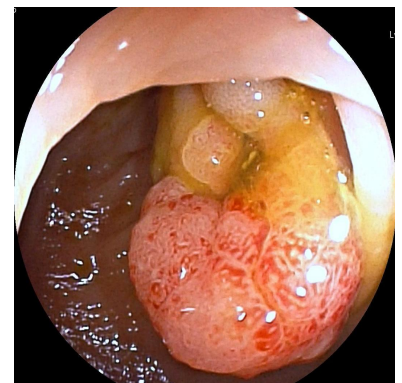

[6]Rectum
12 cm from AV



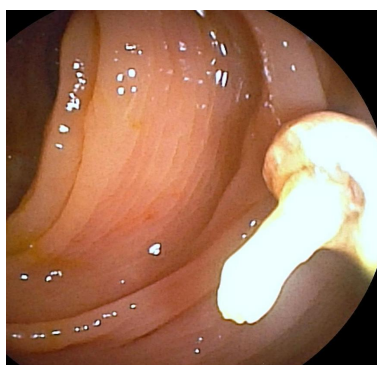

นพ.พิรพงษ์ อินทร์เลา
15 cm from AV post polypectomy



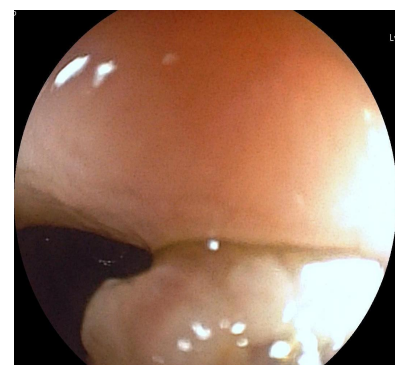

Reported by EndoINDEX

Signature