



โรงพยาบาลศิริราช

42 ตำบล ระแงง อำเภอ ศีขรภูมิ สุรินทร์
32110 044 561 341

HN :10922_000165877

Name : นางนภภรณ์ นพเก้า

Age : 01-01-1966 (59 ปี)

Operation Date : 01-02-2568 13:43:30

Treatment Coverage :

AN :

Gender: Female

Location :

Equipment : medica

หน่วยส่องกล้องทางเดินอาหาร

(Digestive Endoscopy Department)

Digestive Endoscopy Report (Colonoscopy)

ENDOSCOPIST

ASSISTANTS

ATTENDENT

พญ.พีชชา เหลืองเจริญทิพย์ N/A

PATIENT IN: 13:43:03

OPERATION TIME : 13:43:30 - 13:53:48 (10 Minutes)

WITHDRAWAL TIME : 13:52:01 - 13:53:48 (1 Minutes)

INSERTION TIME : 13:43:30 - 13:52:01 (8 Minutes)

PLACE :

ENDOSCOPE USED : medica SN 00000 [medica]

BRIEF HISTORY : CRC screening

INDICATION : CRC screening

ANESTHESIA : IV sedation

MEDICATION : N/A

PRE-DIAGNOSTIC :

BOWEL PREPARATION : Good

TECHNIQUE : None

FINDINGS:

Anal canal:

Normal

Rectum:

Normal

Sigmoid Colon:

Normal

Descending Colon:

Normal

Splenic flexure:

Normal

Transverse Colon:

Normal

Hepatic flexure:

Normal

Ascending Colon:

Normal

Appendiceal Orifice:

Normal

Cecum:

Normal

Terminal ileum:

N/A

POST-DIAGNOSTIC

Normal Colonoscopy

PROCEDURE

4523 Colonoscopy

COMPLICATION : None Complication

ESTIMATED BLOOD LOSS : N/A

BLOOD TRANSFUSION : N/A

PLAN : N/A



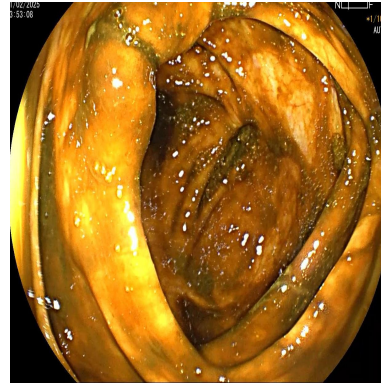

[1]Cecum



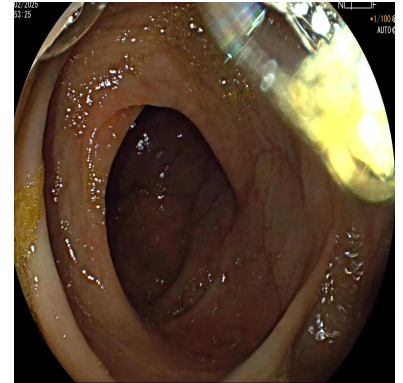

[2]Ascending Colon



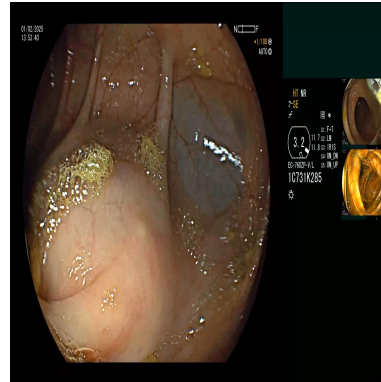

[3]Hepatic flexure



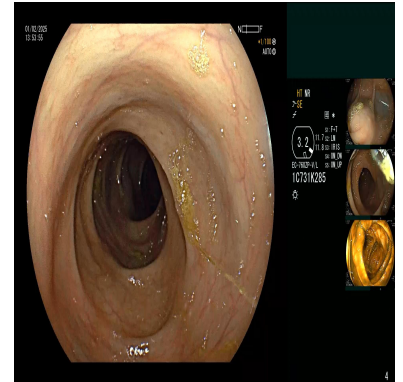

[4]Transverse Colon



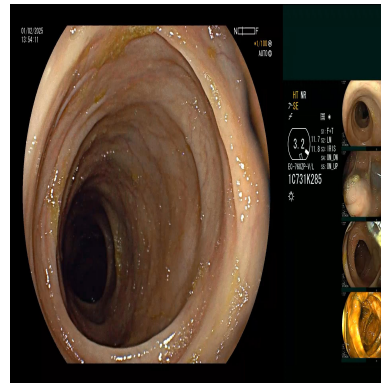

[5]Descending Colon



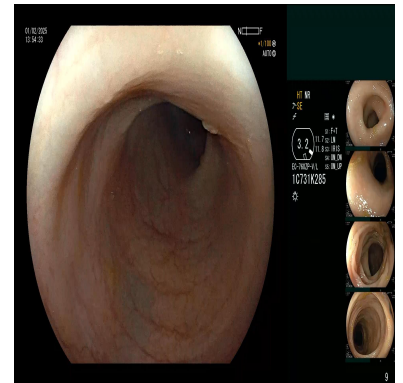

[6]Sigmoid Colon



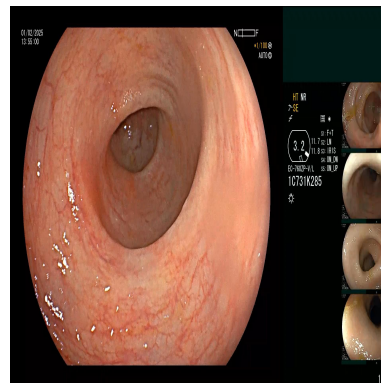

[7]Rectum

Signature

พญ.พีชชา เหลืองเจริญทิพย์

Reported by EndoINDEX