



โรงพยาบาลศิริราช

42 ตำบล ระแงง อำเภอ ศีขรภูมิ สุรินทร์
32110 044 561 341

HN :10922_000174301

Name : นางดวงใจ อ่อนแก้ว

Age : 01-01-2025 (0 ปี)

Operation Date : 31-01-2568 15:16:06

Treatment Coverage :

AN :

Gender: Female

Location :

Equipment : medica

หน่วยส่องกล้องทางเดินอาหาร

(Digestive Endoscopy Department)

Digestive Endoscopy Report (Colonoscopy)

ENDOSCOPIST

ASSISTANTS

ATTENDENT

พญ.พิชชา เหลืองเจริญทิพย์ N/A

PATIENT IN: 15:15:41

OPERATION TIME : 15:16:06 - 15:37:44 (21 Minutes)

WITHDRAWAL TIME : - 15:37:44 (937 Minutes)

INSERTION TIME : 15:16:06 - 00000000 (916 Minutes)

PLACE :

ENDOSCOPE USED : medica SN 00000 [medica]

BRIEF HISTORY : CRC screening

INDICATION : CRC screening

ANESTHESIA : IV sedation

MEDICATION : N/A

PRE-DIAGNOSTIC :

BOWEL PREPARATION : Good

TECHNIQUE : None

FINDINGS:

Anal canal:	Normal
Rectum:	Normal
Sigmoid Colon:	Normal
Descending Colon:	Normal
Splenic flexure:	Normal
Transverse Colon:	Normal
Hepatic flexure:	Normal
Ascending Colon:	Normal
Appendiceal Orifice:	Normal
Cecum:	Normal
Terminal ileum:	-

POST-DIAGNOSTIC

Normal Colonoscopy

PROCEDURE

4523 Colonoscopy

COMPLICATION : None Complication

ESTIMATED BLOOD LOSS : N/A

BLOOD TRANSFUSION : N/A

PLAN : N/A



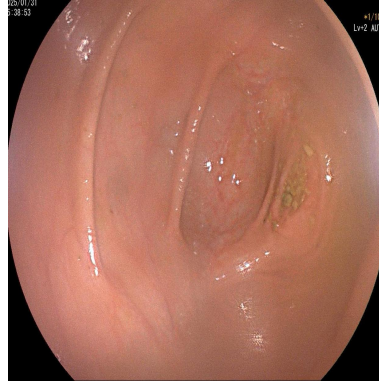

[1]Cecum



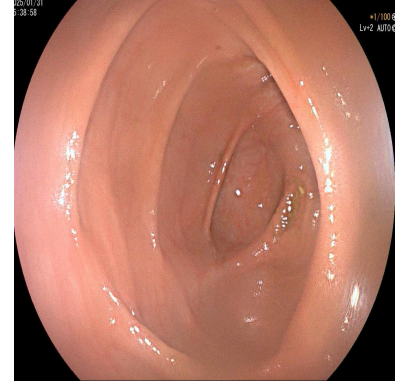

[2]Ascending Colon



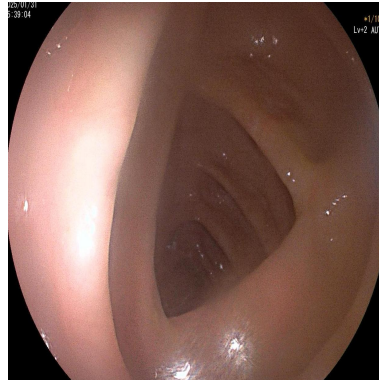

[3]Transverse Colon



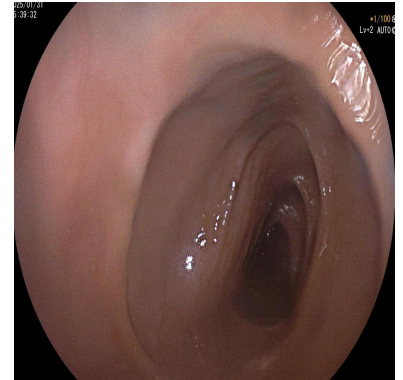

[4]Transverse Colon



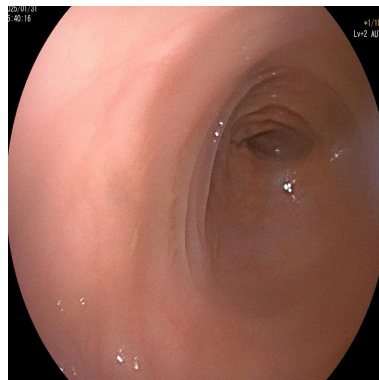

[5]Splenic flexure



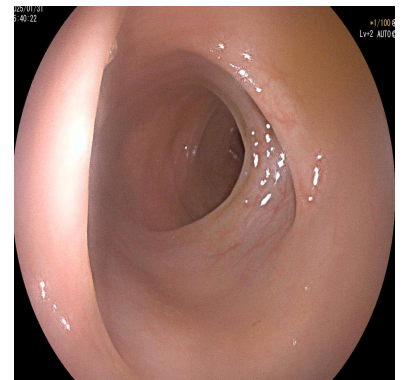

[6]Descending Colon



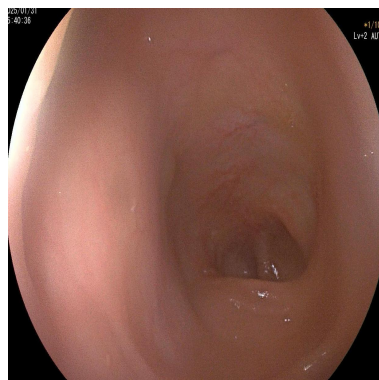

[7]Sigmoid Colon



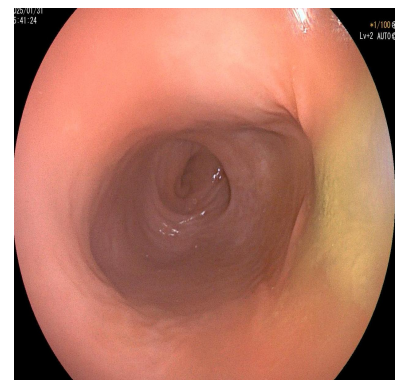

[8]Rectum

Signature _____ พญ.พิชชา เหลืองเจริญทิพย์

Reported by EndoINDEX