



โรงพยาบาลศิริราช

42 ตำบล ระแงง อำเภอ ศิขรภูมิ สุรินทร์
32110 044 561 341

HN :10922_000174402

Name : นายไชยยงค์ พรทวีรัตน์

Age : 01-01-1971 (54 ปี)

Operation Date : 01-02-2568 14:55:22

Treatment Coverage :

AN :

Gender: Male

Location :

Equipment : medica

หน่วยส่องกล้องทางเดินอาหาร

(Digestive Endoscopy Department)

Digestive Endoscopy Report (Colonoscopy)

ENDOSCOPIST

นพ.รณรณก สำเภาเงิน

ASSISTANTS

N/A

ATTENDENT

PATIENT IN: 14:54:05

OPERATION TIME : 14:55:22 - 15:19:44 (24 Minutes)

WITHDRAWAL TIME : 15:14:41 - 15:19:44 (5 Minutes)

INSERTION TIME : 14:55:22 - 15:14:41 (19 Minutes)

PLACE :

ENDOSCOPE USED : medica SN 00000 [medica]

BRIEF HISTORY : CRC screening bowel habit change

INDICATION : Bowel Habit Change

ANESTHESIA : TIVA

MEDICATION : N/A

PRE-DIAGNOSTIC : None

BOWEL PREPARATION : Fair

TECHNIQUE : None

FINDINGS:

Anal canal: Normal

Rectum: Normal

Sigmoid Colon: Normal

Descending Colon: Normal

Splenic flexure: Normal

Transverse Colon: Normal

Hepatic flexure: Seen erythematous mucosa with contact bleeding

Ascending Colon: Seen erythematous mucosa with contact bleeding

Appendiceal Orifice: Normal

Cecum: Normal

Terminal ileum: Normal

POST-DIAGNOSTIC

K529 Colitis

PROCEDURE

4523 Colonoscopy

COMPLICATION : No Immediate Complication

ESTIMATED BLOOD LOSS : N/A

BLOOD TRANSFUSION : N/A

PLAN : N/A



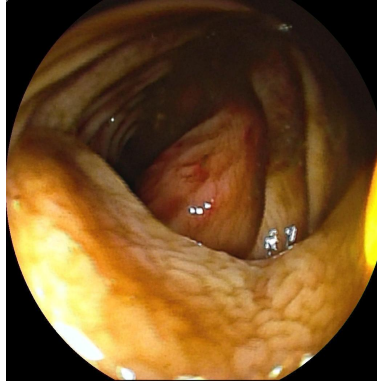

[1]



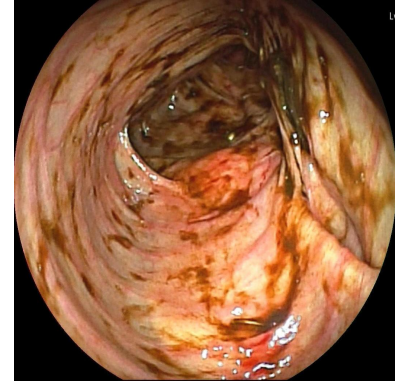

[2]



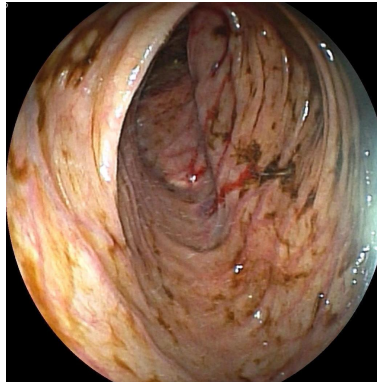

[3]



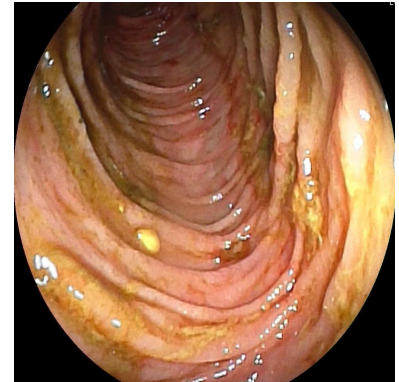

[4]



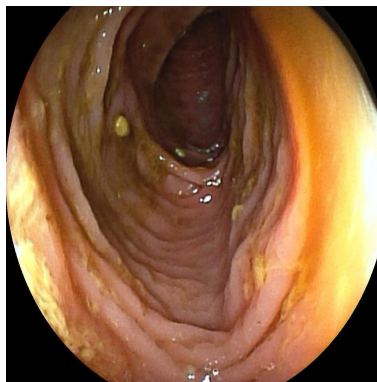

[5]



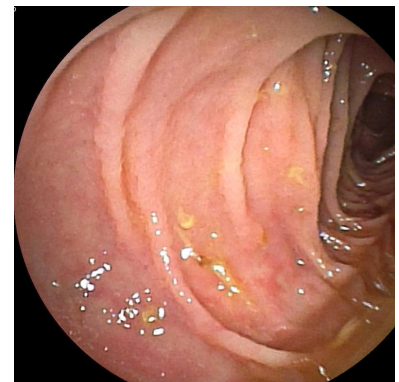

[6]



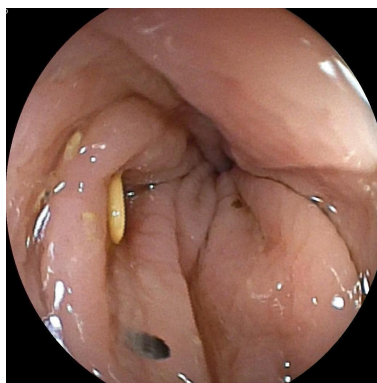

[7]



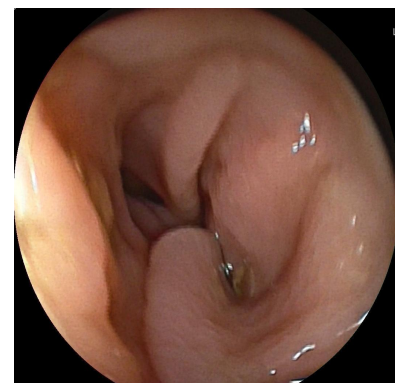

[8]

Signature _____ นพ.รณรณก สำเภาเงิน

Reported by EndoINDEX



โรงพยาบาลศิริราช

42 ตำบล ระแงง อำเภอ ศีขรภูมิ สุรินทร์
32110 044 561 341

HN :10922_000174402

Name : นายไชยรงค์ พรทวีรัตน์

Age : 01-01-1971 (54 ปี)

Operation Date : 01-02-2568 14:55:22

Treatment Coverage :

AN :

Gender: Male

Location :

Equipment : medica

หน่วยส่องกล้องทางเดินอาหาร

(Digestive Endoscopy Department)

Digestive Endoscopy Report (Colonoscopy)



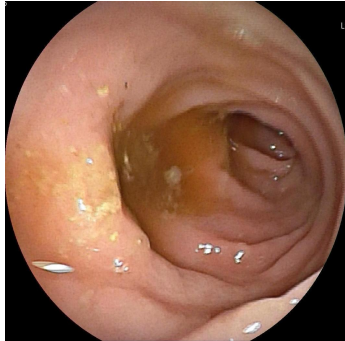

[9]



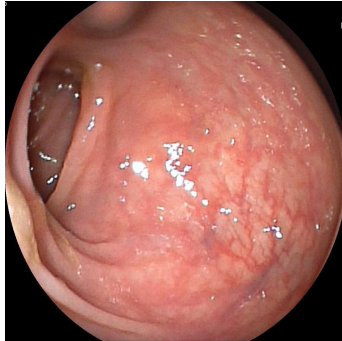

[10]



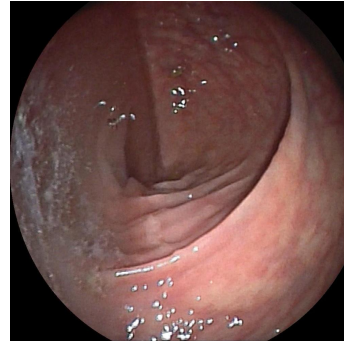

[11]

Signature_____ uw.สมรณก ลำเกาเจิน

Reported by EndoINDEX