



โรงพยาบาลศิริราช

42 ตำบล ระแงง อำเภอ ศีขรภูมิ สุรินทร์  
32110 044 561 341

HN :10922\_000175725

Name : นายปราโมทย์ พังยา

Age : 01-01-2025 ( 0 ปี )

Operation Date : 31-01-2568 14:23:10

Treatment Coverage :

AN :

Gender: Male

Location :

Equipment : medica

หน่วยส่องกล้องทางเดินอาหาร

(Digestive Endoscopy Department)

Digestive Endoscopy Report (Colonoscopy)

#### ENDOSCOPIST

พญ.ปิยะธิดา วงศ์นรา

#### ASSISTANTS

N/A

#### ATTENDENT

PATIENT IN: 14:23:10

OPERATION TIME : 14:23:10 - 14:28:17 ( 5 Minutes )

WITHDRAWAL TIME : - 14:28:17 (868 Minutes)

INSERTION TIME : 14:23:10 - 00000000 ( 863 Minutes )

PLACE : Station02

ENDOSCOPE USED : medica SN 00000 [medica]

BRIEF HISTORY : FIT test+

INDICATION : Fit Positive

ANESTHESIA : TIVA

MEDICATION : N/A

PRE-DIAGNOSTIC : FIT test+

BOWEL PREPARATION : Fair

TECHNIQUE : None

#### FINDINGS:

|                      |               |
|----------------------|---------------|
| Anal canal:          | Normal        |
| Rectum:              | Normal        |
| Sigmoid Colon:       | Sessile polyp |
| Descending Colon:    | Normal        |
| Splenic flexure:     | Normal        |
| Transverse Colon:    | Normal        |
| Hepatic flexure:     | Normal        |
| Ascending Colon:     | Normal        |
| Appendiceal Orifice: | Normal        |
| Cecum:               | Normal        |
| Terminal ileum:      | Normal        |

#### POST-DIAGNOSTIC

K635 Colonic polyp

#### PROCEDURE

4542 Polypectomy

Hemoclip 1 pcs.

COMPLICATION : None Complication

ESTIMATED BLOOD LOSS : N/A

BLOOD TRANSFUSION : N/A

PLAN : N/A



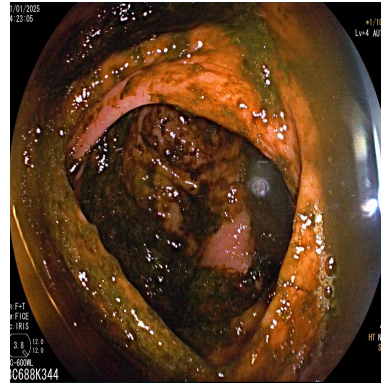

[1]



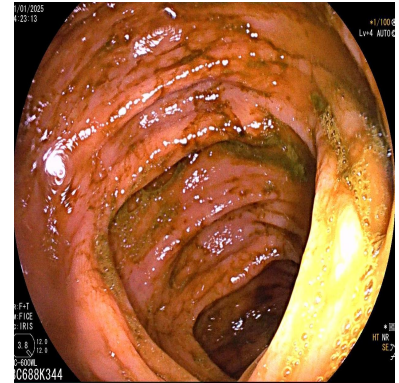

[2]



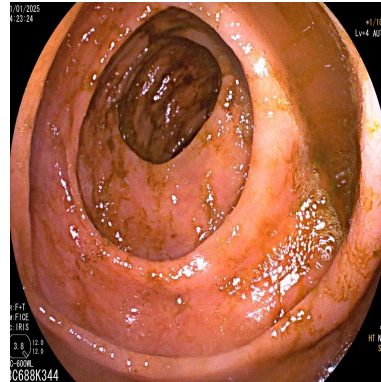

[3]



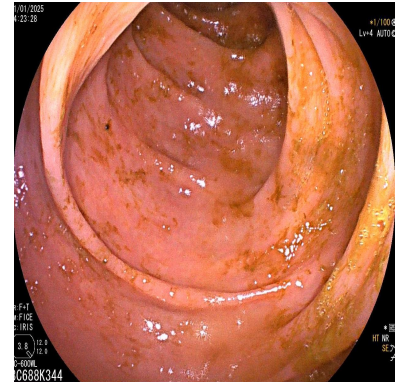

[4]



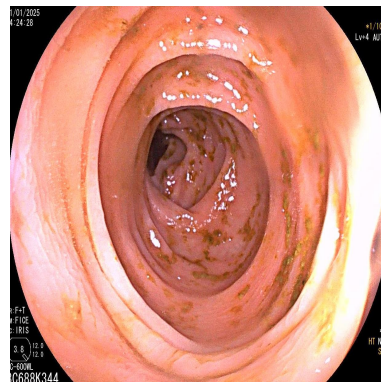

[5]



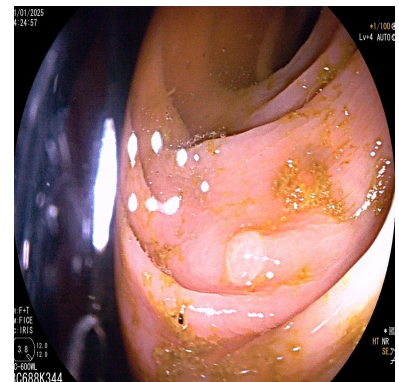

[6]



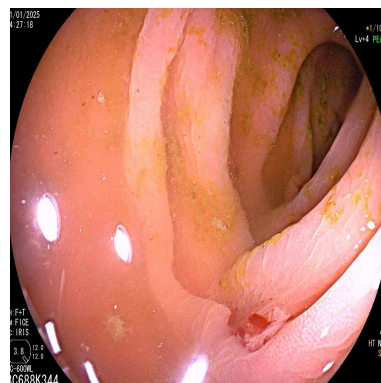

[7]



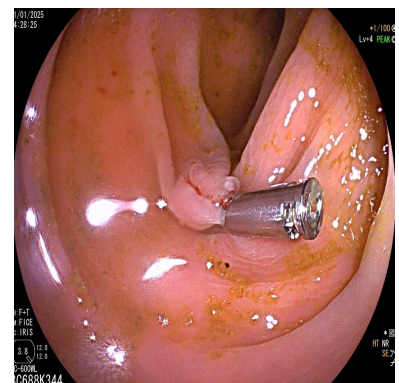

[8]

Signature \_\_\_\_\_ พญ.ปิยะธิดา วงศ์นรา

Reported by EndoINDEX