



โรงพยาบาลศิริราช

42 ตำบล ระแงง อำเภอ ศีขรภูมิ สุรินทร์
32110 044 561 341

HN :10922_000180242

Name : นางวันนา ช่องงาม

Age : 01-01-2025 (0 ปี)

Operation Date : 31-01-2568 13:24:35

Treatment Coverage :

AN :

Gender: Female

Location :

Equipment : medica

หน่วยส่องกล้องทางเดินอาหาร

(Digestive Endoscopy Department)

Digestive Endoscopy Report (Colonoscopy)

ENDOSCOPIST

นพ.พัชร ฮ่อหิรินทร์

ASSISTANTS

N/A

ATTENDENT

PATIENT IN: 13:24:16

OPERATION TIME : 13:24:35 - 13:49:48 (25 Minutes)

WITHDRAWAL TIME : 13:49:44 - 13:49:48 (0 Minutes)

INSERTION TIME : 13:24:35 - 13:49:44 (25 Minutes)

PLACE :

ENDOSCOPE USED : medica SN 00000 [medica]

BRIEF HISTORY :

INDICATION :

ANESTHESIA : N/A

MEDICATION : N/A

BOWEL PREPARATION : None

TECHNIQUE : None

FINDINGS:

Anal canal:

Normal

Rectum:

Normal

Sigmoid Colon:

Normal

Descending Colon:

polyp 1 cm

Splenic flexure:

Normal

Transverse Colon:

Normal

Hepatic flexure:

polyp 1 cm

Ascending Colon:

Normal

Appendiceal Orifice:

Normal

Cecum:

Normal

Terminal ileum:

N/A

POST-DIAGNOSTIC

K635 Colonic polyp

PROCEDURE

4542 Polypectomy

4836 EMR

COMPLICATION : None Complication

ESTIMATED BLOOD LOSS : N/A

BLOOD TRANSFUSION : N/A

PLAN : N/A



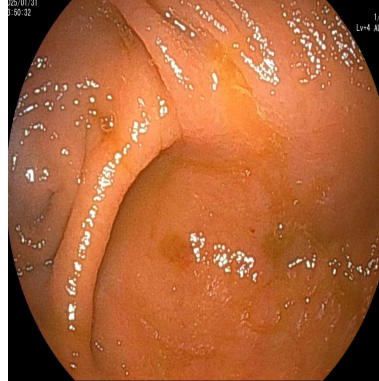

[1]



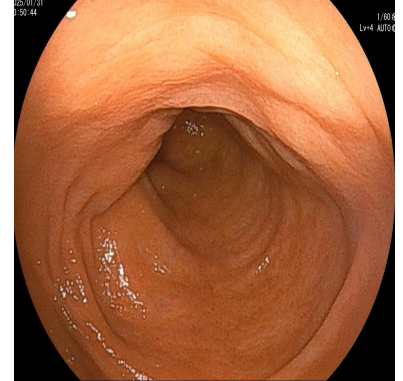

[2]



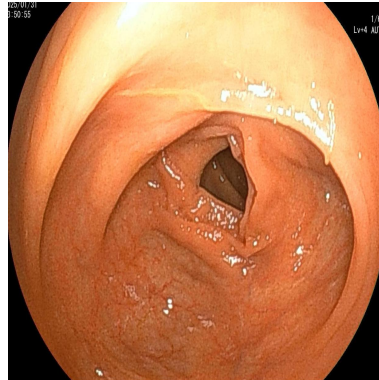

[3]



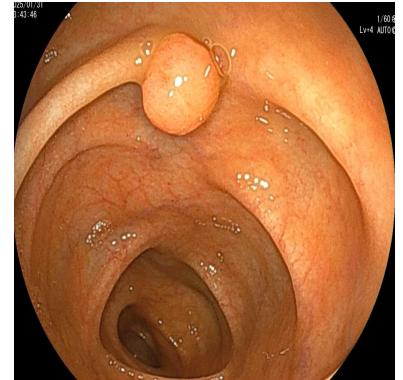

[4]



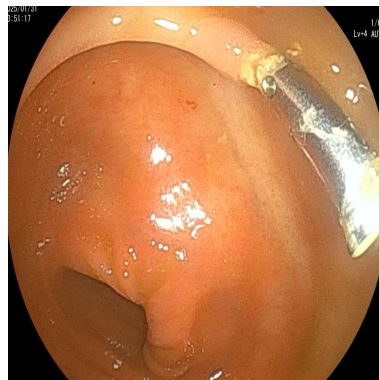

[5]



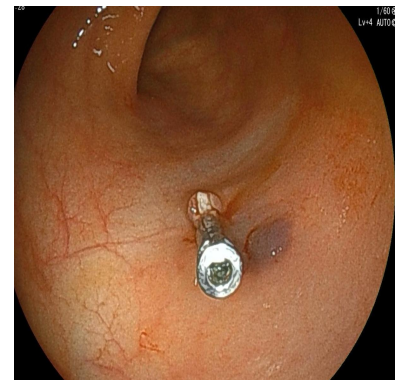

[6]



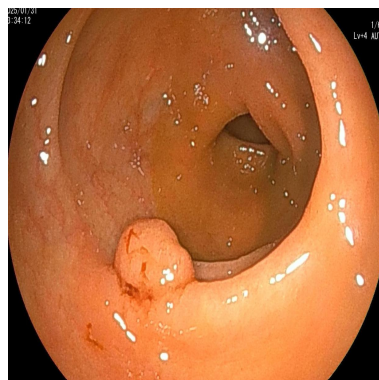

[7]



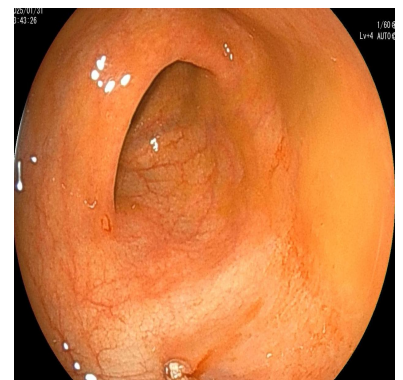

[8]

Signature

นพ.พัชร ฮ่อหิรินทร์

Reported by EndoINDEX