



โรงพยาบาลศิริราช

42 ตำบล ระแงง อำเภอ ศีขรภูมิ สุรินทร์  
32110 044 561 341

HN :10922\_000181866

Name : นางชลลักษณ์ บุญยง

Age : 01-01-1964 ( 61 ปี )

Operation Date : 01-02-2568 12:04:02

Treatment Coverage :

AN :

Gender: Female

Location :

Equipment : medica

หน่วยส่องกล้องทางเดินอาหาร

(Digestive Endoscopy Department)

Digestive Endoscopy Report (Colonoscopy)

ENDOSCOPIST

พญ.ปิยะธิดา วงศ์นรา

ASSISTANTS

N/A

ATTENDENT

PATIENT IN: 12:03:57

OPERATION TIME : 12:04:02 - 12:21:50 ( 17 Minutes )

WITHDRAWAL TIME : - 12:21:50 (741 Minutes)

INSERTION TIME : 12:04:02 - 00000000 ( 724 Minutes )

PLACE :

ENDOSCOPE USED : medica SN 00000 [medica]

BRIEF HISTORY : FIT test+

INDICATION : Fit Positive

ANESTHESIA : TIVA

MEDICATION : N/A

PRE-DIAGNOSTIC : FIT test+

BOWEL PREPARATION : Fair

TECHNIQUE : None

FINDINGS:

|                      |                  |
|----------------------|------------------|
| Anal canal:          | Normal           |
| Rectum:              | Normal           |
| Sigmoid Colon:       | Normal           |
| Descending Colon:    | Normal           |
| Splenic flexure:     | Normal           |
| Transverse Colon:    | 3 Sessile polyps |
| Hepatic flexure:     | Normal           |
| Ascending Colon:     | Normal           |
| Appendiceal Orifice: | Normal           |
| Cecum:               | Normal           |
| Terminal ileum:      | Normal           |

POST-DIAGNOSTIC

K635 Colonic polyp

PROCEDURE

4542 Polypectomy

Hemoclip 2 pcs.

COMPLICATION : None Complication

ESTIMATED BLOOD LOSS : N/A

BLOOD TRANSFUSION : N/A

PLAN : N/A



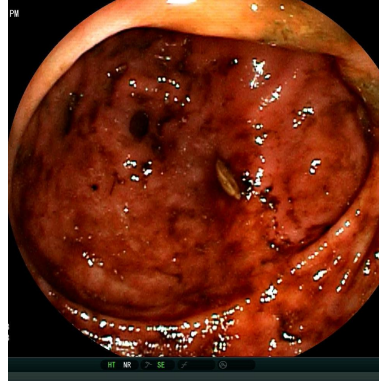

[1]



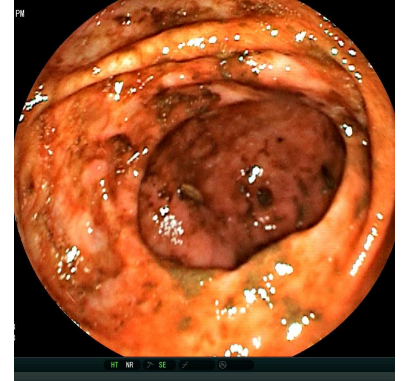

[2]



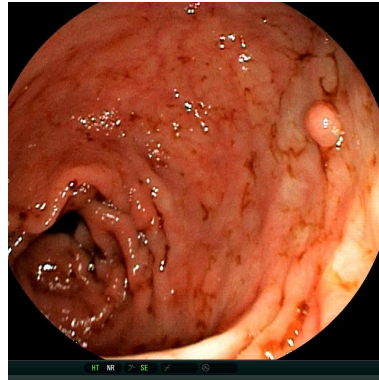

[3]



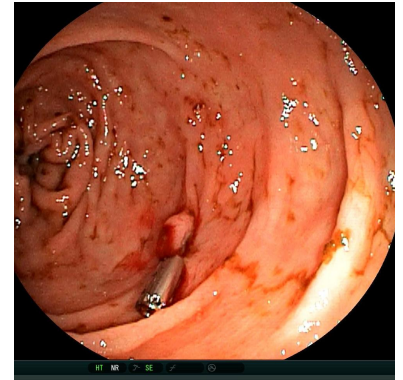

[4]



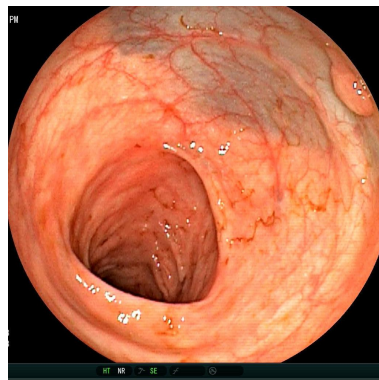

[5]



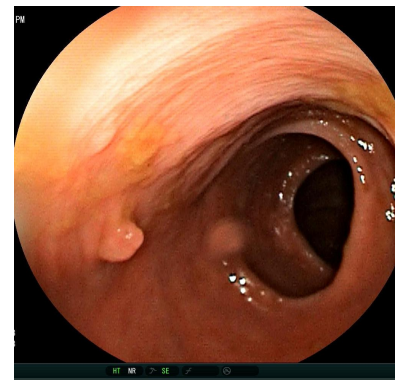

[6]



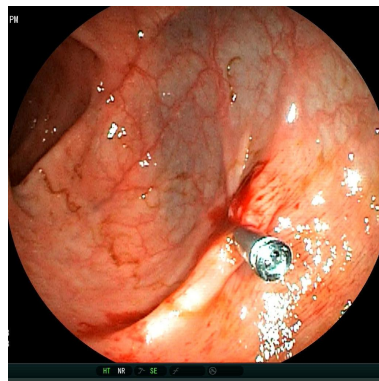

[7]



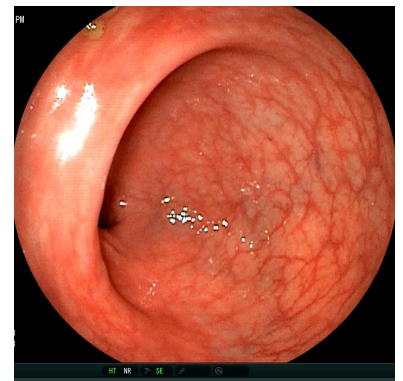

[8]

Signature \_\_\_\_\_ พญ.ปิยะธิดา วงศ์นรา

Reported by EndoINDEX