



โรงพยาบาลศิริราช

42 ตำบล ระแงง อำเภอ ศิขรภูมิ สุรินทร์
32110 044 561 341

HN :10922_000181866

Name : นางชลลักษณ์ บุญยง

Age : 01-01-1964 (61 ปี)

Operation Date : 01-02-2568 12:04:02

Treatment Coverage :

AN :

Gender: Female

Location :

Equipment : medica

หน่วยส่องกล้องทางเดินอาหาร

(Digestive Endoscopy Department)

Digestive Endoscopy Report (Colonoscopy)

ENDOSCOPIST

พญ.ปิยะธิดา วงศ์นรา

ASSISTANTS

N/A

ATTENDENT

PATIENT IN: 12:03:57

OPERATION TIME : 12:04:02 - 12:21:50 (17 Minutes)

WITHDRAWAL TIME : - 12:21:50 (741 Minutes)

INSERTION TIME : 12:04:02 - 00000000 (724 Minutes)

PLACE :

ENDOSCOPE USED : medica SN 00000 [medica]

BRIEF HISTORY : FIT test+

INDICATION : Fit Positive

ANESTHESIA : TIVA

MEDICATION : N/A

PRE-DIAGNOSTIC : FIT test+

BOWEL PREPARATION : Fair

TECHNIQUE : None

FINDINGS:

Anal canal:

Normal

Rectum:

Normal

Sigmoid Colon:

Normal

Descending Colon:

Normal

Splenic flexure:

Normal

Transverse Colon:

3 Sessile polyps

Hepatic flexure:

Normal

Ascending Colon:

Normal

Appendiceal Orifice:

Normal

Cecum:

Normal

Terminal ileum:

Normal

POST-DIAGNOSTIC

K635 Colonic polyp

PROCEDURE

4542 Polypectomy

Hemoclip 2 pcs.

COMPLICATION : None Complication

ESTIMATED BLOOD LOSS : N/A

BLOOD TRANSFUSION : N/A

PLAN : N/A



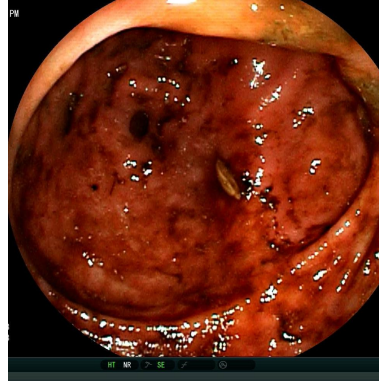

[1]



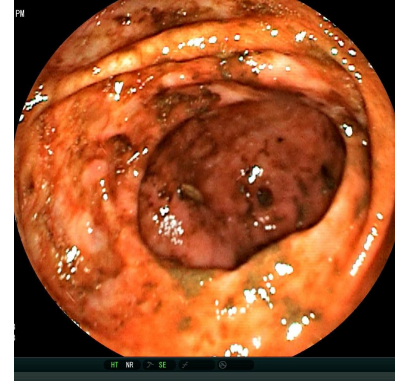

[2]



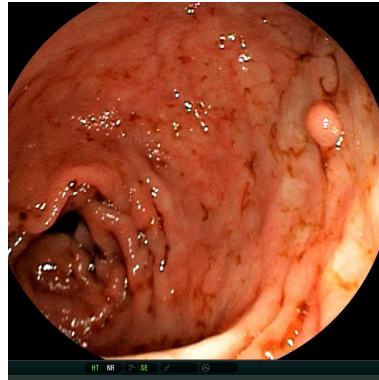

[3]



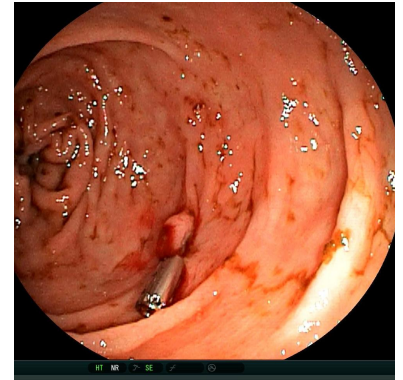

[4]



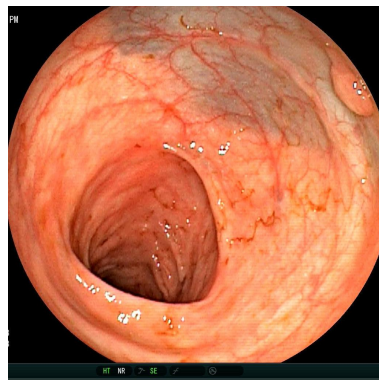

[5]



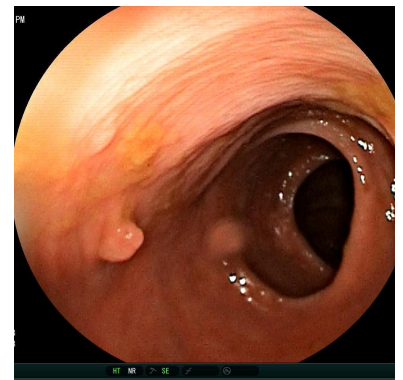

[6]



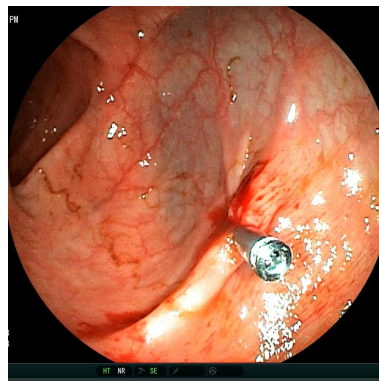

[7]



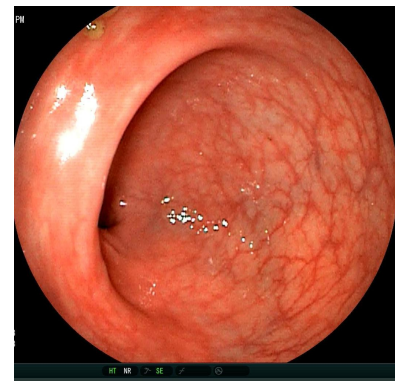

[8]

Signature

พญ.ปิยะธิดา วงศ์นรา

Reported by EndoINDEX