



โรงพยาบาลศิครินทร์

42 ตำบล ระแงง อำเภอ ศิครินทร์ สุรินทร์
32110 044 561 341

HN :10922_000203295

Name : นางสงวน สวัสดิ์
Age : 01-01-1963 (62 ปี)

Operation Date : 01-02-2568 13:57:22
Treatment Coverage :

AN :

Gender: Female

Location :

Equipment : medica

หน่วยส่องกล้องทางเดินอาหาร

(Digestive Endoscopy Department)

Digestive Endoscopy Report (Colonoscopy)

ENDOSCOPIST

นพ.พิรพงษ์ อินทร์เลา

ASSISTANTS

N/A

ATTENDENT

PATIENT IN: 13:56:28

OPERATION TIME : 13:57:22 - 14:08:34 (11 Minutes)

WITHDRAWAL TIME : 14:06:47 - 14:08:34 (1 Minutes)

INSERTION TIME : 13:57:22 - 14:06:47 (9 Minutes)

PLACE :

ENDOSCOPE USED : medica SN 00000 [medica]

BRIEF HISTORY : fit +

INDICATION : CRC screening

ANESTHESIA : N/A

MEDICATION : N/A

PRE-DIAGNOSTIC : fit +

BOWEL PREPARATION : Good

TECHNIQUE : None

FINDINGS:

Anal canal:

Normal

Rectum:

Normal

Sigmoid Colon:

Normal

Descending Colon:

Normal

Splenic flexure:

Normal

Transverse Colon:

Normal

Hepatic flexure:

Normal

Ascending Colon:

Normal

Appendiceal Orifice:

Normal

Cecum:

Normal

Terminal ileum:

N/A

POST-DIAGNOSTIC

Normal Colonoscopy

PROCEDURE

4523 Colonoscopy

COMPLICATION : None Complication

ESTIMATED BLOOD LOSS : N/A

BLOOD TRANSFUSION : N/A

PLAN : N/A



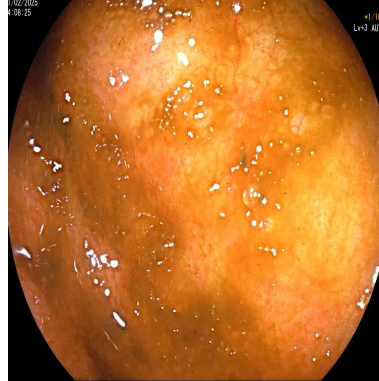

[1]Cecum



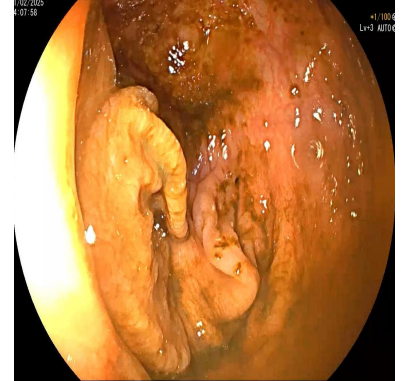

[2]Ascending Colon



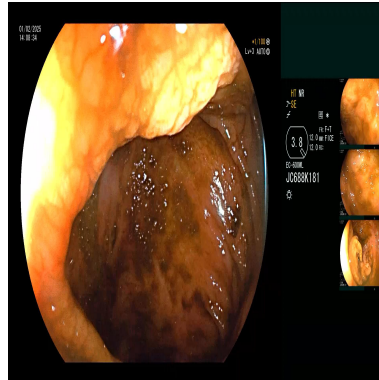

[3]Transverse Colon



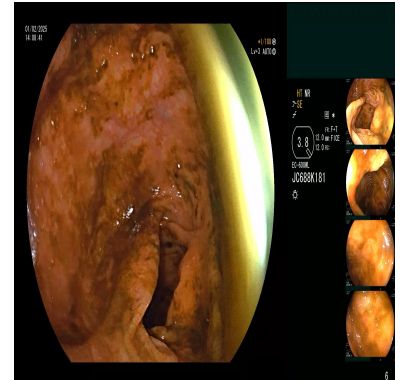

[4]Descending Colon



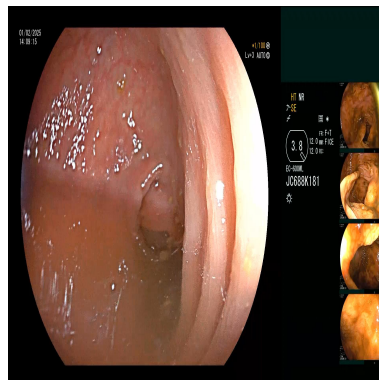

[5]Descending Colon



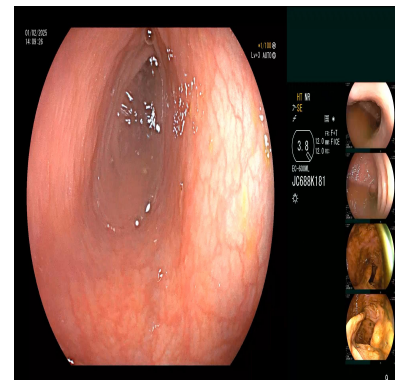

[6]Sigmoid Colon



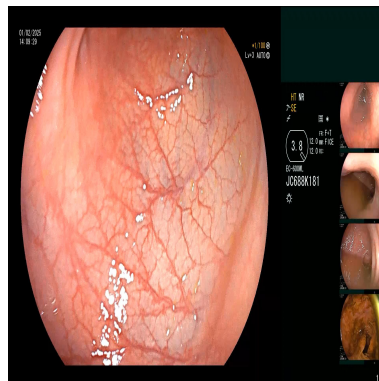

[7]Rectum



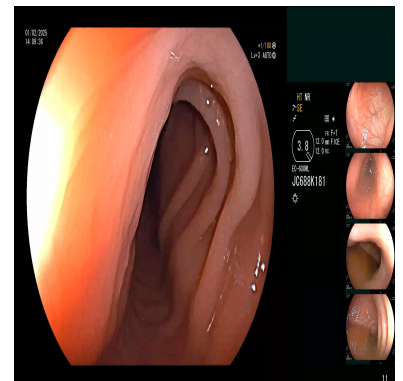

[8]Rectum

Signature _____ นพ.พิรพงษ์ อินทร์เลา

Reported by EndoINDEX