



โรงพยาบาลศิริราช

42 ตำบล ระแงง อำเภอ ศีขรภูมิ สุรินทร์
32110 044 561 341

HN :10922_000209646

Name : นายสังเวียน วิบูลย์อรรค

Age : 01-01-1962 (63 ปี)

Operation Date : 01-02-2568 13:30:05

Treatment Coverage :

AN :

Gender: Male

Location :

Equipment : medica

หน่วยส่องกล้องทางเดินอาหาร

(Digestive Endoscopy Department)

Digestive Endoscopy Report (Colonoscopy)

ENDOSCOPIST

นพ.ธีรพันธ์ ทองกรณ

ASSISTANTS

N/A

ATTENDENT

นพ.ธีรพันธ์ ทองกรณ

PATIENT IN: 13:27:22

OPERATION TIME : 13:30:05 - 13:56:28 (26 Minutes)

WITHDRAWAL TIME : - 13:56:28 (836 Minutes)

INSERTION TIME : 13:30:05 - 00000000 (810 Minutes)

PLACE :

ENDOSCOPE USED : medica SN 00000 [medica]

BRIEF HISTORY : CRC screening

INDICATION : CRC screening

ANESTHESIA : IV sedation

MEDICATION : N/A

PRE-DIAGNOSTIC :

BOWEL PREPARATION : Good

TECHNIQUE : None

FINDINGS:

Anal canal:	Normal
Rectum:	Normal
Sigmoid Colon:	Normal
Descending Colon:	colonic polyp NICE II at 50 cm from AV
Splenic flexure:	Normal
Transverse Colon:	Normal
Hepatic flexure:	Normal
Ascending Colon:	Normal
Appendiceal Orifice:	Normal
Cecum:	Normal
Terminal ileum:	N/A

POST-DIAGNOSTIC

K635 Colonic polyp

PROCEDURE

4523 Colonoscopy

4542 Polypectomy

SPECIMEN : polyp 1 Bottle

COMPLICATION : None Complication

ESTIMATED BLOOD LOSS : N/A

BLOOD TRANSFUSION : N/A

PLAN : N/A



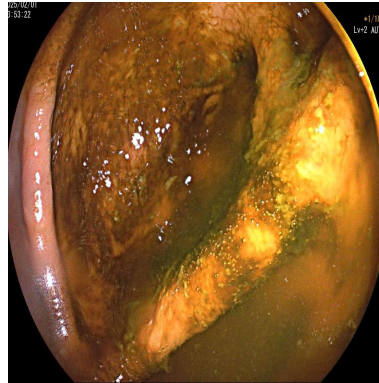

[1]



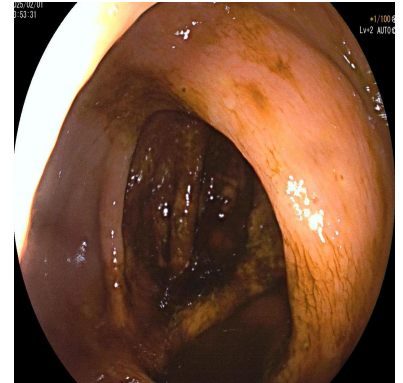

[2]



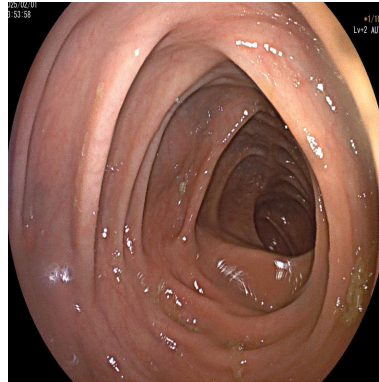

[3]



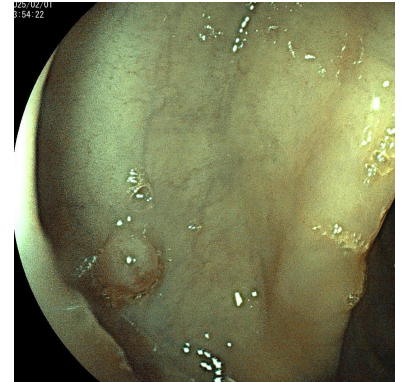

[4]



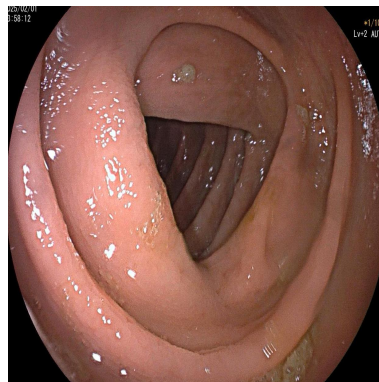

[5]



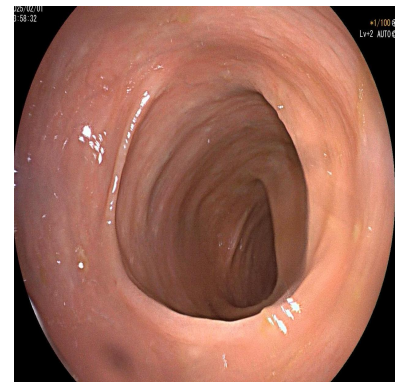

[6]



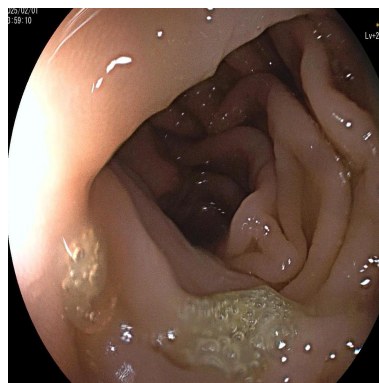

[7]



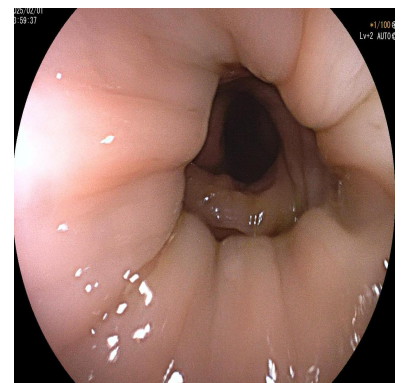

[8]

Signature

นพ.ธีรพันธ์ ทองกรณ

Reported by EndoINDEX