



โรงพยาบาลศิริราช

42 ตำบล ระแงง อำเภอ ศีขรภูมิ สุรินทร์
32110 044 561 341

HN :10922_000218971

Name : นายเหียร บุญทูล
Age : 01-01-1968 (57 ปี)

Operation Date : 01-02-2568 10:12:00
Treatment Coverage :

AN :

Gender: Male

Location :

Equipment : medica

หน่วยส่องกล้องทางเดินอาหาร

(Digestive Endoscopy Department)

Digestive Endoscopy Report (Colonoscopy)

ENDOSCOPIST

นพ.ธีรพันธ์ ทองกรณ

ASSISTANTS

N/A

ATTENDENT

PATIENT IN: 10:08:58

OPERATION TIME : 10:12:00 - 10:15:39 (3 Minutes)

WITHDRAWAL TIME : - 10:15:39 (615 Minutes)

INSERTION TIME : 10:12:00 - 00000000 (612 Minutes)

PLACE :

ENDOSCOPE USED : medica SN 00000 [medica]

BRIEF HISTORY : fit test positive

INDICATION : CRC screening

ANESTHESIA : N/A

MEDICATION : N/A

PRE-DIAGNOSTIC :

BOWEL PREPARATION : Good

TECHNIQUE : None

FINDINGS:

Anal canal:	Normal
Rectum:	Normal
Sigmoid Colon:	Normal
Descending Colon:	Normal
Splenic flexure:	Normal
Transverse Colon:	Normal
Hepatic flexure:	Normal
Ascending Colon:	Normal
Appendiceal Orifice:	Normal
Cecum:	Normal
Terminal ileum:	Normal

POST-DIAGNOSTIC

Normal Colonoscopy

PROCEDURE

COMPLICATION : None Complication

ESTIMATED BLOOD LOSS : N/A

BLOOD TRANSFUSION : N/A

PLAN : N/A



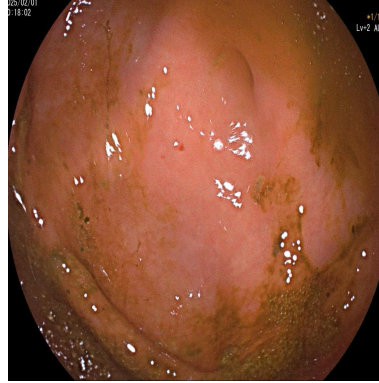

[1]



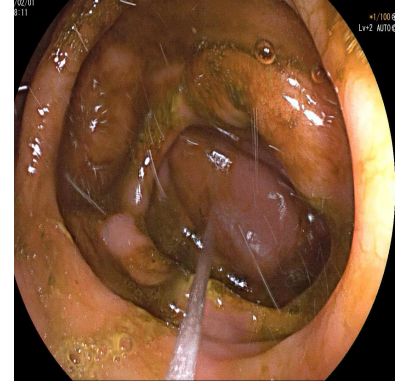

[2]



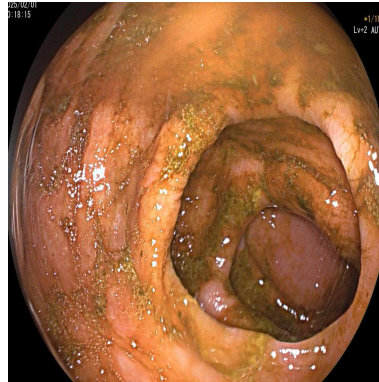

[3]



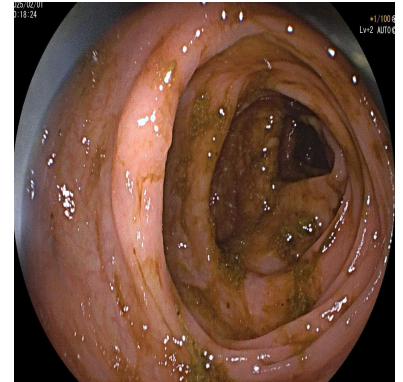

[4]



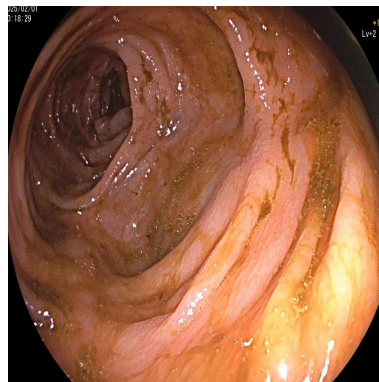

[5]



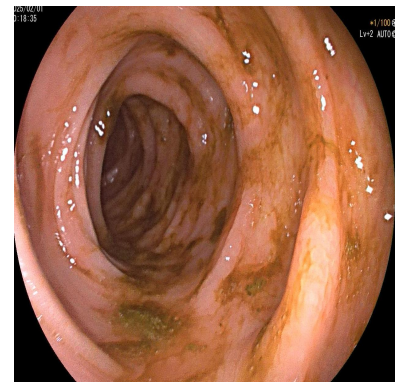

[6]



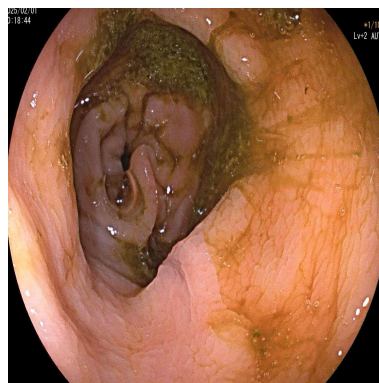

[7]



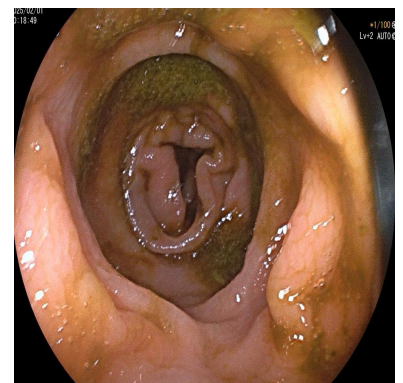

[8]

Signature

นพ.ธีรพันธ์ ทองกรณ

Reported by EndoINDEX



โรงพยาบาลศิริราช

42 ตำบล ระแงง อำเภอ ศีขรภูมิ สุรินทร์
32110 044 561 341

HN :10922_000218971

Name : นายเหียร บุญทูล
Age : 01-01-1968 (57 ปี)

Operation Date : 01-02-2568 10:12:00
Treatment Coverage :

AN :

Gender: Male

Location :

Equipment : medica

หน่วยส่องกล้องทางเดินอาหาร

(Digestive Endoscopy Department)

Digestive Endoscopy Report (Colonoscopy)



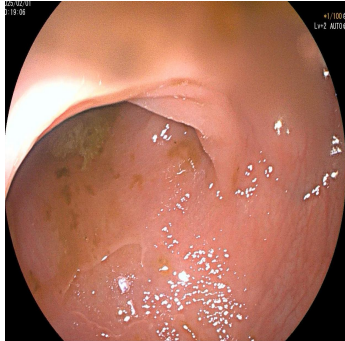

[9]



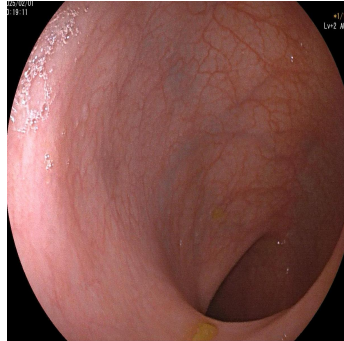

[10]



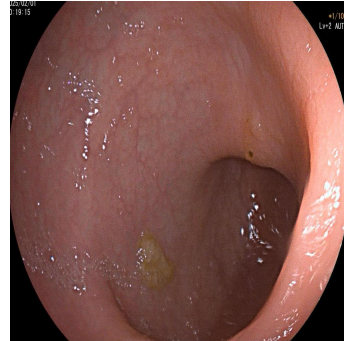

[11]

Signature

พว.ธีรพันธ์ ทองกรณ

Reported by EndoINDEX