



โรงพยาบาลศิริราช

42 ตำบล ระแงง อำเภอ ศีขรภูมิ สุรินทร์  
32110 044 561 341

HN :10922\_000219605

Name : นางภาวิณี สุทธิสน

Age : 01-01-1973 ( 52 ปี )

Operation Date : 01-02-2568 14:06:10

Treatment Coverage :

AN :

Gender: Female

Location :

Equipment : medica

หน่วยส่องกล้องทางเดินอาหาร

(Digestive Endoscopy Department)

Digestive Endoscopy Report (Colonoscopy)

#### ENDOSCOPIST

นพ.ธีรพันธ์ ทองกรณ

#### ASSISTANTS

N/A

#### ATTENDENT

PATIENT IN: 14:06:05

OPERATION TIME : 14:06:10 - 14:19:51 ( 13 Minutes )

WITHDRAWAL TIME : - 14:19:51 (859 Minutes)

INSERTION TIME : 14:06:10 - 00000000 ( 846 Minutes )

PLACE :

ENDOSCOPE USED : medica SN 00000 [medica]

BRIEF HISTORY : fit test positive

INDICATION : CRC screening

ANESTHESIA : TIVA

MEDICATION : N/A

PRE-DIAGNOSTIC : None

BOWEL PREPARATION : Good

TECHNIQUE : None

FINDINGS:

Anal canal:

Normal

Rectum:

Normal

Sigmoid Colon:

polyp at 25 cm from AV  
S/P polypectomy >>  
specimen loss

Descending Colon:

Normal

Splenic flexure:

Normal

Transverse Colon:

Normal

Hepatic flexure:

Normal

Ascending Colon:

Normal

Appendiceal Orifice:

Normal

Cecum:

Normal

Terminal ileum:

Normal

POST-DIAGNOSTIC

K635 Colonic polyp

PROCEDURE

4542 Polypectomy

COMPLICATION : None Complication

ESTIMATED BLOOD LOSS : N/A

BLOOD TRANSFUSION : N/A

PLAN : N/A



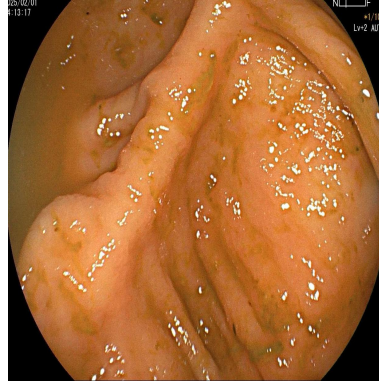

[1]



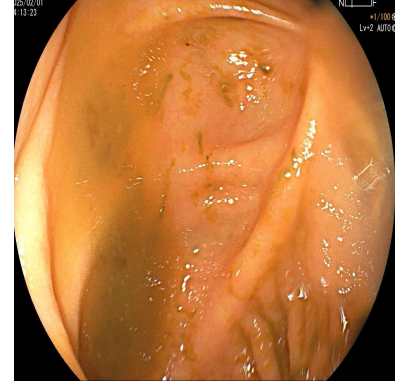

[2]



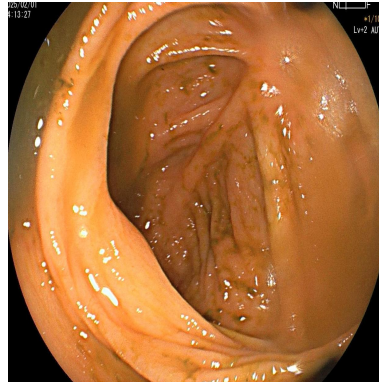

[3]



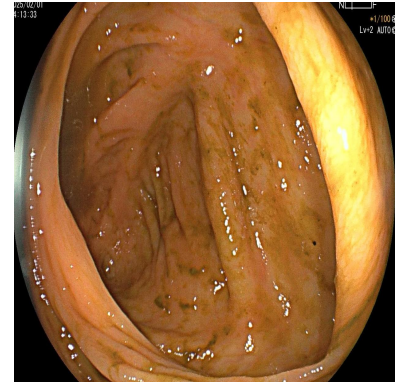

[4]



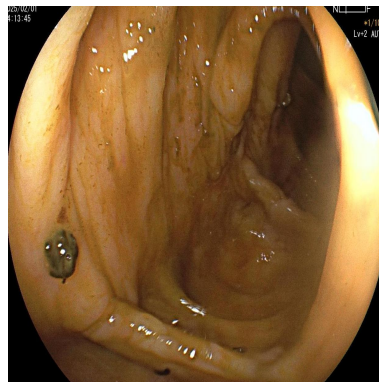

[5]



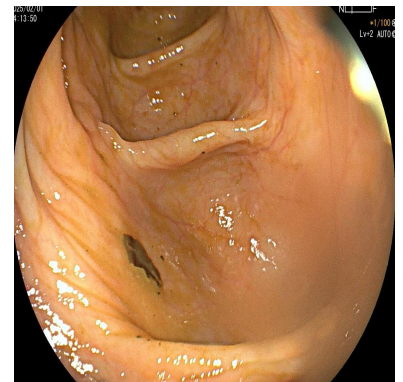

[6]



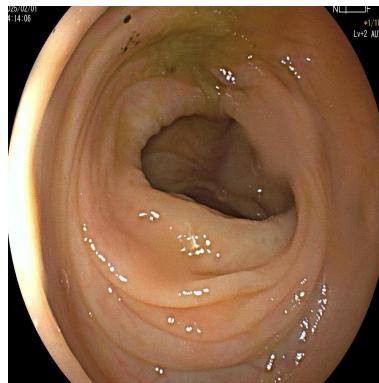

[7]



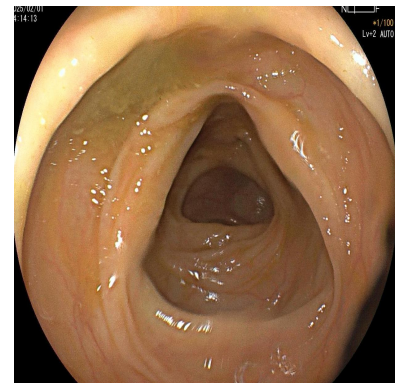

[8]

Signature

นพ.ธีรพันธ์ ทองกรณ

Reported by EndoINDEX



โรงพยาบาลศิริราช

42 ตำบล ระแงง อำเภอ ศีขรภูมิ สุรินทร์  
32110 044 561 341

HN :10922\_000219605

Name : นางภาวิณี สุกธิสน

Age : 01-01-1973 ( 52 ปี )

Operation Date : 01-02-2568 14:06:10

Treatment Coverage :

AN :

Gender: Female

Location :

Equipment : medica

หน่วยส่องกล้องทางเดินอาหาร

(Digestive Endoscopy Department)

Digestive Endoscopy Report (Colonoscopy)



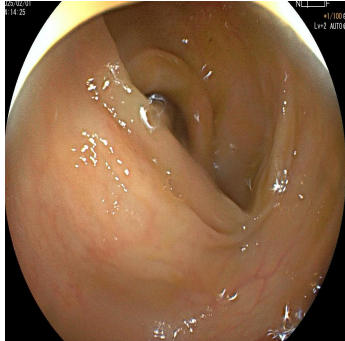

[9]



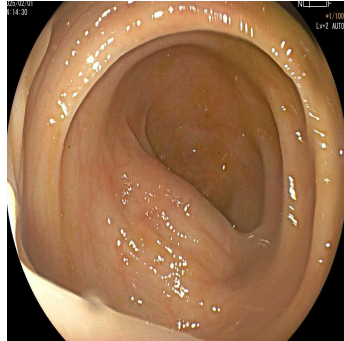

[10]



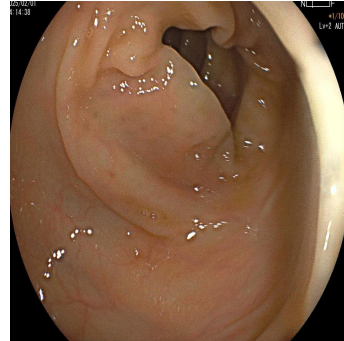

[11]



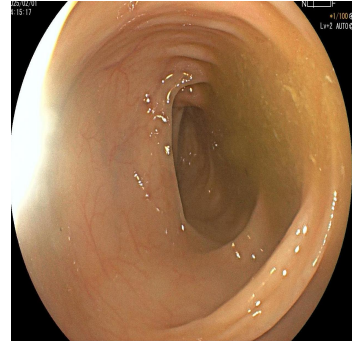

[12]



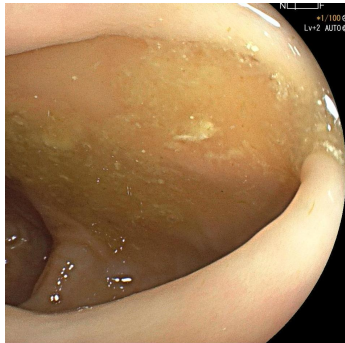

[13]



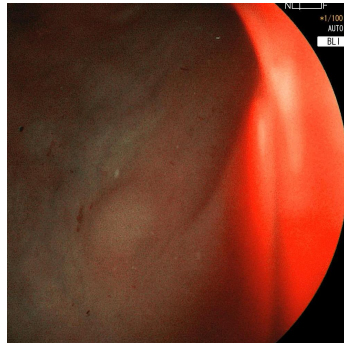

[14]



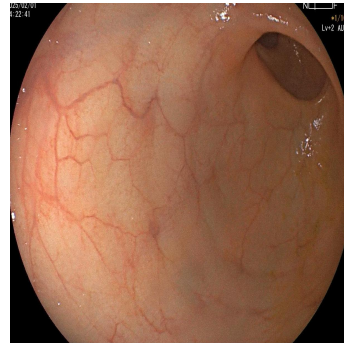

[15]



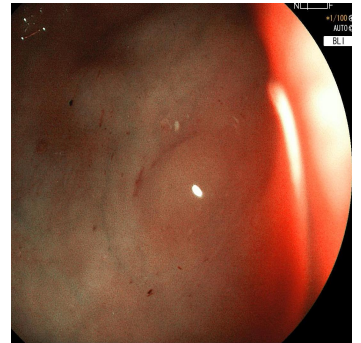

[16]

Signature

Signature

พว.ธีรพันธ์ ทองกรณ

Reported by EndoINDEX