



โรงพยาบาลศิริราช

42 ตำบล ระแงง อำเภอ ศิขรภูมิ สุรินทร์  
32110 044 561 341

HN :10922\_000221920

Name : นายสุรศักดิ์ นาคนวน

Age : 01-01-1973 ( 52 ปี )

Operation Date : 01-02-2568 10:17:22

Treatment Coverage :

AN :

Gender: Male

Location :

Equipment : medica

หน่วยส่องกล้องทางเดินอาหาร

(Digestive Endoscopy Department)

Digestive Endoscopy Report (Colonoscopy)

#### ENDOSCOPIST

นพ.ภาพพงษ์ ประดับสุข

#### ASSISTANTS

N/A

#### ATTENDENT

PATIENT IN: 10:14:54

OPERATION TIME : 10:17:22 - 10:26:22 ( 9 Minutes )

WITHDRAWAL TIME : - 10:26:22 (626 Minutes)

INSERTION TIME : 10:17:22 - 00000000 ( 617 Minutes )

PLACE :

ENDOSCOPE USED : medica SN 00000 [medica]

BRIEF HISTORY : Fit test +ve

INDICATION : Fit Positive

ANESTHESIA : N/A

MEDICATION : N/A

PRE-DIAGNOSTIC :

BOWEL PREPARATION : None

TECHNIQUE : None

FINDINGS:

|                      |        |
|----------------------|--------|
| Anal canal:          | Normal |
| Rectum:              | Normal |
| Sigmoid Colon:       | Normal |
| Descending Colon:    | Normal |
| Splenic flexure:     | Normal |
| Transverse Colon:    | Normal |
| Hepatic flexure:     | Normal |
| Ascending Colon:     | Normal |
| Appendiceal Orifice: | Normal |
| Cecum:               | Normal |
| Terminal ileum:      | Normal |

POST-DIAGNOSTIC

Normal Colonoscopy

PROCEDURE

COMPLICATION : None Complication

ESTIMATED BLOOD LOSS : N/A

BLOOD TRANSFUSION : N/A

PLAN : N/A



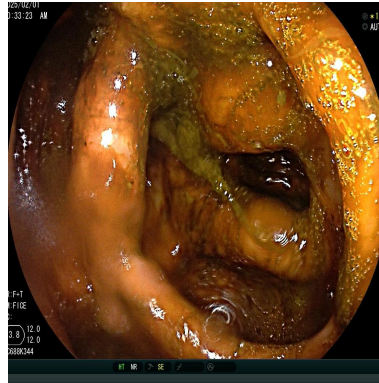

[1]Cecum



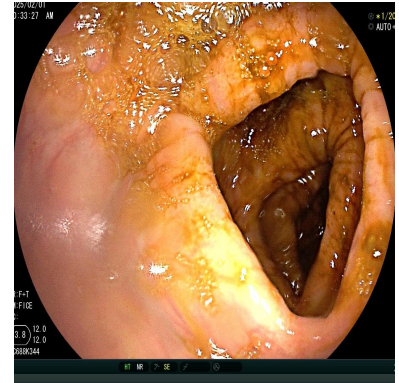

[2]Ascending Colon



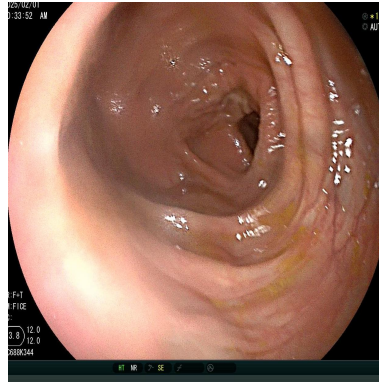

[3]Transverse Colon



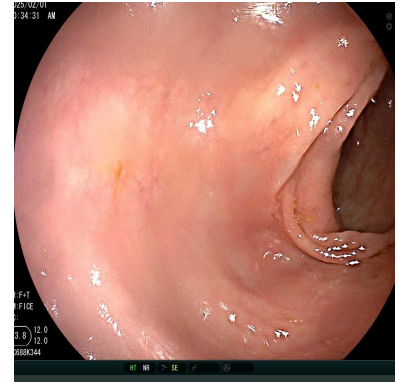

[4]Splenic flexure



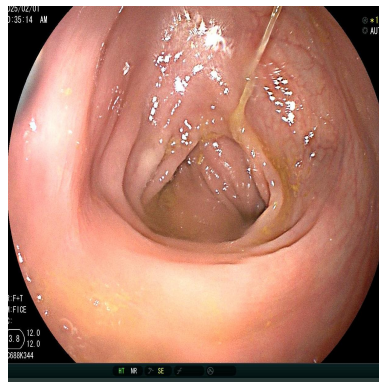

[5]Sigmoid Colon



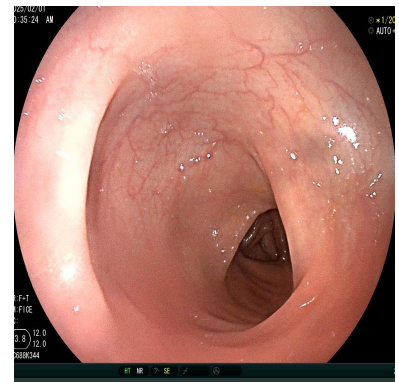

[6]Rectum



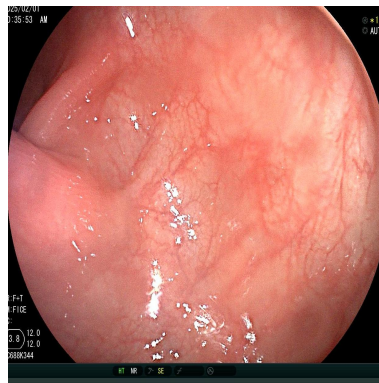

[7]Anal canal



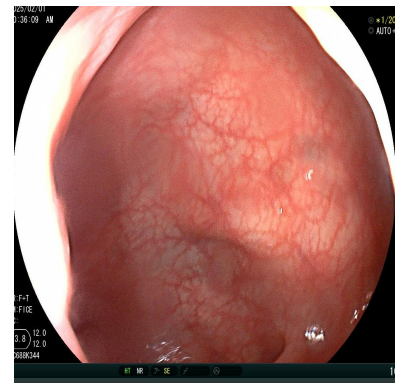

[8]

Signature

นพ.ภาพพงษ์ ประดับสุข

Reported by EndoINDEX