



โรงพยาบาลศิริราช

42 ตำบล ระแงง อำเภอ ศีขรภูมิ สุรินทร์
32110 044 561 341

HN :10922_000223275

Name : นางจำปา จันทร์ดา

Age : 01-01-1963 (62 ปี)

Operation Date : 01-02-2568 12:28:46

Treatment Coverage :

AN :

Gender: Female

Location :

Equipment : medica

หน่วยส่องกล้องทางเดินอาหาร

(Digestive Endoscopy Department)

Digestive Endoscopy Report (Colonoscopy)

ENDOSCOPIST

endocapture

ASSISTANTS

N/A

ATTENDENT

PATIENT IN: 12:28:49

OPERATION TIME : 12:28:46 - 12:38:18 (9 Minutes)

WITHDRAWAL TIME : 12:35:53 - 12:38:18 (2 Minutes)

INSERTION TIME : 12:28:46 - 12:35:53 (7 Minutes)

PLACE :

ENDOSCOPE USED : medica SN 00000 [medica]

BRIEF HISTORY : fit test positive

INDICATION : CRC screening

ANESTHESIA : TIVA

MEDICATION : N/A

PRE-DIAGNOSTIC :

BOWEL PREPARATION : Excellent

TECHNIQUE : None

FINDINGS:

Anal canal: Normal

Rectum: Normal

Sigmoid Colon: Normal

Descending Colon: Normal

Splenic flexure: Normal

Transverse Colon: Normal

Hepatic flexure: Normal

Ascending Colon: Normal

Appendiceal Orifice: Normal

Cecum: Normal

Terminal ileum: Normal

POST-DIAGNOSTIC

Normal Colonoscopy

PROCEDURE

4523 Colonoscopy

COMPLICATION : None Complication

ESTIMATED BLOOD LOSS : N/A

BLOOD TRANSFUSION : N/A

PLAN : N/A



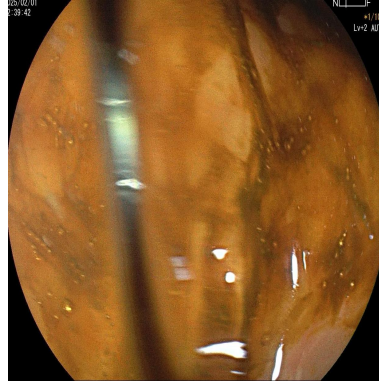

[1]



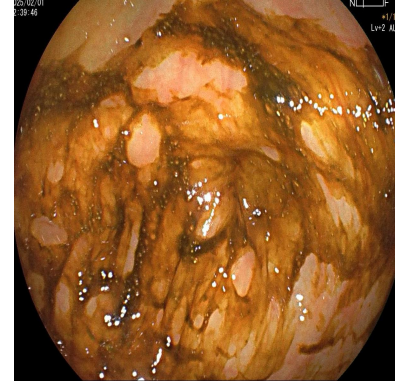

[2]



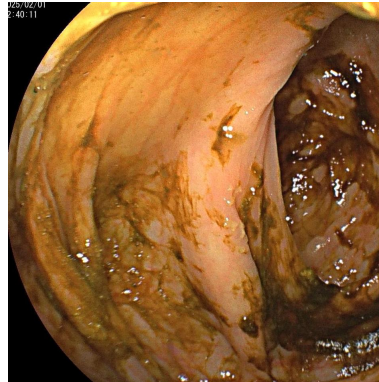

[3]



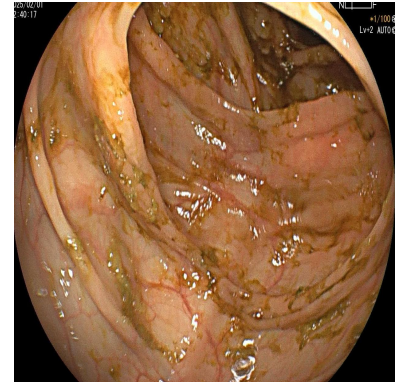

[4]



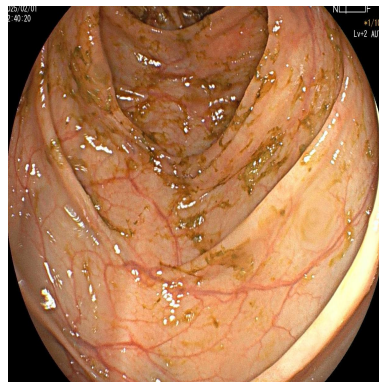

[5]



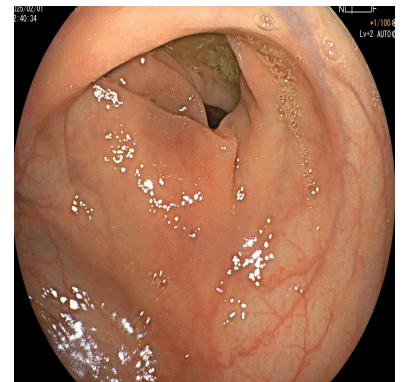

[6]



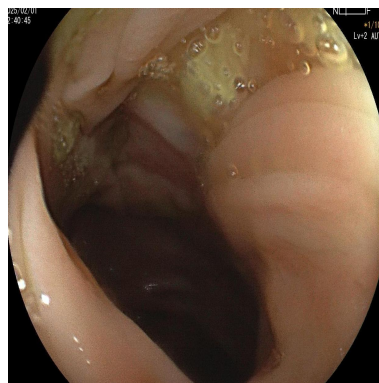

[7]



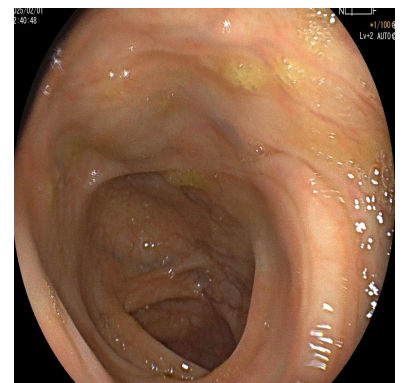

[8]

Signature_____endocapture

Reported by EndoINDEX



โรงพยาบาลศิริราช

42 ตำบล ระแงง อำเภอ ศีขรภูมิ สุรินทร์
32110 044 561 341

HN :10922_000223275

Name : นางจำปา จันทร์ดา

Age : 01-01-1963 (62 ปี)

Operation Date : 01-02-2568 12:28:46

Treatment Coverage :

AN :

Gender: Female

Location :

Equipment : medica

หน่วยส่องกล้องทางเดินอาหาร

(Digestive Endoscopy Department)

Digestive Endoscopy Report (Colonoscopy)



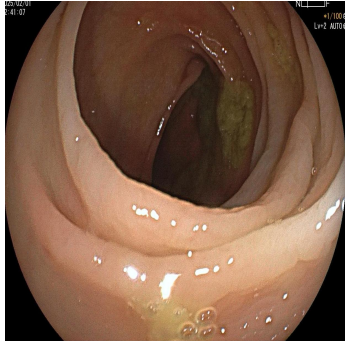

[9]



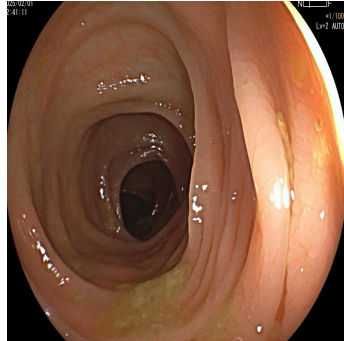

[10]



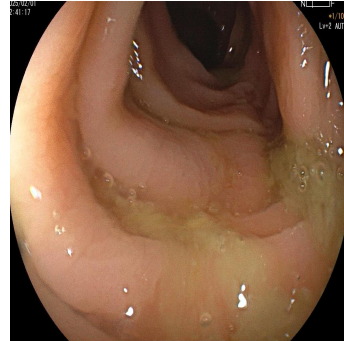

[11]



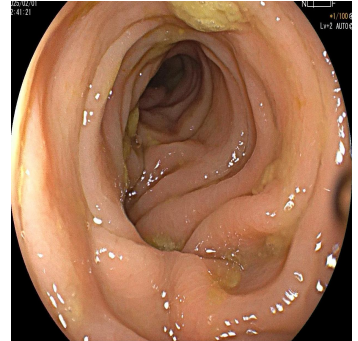

[12]



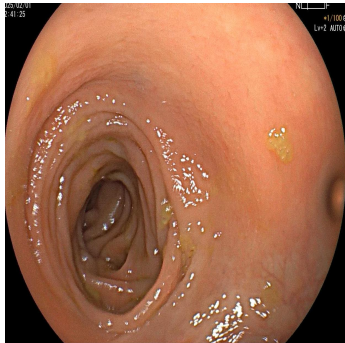

[13]



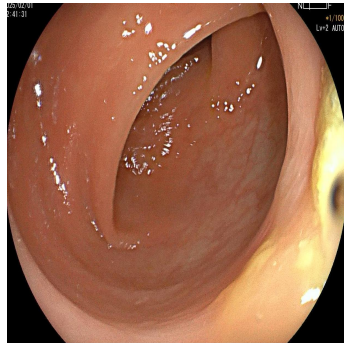

[14]



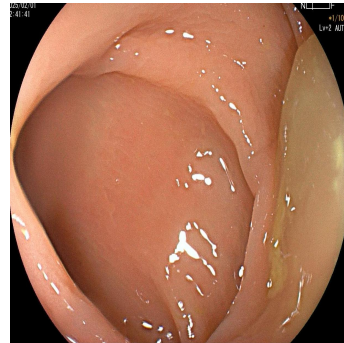

[15]



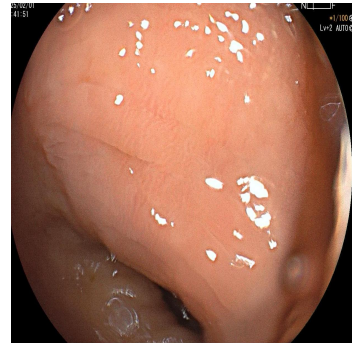

[16]

Signature_____endocapture

Reported by EndoINDEX