



โรงพยาบาลศิริราช

42 ตำบล ระแงง อำเภอ ศิขรภูมิ สุรินทร์
32110 044 561 341

HN :10922_000230808

Name : นายสุรสิทธิ์ ไสเนต

Age : 01-01-1972 (53 ปี)

Operation Date : 01-02-2568 13:31:58

Treatment Coverage :

AN :

Gender: Male

Location :

Equipment : medica

หน่วยส่องกล้องทางเดินอาหาร

(Digestive Endoscopy Department)

Digestive Endoscopy Report (Colonoscopy)

ENDOSCOPIST

นพ.รณรณก ลำเภากเงิน

ASSISTANTS

N/A

ATTENDENT

PATIENT IN: 13:32:00

OPERATION TIME : 13:31:58 - 13:56:10 (24 Minutes)

WITHDRAWAL TIME : 13:40:41 - 13:56:10 (15 Minutes)

INSERTION TIME : 13:31:58 - 13:40:41 (8 Minutes)

PLACE :

ENDOSCOPE USED : medica SN 00000 [medica]

BRIEF HISTORY : FIT test +

INDICATION : Fit Positive

ANESTHESIA : TIVA

MEDICATION : N/A

PRE-DIAGNOSTIC : None

BOWEL PREPARATION : Good

TECHNIQUE : None

FINDINGS:

Anal canal:

Normal

Rectum:

Normal

Sigmoid Colon:

Colonic polyp size around 5 mm at 30 cm from AV

Descending Colon:

Normal

Splenic flexure:

Normal

Transverse Colon:

Normal

Hepatic flexure:

Normal

Ascending Colon:

Normal

Appendiceal Orifice:

Normal

Cecum:

Normal

Terminal ileum:

Normal

POST-DIAGNOSTIC

K635 Colonic polyp

PROCEDURE

4523 Colonoscopy

4542 Polypectomy

Hemoclip 1 pcs.

COMPLICATION : No Immediate Complication

ESTIMATED BLOOD LOSS : N/A

BLOOD TRANSFUSION : N/A

PLAN : N/A



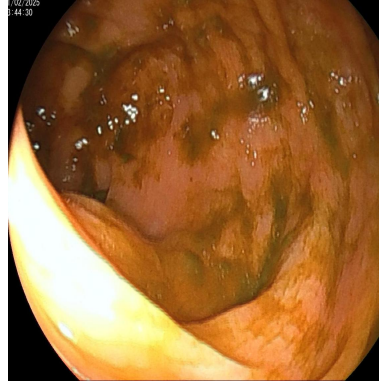

[1]Cecum



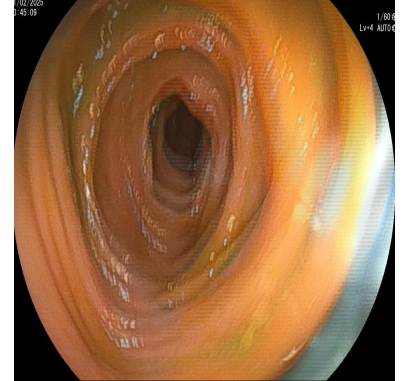

[2]Ascending Colon



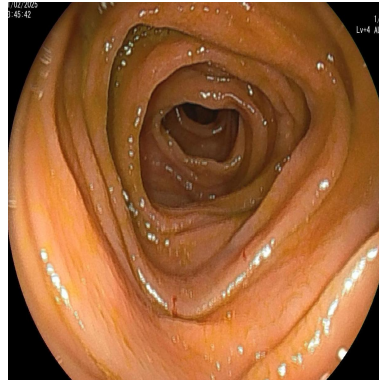

[3]Transverse Colon



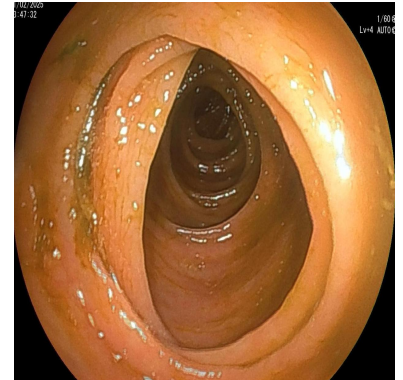

[4]Transverse Colon



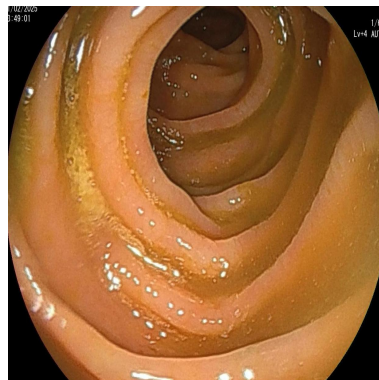

[5]Descending Colon



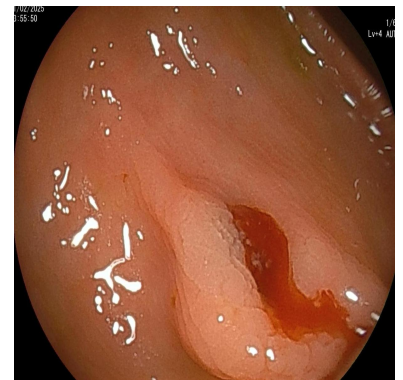

[6]Sigmoid Colon
S/P polypectomy



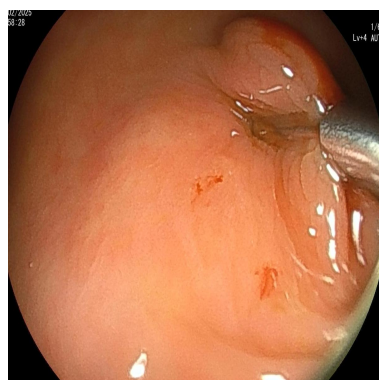

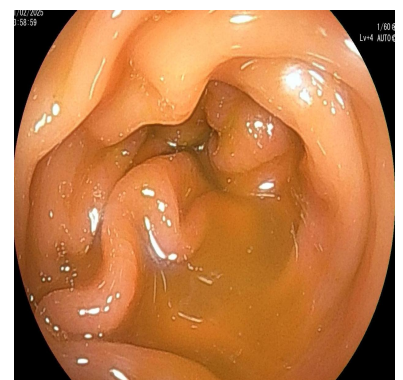

Signature

นพ.รณรณก ลำเภากเงิน

Sigmoid Colon
Reported by EndoINDEX



โรงพยาบาลศิริราช

42 ตำบล ระแงง อำเภอ ศีขรภูมิ สุรินทร์
32110 044 561 341

HN :10922_000230808

Name : นายสุรัส ไสเรตร

Age : 01-01-1972 (53 ปี)

Operation Date : 01-02-2568 13:31:58

Treatment Coverage :

AN :

Gender: Male

Location :

Equipment : medica

หน่วยส่องกล้องทางเดินอาหาร

(Digestive Endoscopy Department)

Digestive Endoscopy Report (Colonoscopy)



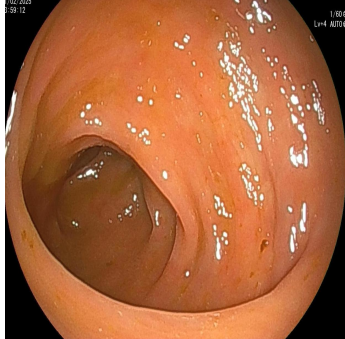

[9] Rectum



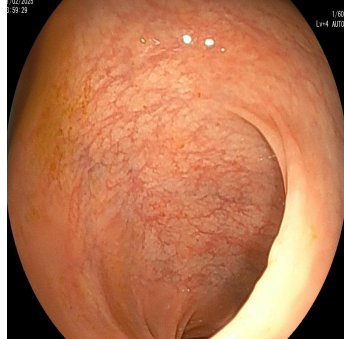

[10] Rectum

Signature

นพ.สมรณก ลำภาเงิน

Reported by EndoINDEX