



โรงพยาบาลศิริราช

42 ตำบล ระแงง อำเภอ ศีขรภูมิ สุรินทร์
32110 044 561 341

HN :10922_000260637

Name : น.ส.สุกีน สามิต
Age : 01-01-1965 (60 ปี)

Operation Date : 01-02-2568 13:46:17
Treatment Coverage :

AN :

Gender: Female

Location :

Equipment : medica

หน่วยส่องกล้องทางเดินอาหาร

(Digestive Endoscopy Department)

Digestive Endoscopy Report (Colonoscopy)

ENDOSCOPIST

นพ.ปิยะนัฐ ศุภลักษณ์

ASSISTANTS

N/A

ATTENDENT

PATIENT IN: 13:44:08

OPERATION TIME : 13:46:17 - 14:02:30 (16 Minutes)

WITHDRAWAL TIME : 13:57:59 - 14:02:30 (4 Minutes)

INSERTION TIME : 13:46:17 - 13:57:59 (11 Minutes)

PLACE :

ENDOSCOPE USED : medica SN 00000 [medica]

BRIEF HISTORY : fit test +

INDICATION : CRC screening

ANESTHESIA : TIVA

MEDICATION : N/A

PRE-DIAGNOSTIC :

BOWEL PREPARATION : Fair

TECHNIQUE : None

FINDINGS:

Anal canal:	internal hemorrhoid
Rectum:	Normal
Sigmoid Colon:	Normal
Descending Colon:	Normal
Splenic flexure:	Normal
Transverse Colon:	Normal
Hepatic flexure:	Normal
Ascending Colon:	Normal
Appendiceal Orifice:	Normal
Cecum:	Normal
Terminal ileum:	Normal

POST-DIAGNOSTIC

I842 Internal hemorrhoids without complication

PROCEDURE

4523 Colonoscopy

COMPLICATION : None Complication

ESTIMATED BLOOD LOSS : N/A

BLOOD TRANSFUSION : N/A

PLAN : N/A



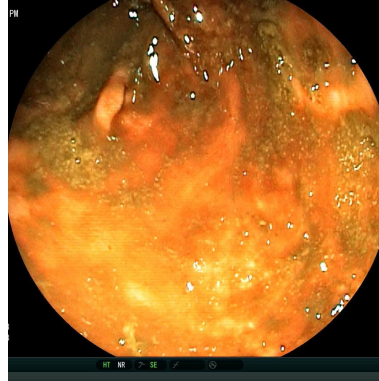

[1]Cecum



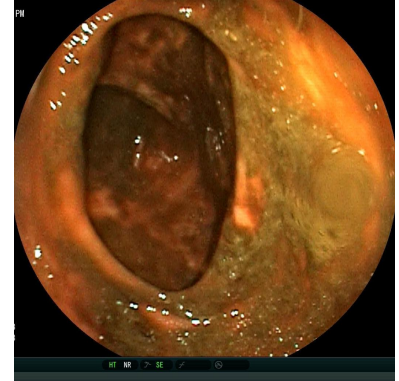

[2]Ascending Colon



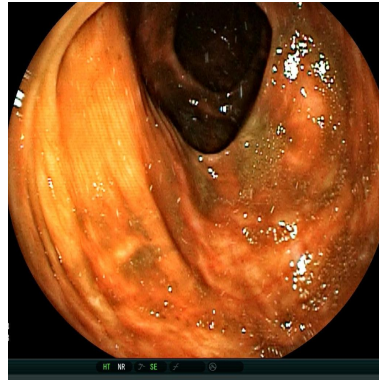

[3]Ascending Colon



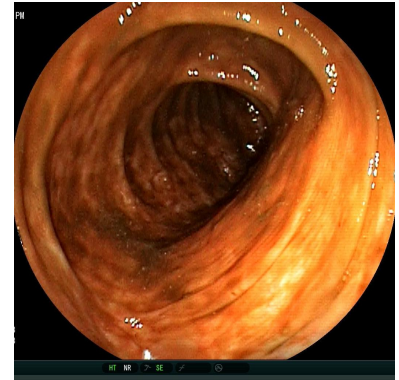

[4]Hepatic flexure



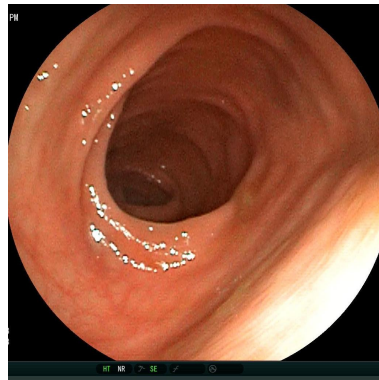

[5]Transverse Colon



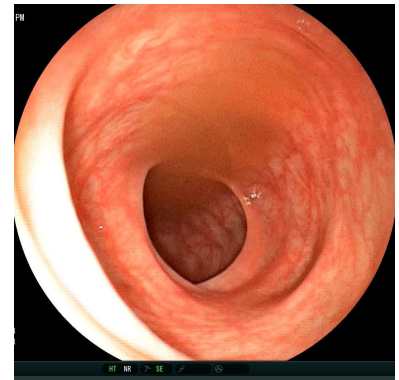

[6]



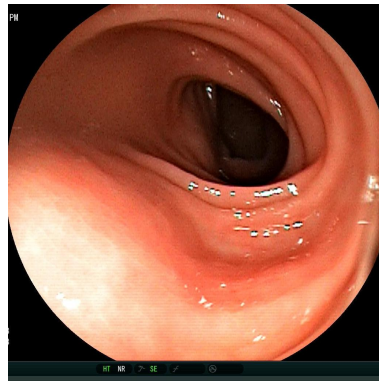

[7]Transverse Colon



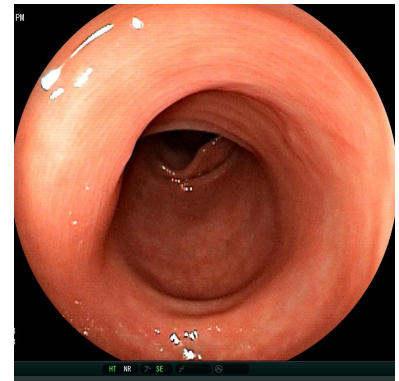

[8]Descending Colon

Signature

นพ.ปิยะนัฐ ศุภลักษณ์

Reported by EndoINDEX



โรงพยาบาลศิริราช

42 ตำบล ระแงง อำเภอ ศีขรภูมิ สุรินทร์
32110 044 561 341

HN :10922_000260637

Name : น.ส.สุกีน สามิต
Age : 01-01-1965 (60 ปี)

Operation Date : 01-02-2568 13:46:17
Treatment Coverage :

AN :

Gender: Female

Location :

Equipment : medica

หน่วยส่องกล้องทางเดินอาหาร

(Digestive Endoscopy Department)

Digestive Endoscopy Report (Colonoscopy)



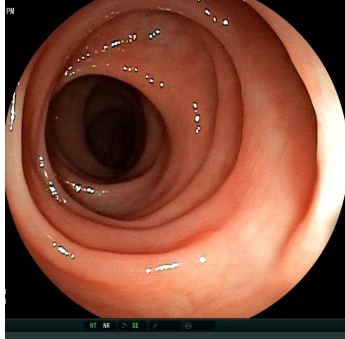

[9] Sigmoid Colon



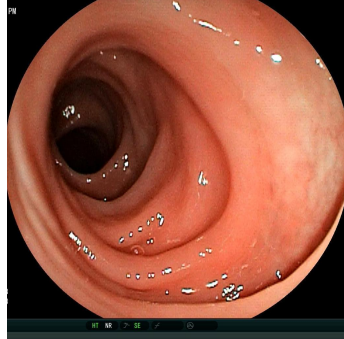

[10] Rectum



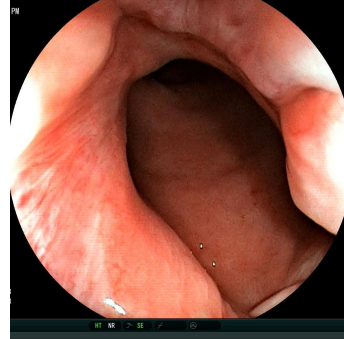

[11] Anal canal

Signature

นพ.ปิยะนัฐ สุทะลักษณ์

Reported by EndoINDEX