



โรงพยาบาลศิริราช

42 ตำบล ระแงง อำเภอ ศีขรภูมิ สุรินทร์  
32110 044 561 341

HN :10922\_000286081

Name : นางลิ่ง วียาสิงห์  
Age : 01-01-1971 ( 54 ปี )

Operation Date : 01-02-2568 09:28:14  
Treatment Coverage :

AN :

Gender: Female

Location :

Equipment : medica

หน่วยส่องกล้องทางเดินอาหาร

(Digestive Endoscopy Department)

Digestive Endoscopy Report (Colonoscopy)

ENDOSCOPIST

พญ.ปิยะธิดา วงศ์นรา

ASSISTANTS

N/A

ATTENDENT

PATIENT IN: 09:28:02

OPERATION TIME : 09:28:14 - 09:36:59 ( 8 Minutes )

WITHDRAWAL TIME : - 09:36:59 (576 Minutes)

INSERTION TIME : 09:28:14 - 00000000 ( 568 Minutes )

PLACE :

ENDOSCOPE USED : medica SN 00000 [medica]

BRIEF HISTORY : FIT Test +

INDICATION : Fit Positive

ANESTHESIA : TIVA

MEDICATION : N/A

PRE-DIAGNOSTIC : FIT Test +

BOWEL PREPARATION : Fair

TECHNIQUE : None

FINDINGS:

|                      |                          |
|----------------------|--------------------------|
| Anal canal:          | Internal hemorrhoid gr.1 |
| Rectum:              | Normal                   |
| Sigmoid Colon:       | Normal                   |
| Descending Colon:    | Normal                   |
| Splenic flexure:     | Normal                   |
| Transverse Colon:    | Normal                   |
| Hepatic flexure:     | Normal                   |
| Ascending Colon:     | Normal                   |
| Appendiceal Orifice: | Normal                   |
| Cecum:               | Normal                   |
| Terminal ileum:      | Normal                   |

POST-DIAGNOSTIC

I842 Internal hemorrhoids without complication

PROCEDURE

COMPLICATION : None Complication

ESTIMATED BLOOD LOSS : N/A

BLOOD TRANSFUSION : N/A

PLAN : N/A



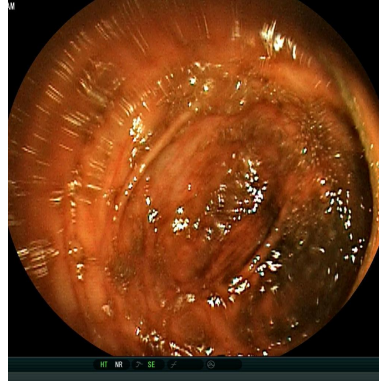

[1]



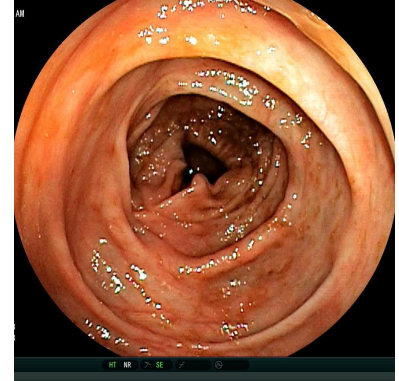

[2]



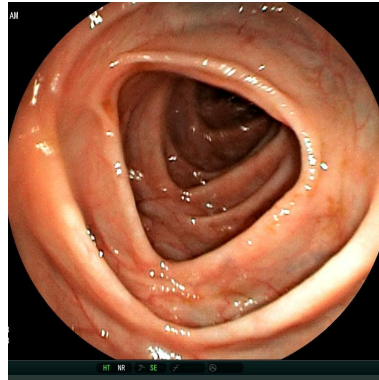

[3]



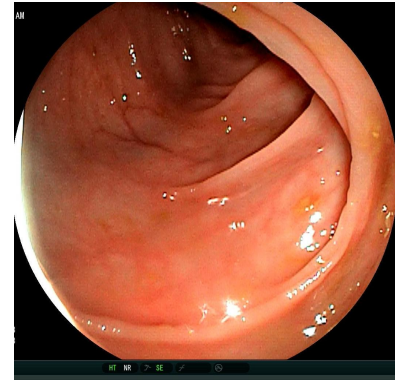

[4]



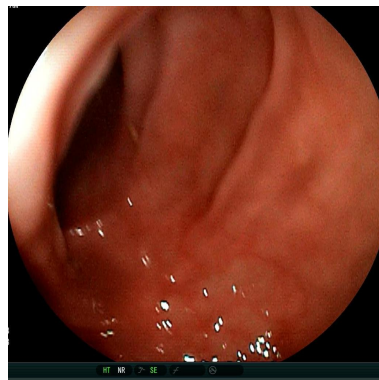

[5]



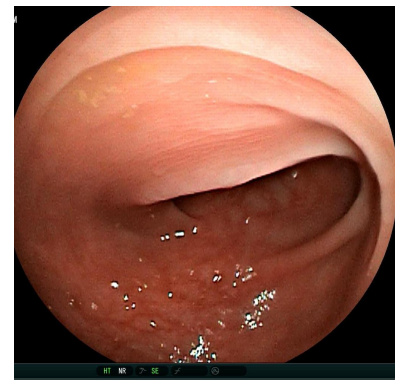

[6]



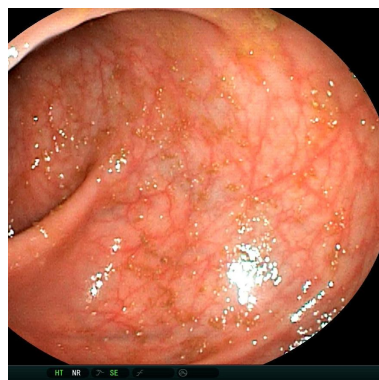

[7]



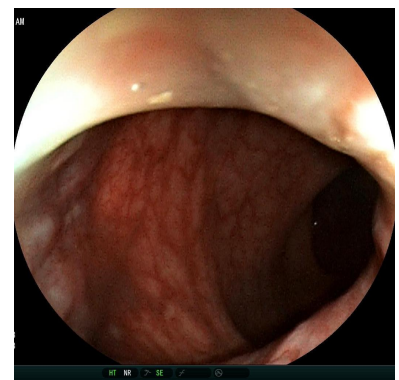

[8]

Signature \_\_\_\_\_ พญ.ปิยะธิดา วงศ์นรา

Reported by EndoINDEX