



โรงพยาบาลศิริราช

42 ตำบล ระแงง อำเภอ ศีขรภูมิ สุรินทร์
32110 044 561 341

HN :10922_142487

Name : นางสุวรรณ์ เสายงค์

Age : 01-01-1964 (61 ปี)

Operation Date : 01-02-2568 09:00:30

Treatment Coverage :

AN :

Gender: Male

Location :

Equipment : medica

หน่วยส่องกล้องทางเดินอาหาร

(Digestive Endoscopy Department)

Digestive Endoscopy Report (Colonoscopy)

ENDOSCOPIST

นพ.ปิยะนัฐ ศุภลักษณ์

ASSISTANTS

N/A

ATTENDENT

PATIENT IN: 08:57:57

OPERATION TIME : 09:00:30 - 09:22:01 (21 Minutes)

WITHDRAWAL TIME : 09:16:02 - 09:22:01 (5 Minutes)

INSERTION TIME : 09:00:30 - 09:16:02 (15 Minutes)

PLACE : Station02

ENDOSCOPE USED : medica SN 00000 [medica]

BRIEF HISTORY : fit test

INDICATION : CRC screening

ANESTHESIA : TIVA

MEDICATION : N/A

PRE-DIAGNOSTIC : CRC screening

BOWEL PREPARATION : Good

TECHNIQUE : None

FINDINGS:

Anal canal: normal
Rectum: Normal
Sigmoid Colon: small sessile polyp size 0.3 cm at 35 cm from AV JNET1
Descending Colon: Normal
Splenic flexure: Normal
Transverse Colon: Normal
Hepatic flexure: Normal
Ascending Colon: Normal
Appendiceal Orifice: Normal
Cecum: Normal
Terminal ileum: Normal

POST-DIAGNOSTIC

K635 Colonic polyp

PROCEDURE

4523 Colonoscopy

4542 Polypectomy

SPECIMEN : polyp 1 Bottle

COMPLICATION : None Complication

ESTIMATED BLOOD LOSS : N/A

BLOOD TRANSFUSION : N/A

PLAN : N/A



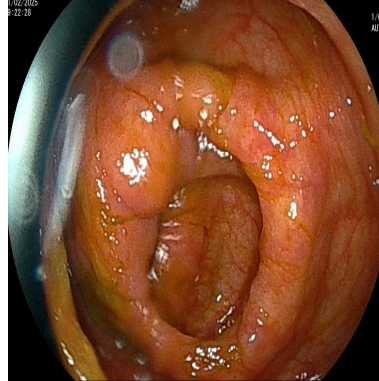

[1]



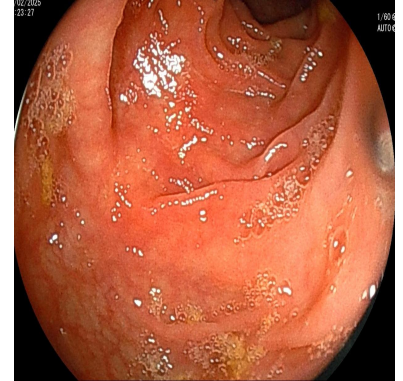

[2]



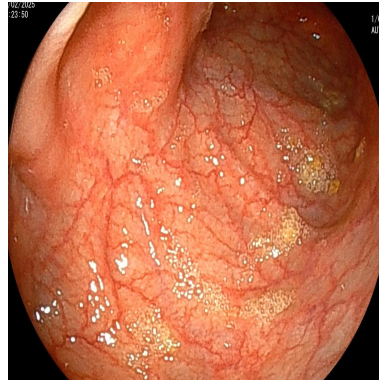

[3]



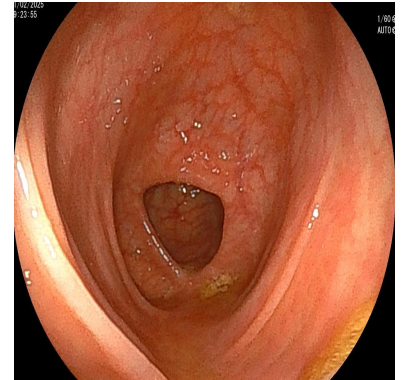

[4]



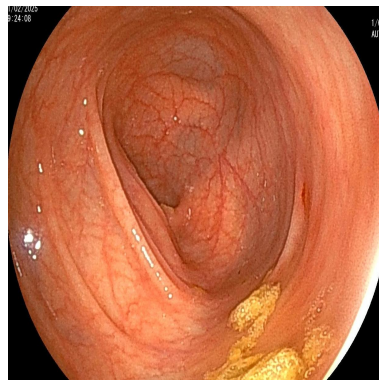

[5]



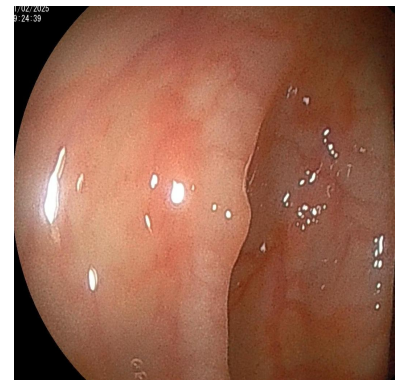

[6]



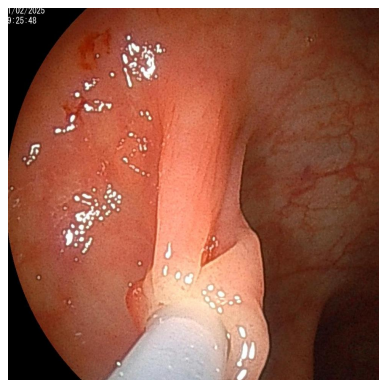

[7]



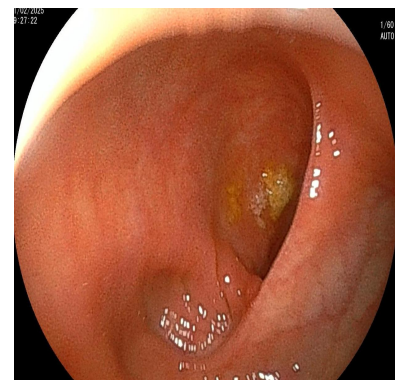

[8]

Signature

นพ.ปิยะนัฐ ศุภลักษณ์

Reported by EndoINDEX



โรงพยาบาลศิริภูมิ

42 ตำบล ระแงง อำเภอ ศิขรภูมิ สุรินทร์
32110 044 561 341

หน่วยส่องกล้องทางเดินอาหาร
(Digestive Endoscopy Department)

Digestive Endoscopy Report (Colonoscopy)

HN :10922_142487

Name : นางสุพรรณ เสาียงค์

Age : 01-01-1964 (61 ปี)

Operation Date : 01-02-2568 09:00:30

Treatment Coverage :

AN :

Gender: Male

Location :

Equipment : medica



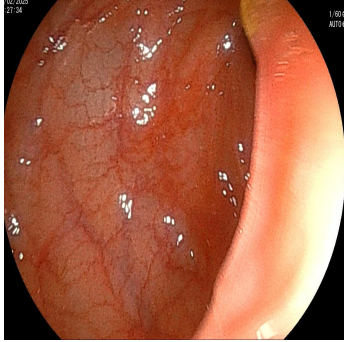

[9]



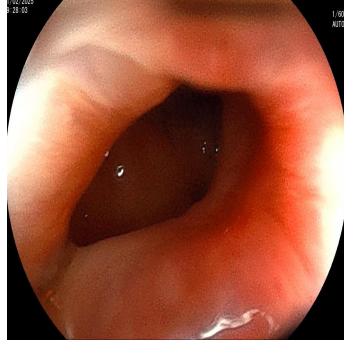

[10]

Signature

พ.บิษะณัฐ สุภลักขณ

Reported by EndoINDEX