



โรงพยาบาลสังขะ

700 ถนนสารคาม ตำบลสังขะ อำเภอสังขะ จังหวัดสุรินทร์ 32150

HN : 000007001

Name : นางล้น กล้วยทอง

Gender : หญิง

Age : 55 ปี

Operation Date : 19-04-2568 (12:23:33)

โครงการคัดกรองมะเร็งลำไส้ (Colonoscopy Screening)
Screening Report (Colonoscopy)

ENDOSCOPIST

พญ.ภูมิรัตน์ คำวิจิตร

ASSISTANTS

N/A

ATTENDENT

PATIENT IN: 12:22:17

OPERATION TIME : 12:23:33 - 12:38:37 (15 Minutes)

WITHDRAWAL TIME : 12:38:25 - 12:38:37 (0 Minutes)

INSERTION TIME : 12:23:33 - 12:38:25 (14 Minutes)

PLACE :

ENDOSCOPE USED : medica SN 00000 [medica]

BRIEF HISTORY :

INDICATION : CRC screening

ANESTHESIA : N/A

MEDICATION : N/A

BOWEL PREPARATION : Fair

TECHNIQUE : None

FINDINGS:

Anal canal:	Normal
Rectum:	Normal
Sigmoid Colon:	Normal
Descending Colon:	Normal
Splenic flexure:	Normal
Transverse Colon:	Normal
Hepatic flexure:	Normal
Ascending Colon:	Normal
Appendiceal Orifice:	Normal
Cecum:	Normal
Terminal ileum:	Normal

POST-DIAGNOSTIC
PROCEDURE

4523 Colonoscopy

COMPLICATION : None Complication

ESTIMATED BLOOD LOSS : N/A

BLOOD TRANSFUSION : N/A

PLAN : N/A



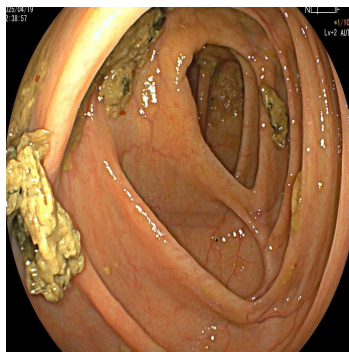

[1]Cecum



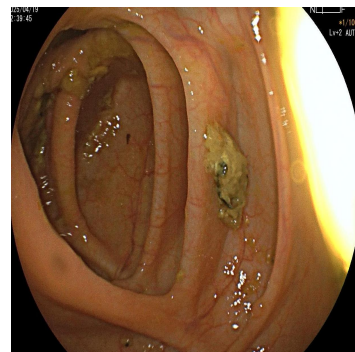

[2]Ascending Colon



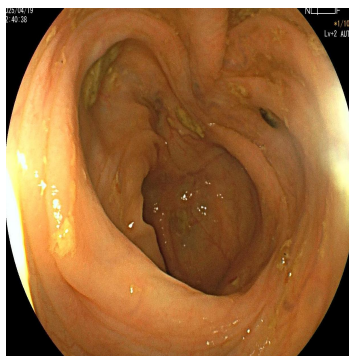

[3]Transverse Colon



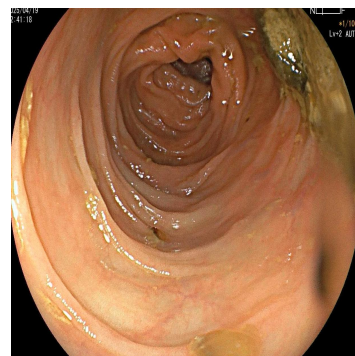

[4]Descending Colon



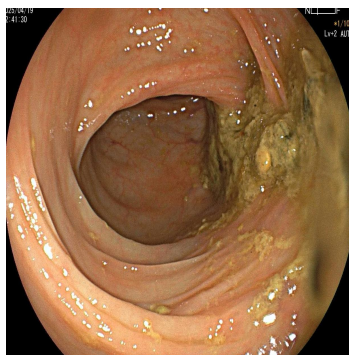

[5]Sigmoid Colon



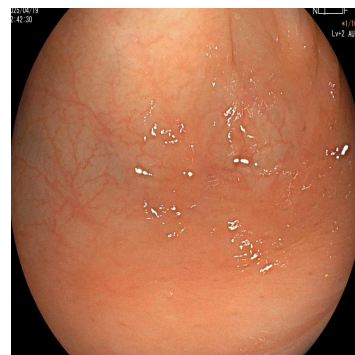

[6]Rectum



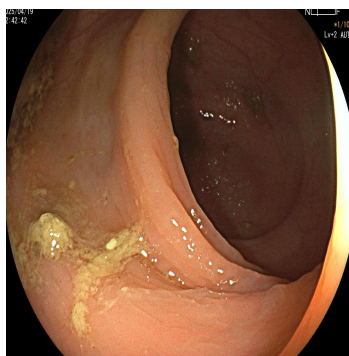

[7]Rectum

Signature

พญ.ภูมิรัตน์ คำวิจิตร

Reported by EndoCAPTURE