



โรงพยาบาลสังขะ

700 ถนนสารคาม ตำบลสังขะ อำเภอสังขะ จังหวัดสุรินทร์ 32150

HN : 000009295

Name : นางสาว เพชรมาศ

Gender : หญิง

Age : 66 ปี

Operation Date : 19-04-2568 (11:59:00)

โครงการคัดกรองมะเร็งลำไส้ (Colonoscopy Screening)
Screening Report (Colonoscopy)

ENDOSCOPIST

นพ.สิขานนท์ ยืนยาว

ASSISTANTS

N/A

ATTENDENT

PATIENT IN: 11:58:27

OPERATION TIME : 11:59:00 - 12:38:22 (39 Minutes)

WITHDRAWAL TIME : 12:36:54 - 12:38:22 (1 Minutes)

INSERTION TIME : 11:59:00 - 12:36:54 (37 Minutes)

PLACE :

ENDOSCOPE USED : medica SN 00000 [medica]

BRIEF HISTORY : FIT +ve

INDICATION : Fit Positive

ANESTHESIA : N/A

MEDICATION : N/A

PRE-DIAGNOSTIC :

BOWEL PREPARATION : Good PEG

TECHNIQUE : None

FINDINGS:

Anal canal:

Normal

Rectum:

Pedunculated polyp at 10 cm from AV

Sigmoid Colon:

Normal

Descending Colon:

Normal

Splenic flexure:

Normal

Transverse Colon:

Normal

Hepatic flexure:

Normal

Ascending Colon:

Normal

Appendiceal Orifice:

Normal

Cecum:

Normal

Terminal ileum:

Normal

POST-DIAGNOSTIC

K635 Colonic polyp

PROCEDURE

4542 Polypectomy

4523 Colonoscopy

SPECIMEN : polyp at 10 cm 1 Bottle

COMPLICATION : No Immediate Complication

ESTIMATED BLOOD LOSS : N/A

BLOOD TRANSFUSION : N/A

PLAN : N/A



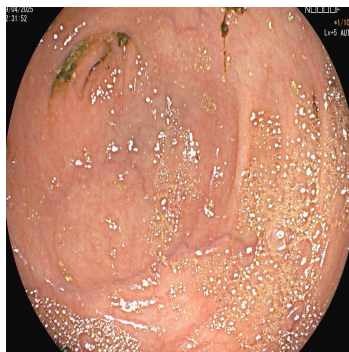

[1]Cecum



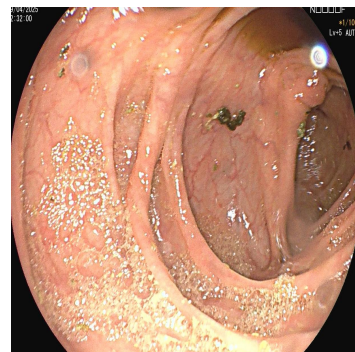

[2]Ascending Colon



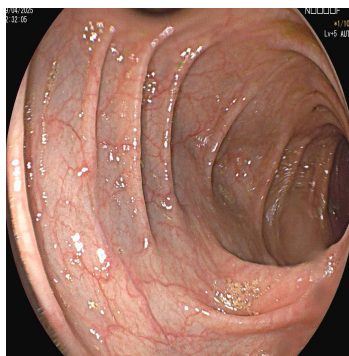

[3]Hepatic flexure



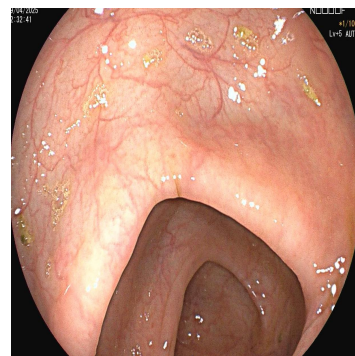

[4]Transverse Colon



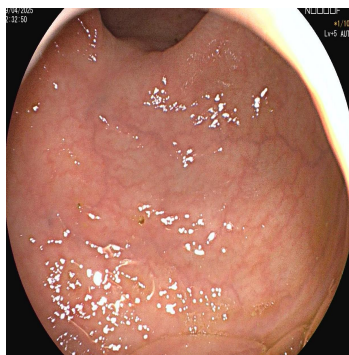

[5]Splenic flexure



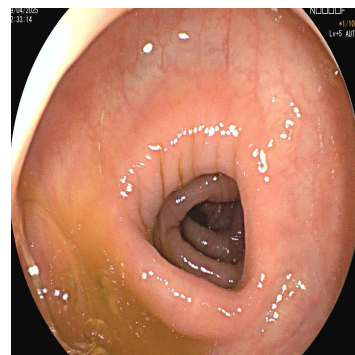

[6]Descending Colon



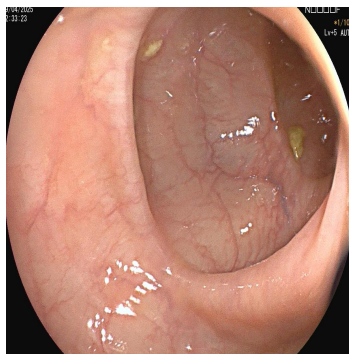

[7]Sigmoid Colon



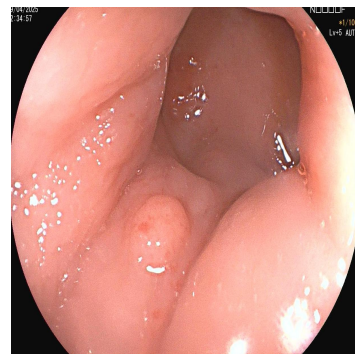

[8]Rectum

Signature

นพ.สิขานนท์ ยืนยาว

Reported by EndoCAPTURE