



โรงพยาบาลสังขะ

700 ถนนสารคาม ตำบลสังขะ อำเภอสังขะ จังหวัดสุรินทร์ 32150

HN : 000010486

Name : นางทิ ทองคำ

Gender : หญิง

Age : 60 ปี

Operation Date : 20-04-2568 (14:14:16)

โครงการคัดกรองมะเร็งลำไส้ (Colonoscopy Screening)

Screening Report (Colonoscopy)

ENDOSCOPIST

พญ.พัชรียา ปุญฺณสินการ

ASSISTANTS

N/A

ATTENDENT

PATIENT IN: 14:14:16

OPERATION TIME : 14:14:16 - 14:23:40 (9 Minutes)

WITHDRAWAL TIME :

INSERTION TIME :

PLACE : Station02

ENDOSCOPE USED : medica SN 00000 [medica]

BRIEF HISTORY :

INDICATION : CRC screening

ANESTHESIA : IV sedation

MEDICATION : N/A

BOWEL PREPARATION : Good PEG

TECHNIQUE : None

FINDINGS:

Anal canal:

Normal

Rectum:

Normal

Sigmoid Colon:

Normal

Descending Colon:

Normal

Splenic flexure:

Normal

Transverse Colon:

Normal

Hepatic flexure:

pedunculated polyp at 70 cm from AV

Ascending Colon:

Normal

Appendiceal Orifice:

Normal

Cecum:

Normal

Terminal ileum:

Normal

POST-DIAGNOSTIC

K635 Colonic polyp

PROCEDURE

4542 Polypectomy

COMPLICATION : No Immediate Complication

ESTIMATED BLOOD LOSS : N/A

BLOOD TRANSFUSION : N/A

PLAN : N/A



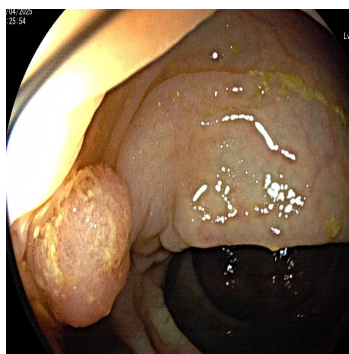

[1]



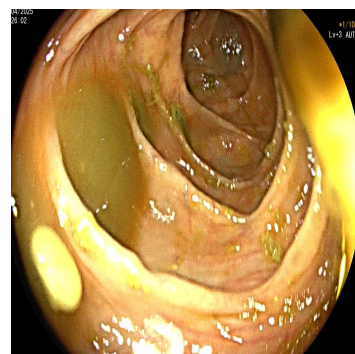

[2]Hepatic flexure



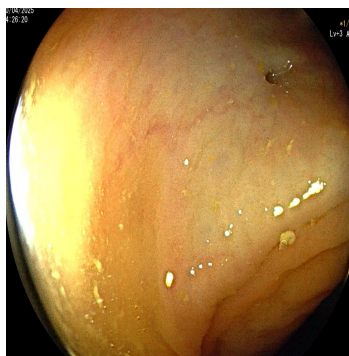

[3]



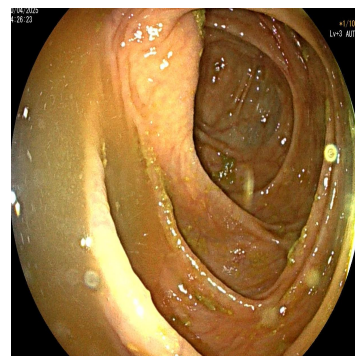

[4]



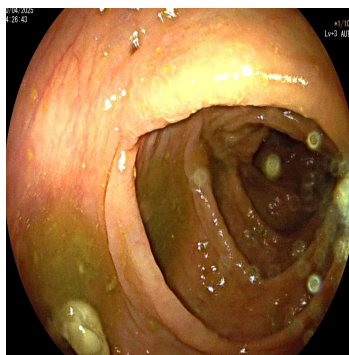

[5]



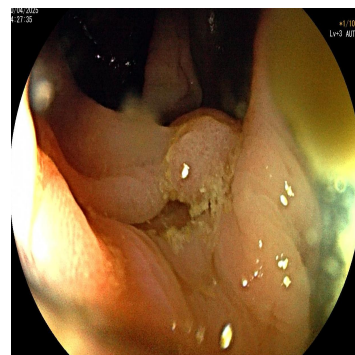

[6]



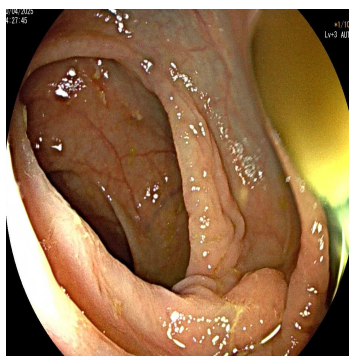

[7]



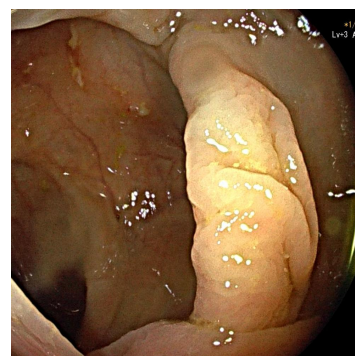

[8]

Signature

WTT

พญ.พัชรียา ปุญฺณสินการ

Reported by EndoCAPTURE



โรงพยาบาลสังขะ

700 ถนนสารณ ตำบลสังขะ อำเภอสังขะ จังหวัดสุรินทร์ 32150

HN : 000010486

Name : นางที ทองคำ

Gender : หญิง

Age : 60 ปี

Operation Date : 20-04-2568 (14:14:16)

โครงการคัดกรองมะเร็งลำไส้ (Colonoscopy Screening)
Screening Report (Colonoscopy)



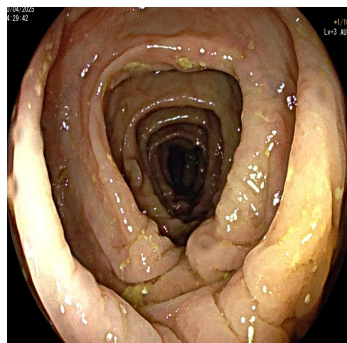

[9]



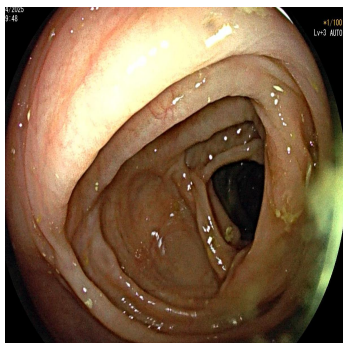

[10]



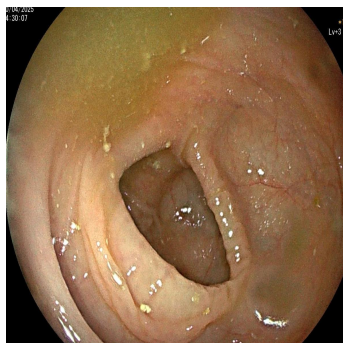

[11]



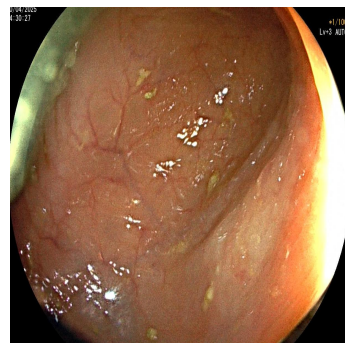

[12]



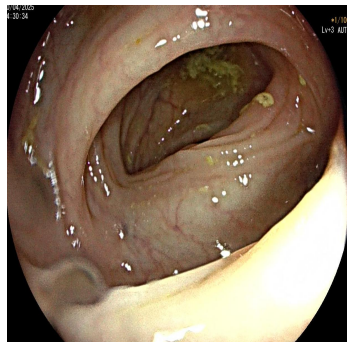

[13]



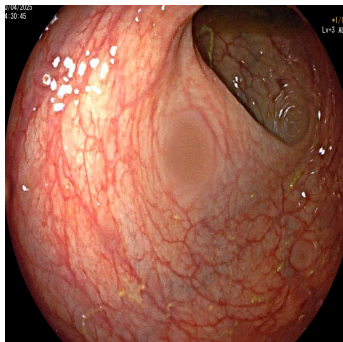

[14]

Signature

WWT

พญ.พัชรียา ปุญสินการ

Reported by EndoCAPTURE